

Pancreatic insulinoma co-existing with gastric GIST in the absence of neurofibromatosis-1

Alabraba, Edward; Bramhall, Simon; O'Sullivan, Brendan; Mahon, B; Taniere, Philippe

DOI:

[10.1186/1477-7819-7-18](https://doi.org/10.1186/1477-7819-7-18)

License:

Creative Commons: Attribution (CC BY)

Document Version

Publisher's PDF, also known as Version of record

Citation for published version (Harvard):

Alabraba, E, Bramhall, S, O'Sullivan, B, Mahon, B & Taniere, P 2009, 'Pancreatic insulinoma co-existing with gastric GIST in the absence of neurofibromatosis-1', *World Journal of Surgical Oncology*, vol. 7, 18.
<https://doi.org/10.1186/1477-7819-7-18>

[Link to publication on Research at Birmingham portal](#)

Publisher Rights Statement:

Eligibility for repository : checked 18/07/2014

General rights

Unless a licence is specified above, all rights (including copyright and moral rights) in this document are retained by the authors and/or the copyright holders. The express permission of the copyright holder must be obtained for any use of this material other than for purposes permitted by law.

- Users may freely distribute the URL that is used to identify this publication.
- Users may download and/or print one copy of the publication from the University of Birmingham research portal for the purpose of private study or non-commercial research.
- User may use extracts from the document in line with the concept of 'fair dealing' under the Copyright, Designs and Patents Act 1988 (?)
- Users may not further distribute the material nor use it for the purposes of commercial gain.

Where a licence is displayed above, please note the terms and conditions of the licence govern your use of this document.

When citing, please reference the published version.

Take down policy

While the University of Birmingham exercises care and attention in making items available there are rare occasions when an item has been uploaded in error or has been deemed to be commercially or otherwise sensitive.

If you believe that this is the case for this document, please contact UBIRA@lists.bham.ac.uk providing details and we will remove access to the work immediately and investigate.

Case report

Open Access

Pancreatic insulinoma co-existing with gastric GIST in the absence of neurofibromatosis-I

Edward Alabraba¹, Simon Bramhall¹, Brendan O'Sullivan¹, Brinder Mahon² and Philippe Tanriere*¹

Address: ¹University of Birmingham and UHB Foundation NHS Trust, Birmingham, UK and ²UHB Foundation NHS Trust, Birmingham, UK

Email: Edward Alabraba - e.b.alabraba@bham.ac.uk; Simon Bramhall - Simon.Bramhall@uhb.nhs.uk;

Brendan O'Sullivan - brendan_o@hotmail.com; Brinder Mahon - Brinder.Mahon@uhb.nhs.uk; Philippe Tanriere* - tanierpp@adf.bham.ac.uk

* Corresponding author

Published: 13 February 2009

Received: 4 November 2008

World Journal of Surgical Oncology 2009, 7:18 doi:10.1186/1477-7819-7-18

Accepted: 13 February 2009

This article is available from: <http://www.wjso.com/content/7/1/18>

© 2009 Alabraba et al; licensee BioMed Central Ltd.

This is an Open Access article distributed under the terms of the Creative Commons Attribution License (<http://creativecommons.org/licenses/by/2.0>), which permits unrestricted use, distribution, and reproduction in any medium, provided the original work is properly cited.

Abstract

Background: Gastrointestinal stromal tumours (GIST) frequently occur in patients with neurofibromatosis type I (NF-I). It has been reported that GIST may co-exist with pancreatic endocrine tumors but this has only been in association with NF-I.

Case presentation: A 76 year old woman presented with a 12 month history of hypoglycaemia symptoms. Abdominal CT scan demonstrated a 13 mm insulinoma localized in the tail of her pancreas. She was commenced on diazoxide and later underwent surgery for enucleation of insulinoma when a small (< 1 cm) incidental tumour was discovered on her stomach wall which was identified as GIST.

Conclusion: This is the first case report of a pancreatic insulinoma co-existing with a GIST in a patient without NF-I. In addition, we make the first report of rapidly growing cystic GIST recurrence following resection of a primary GIST tumour.

Background

Gastro-entero-pancreatic (GEP NE) tumours have an incidence of around 30/million/population/year [1]. Pancreatic islet cell tumours including insulinomas represent the 2nd most common type of GEP NE tumour after carcinoid tumour [2].

GIST most commonly occur sporadically, but show increased tendency in patients with NF1 [3,4]. A small number of pancreatic neuroendocrine tumors have been described in NF-1 patients [5,6]. There have been only nine reports of GIST associated with GEP NE tumours but these have all been diagnosed in patients with NF-1 [7-14] (Table 1).

Here we report the first case of insulinoma associated with a GIST in a patient not diagnosed with NF-1 as confirmed by the pre-operative endocrine assessment.

Case presentation

A 76 year old woman presented with a 12 month history of hypoglycaemia symptoms. The patient underwent a series of tests including measurement of overnight fasting plasma glucose, measurement of plasma levels of glucose; insulin; and c-peptide during a hypoglycaemic episode, measurement of urinary sulphonylurea, and radiological imaging with a CT scan. Abdominal CT scan demonstrated a 13 mm insulinoma localized in the tail of her pancreas. She was commenced on diazoxide and later

Table 1: Co-existent GIST and NET in patients with NF-1

GIST	Neuroendocrine tumor	Reference
Small bowel	Papilla of Vater	[10]
Small bowel	Pheochromocytoma	[9]
Small bowel	Papilla of Vater; domatostatinoma	[12]
Small bowel	Pancreatic head gastrinoma	[14]
Small bowel	Duodenum neuroendocrine carcinoma	[7]
Small bowel	Pheochromocytoma	[11]
Small bowel	Pheochromocytoma	[8]
Small bowel	Pheochromocytoma	[10]
Large bowel	Pheochromocytoma	[10]

underwent surgery for enucleation of insulinoma when a small (< 1 cm) incidental tumour was discovered on her stomach wall. The small incidental tumour was an exophytic gastric wall lesion that had not been detected pre-operatively and revealed no suspicious features suggestive of invasion or spread on intra-operative inspection. For this reason the lesion was excised with diathermy off the surface of the gastric wall, the defect being closed with Polydioxanone suture, and no frozen sections were taken to assess invasion/spread. Macroscopically the lesion was completely excised. The nature of the lesion was unknown at this time. Recovery was uncomplicated and she was discharged home a week later.

The pancreatic lesion (figure 1) was composed of homogeneous soft tissue that had the typical red brown colour of such lesions although paler than usually seen, measured 13 mm in diameter, and its histology showed a well differentiated neuroendocrine tumour with nesting and trabecular pattern. The tumour cells were regular, their nuclei were round with vesicular chromatin and no mitosis was identified. Numerous psammoma bodies were seen in tumour nests and there was abundant hyalinised stromal reaction with no remarkable inflammation or necrosis. Immunohistochemistry showed strong positivity with chromogranin A, synaptophysin, progesterone, oestrogen- β and insulin markers. Very occasional cells were stained by somatostatin antibodies whilst pancreatic polypeptide, gastrin, amyloid and CD117 (C-kit) immunostaining were negative. There was a low proliferation index with less than 1% of tumour cells being stained by Ki67 antibody. Also, no vascular invasion was noted. The tumour was encapsulated and looked completely excised. The insulinoma was classified as T1NxMx.

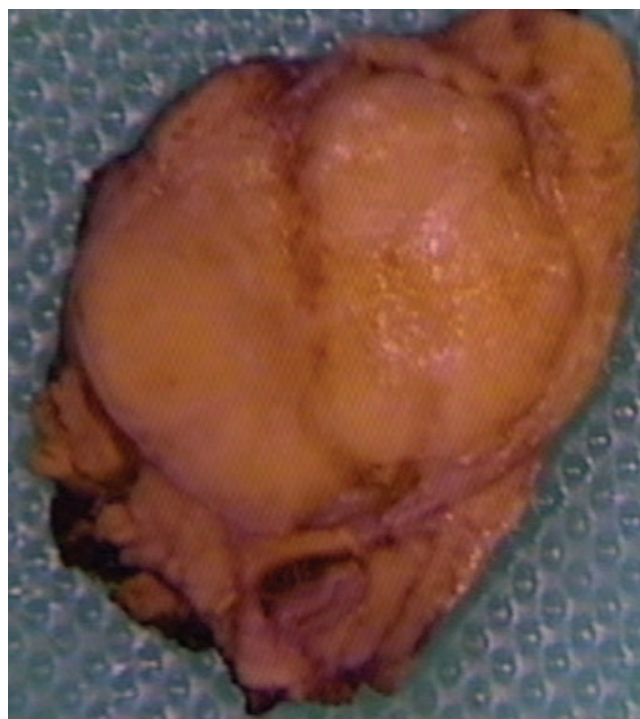

Figure 1
Gross histological appearance of insulinoma showing typical red-brown appearance of tumour.

The gastric lesion was a 6 mm firm whitish nodule in the upper wall of her stomach and its histology revealed an epithelioid cell tumour. Mitotic rate was very low and no necrosis was noted. Immunohistochemistry showed uniform positivity with C-kit (figure 2) and CD34 markers. Desmin, smooth muscle actin, S100, cytokeratin and neuroendocrine markers were all negative. Ki67 immunostaining revealed very low proliferation index. We attempted performing mutation analysis on the GIST tumour but the DNA obtained was not of sufficiently good quality for the assay. We were unable to comment on the nature of the tumour margin because the GIST lesion was excised without any adjacent gastric wall tissue. The overall appearance was that of an epithelioid kit positive incidental GIST tumour and the lesion was incompletely excised.

The patient was re-admitted 6 months later with weight loss, anorexia and vague symptoms. She had a CT scan which showed a 3.9 × 3.9 cm fluid attenuation mass superior to the tail of her pancreas (figure 3) displacing the stomach anteriorly. Endoscopic ultrasound confirmed a solid/cystic irregular mass involving the stomach wall, and in close relation to the pancreatic tail.

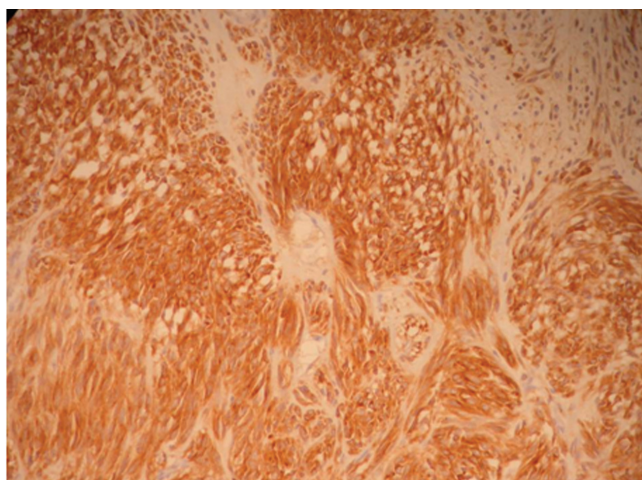

Figure 2
Gastric wall GIST tumour cells were strongly positive for CD117 (c-kit) marker ($\times 100$).

She subsequently underwent oesophagogastrroduodenoscopy-guided endoscopic ultrasound confirming an ill-defined mass extending into the stomach wall. Cytology revealed groups of spindly and epithelioid cells highly suggestive of recurrent/metastatic GIST but not indicative of a neuroendocrine tumour (figure 4). She was managed symptomatically, discharged and had another abdominal

CT scan 7 months later that showed that the lesion had not significantly grown in size, but did appear to have formed 2 well defined cystic components measuring 29×28 mm, and 21×24 mm. Owing to the small size of the primary GIST and the frail state of the patient, she was not treated with Imatinib (Glivec) or offered further surgery but has subsequently been regularly reviewed by CT scan surveillance of the lesion and has fortunately had no evidence of tumour size increase or metastases.

Discussion

The first important message in our case is that a GIST can occur simultaneously with an insulinoma in the absence of NF-1. The GIST tumour was only incidentally discovered by the operating surgeon during enucleation of the insulinoma in our case. The literature contains only 9 published reports of the simultaneous occurrence of GIST and GEP NE tumour in NF-1 patients [7-12] (Table 1). None of the reported cases of co-existent GIST and GEP NE tumours in NF-1 patients has ever involved an insulinoma and in fact the only report of hypoglycaemia associated with GIST was attributed to a rare paraneoplastic syndrome caused by over-expression of insulin-like growth factor II [15] in an advanced gastric GIST. It is debatable whether or not incomplete excision of the gastric GIST could have been avoided but because the gastric GIST was only discovered incidentally, showed no suspicious features on gross inspection, and the opinion of

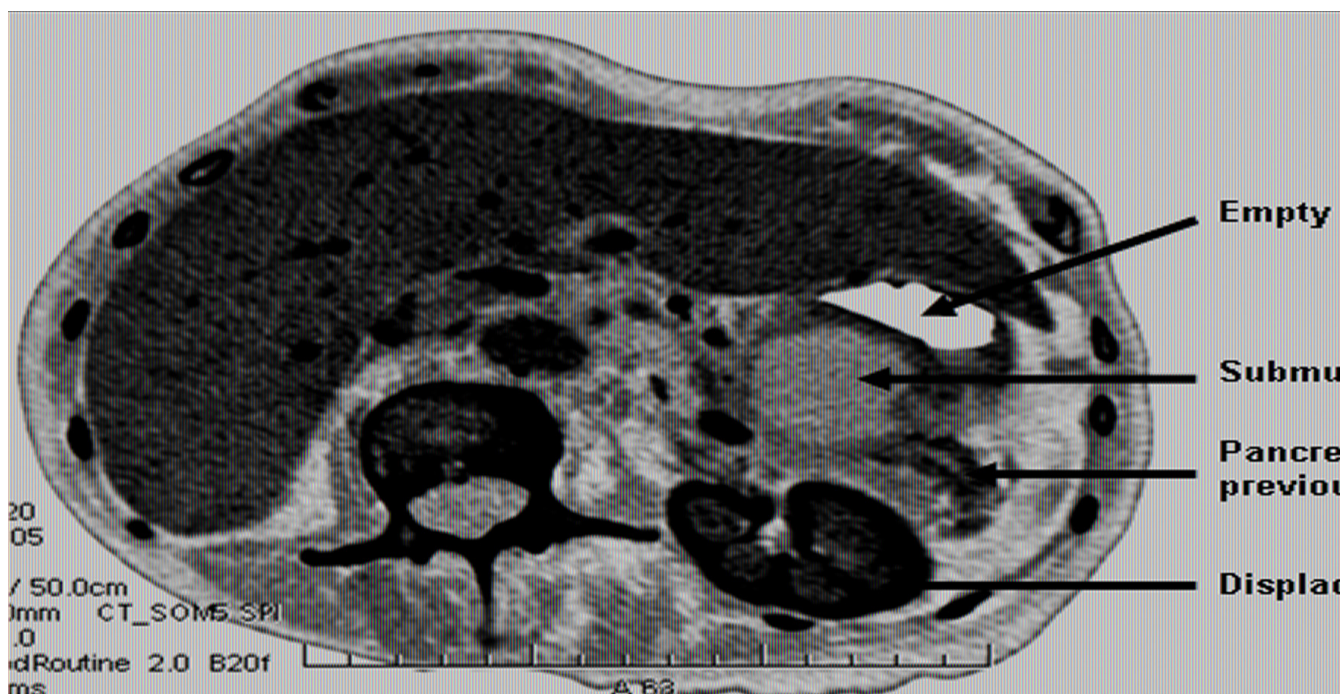

Figure 3
CT abdomen showing cystic recurrent GIST located in the region of the pancreatic tail.

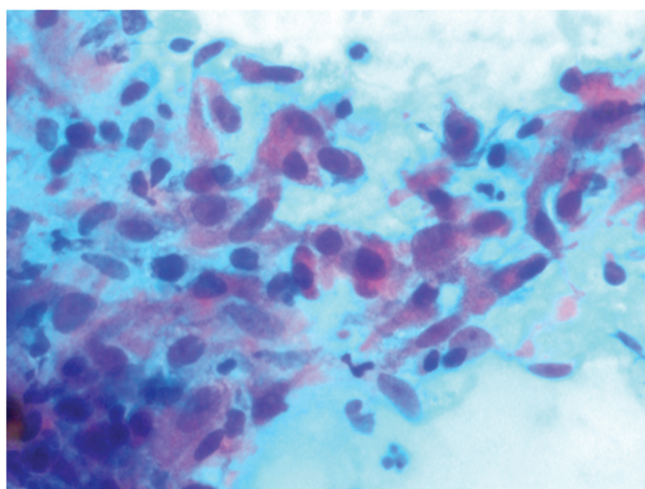

Figure 4
EUS-guided aspiration biopsy cytology of recurrent GIST showing clusters of atypical epithelioid and spindle cells (PAP x400).

another experienced surgeon sought during the surgical procedure was in concordance with that of the operating surgeon, it was decided to proceed with simple excision of the gastric lesion with minimal dissection as was done.

The other unique message in our case is the observed rapid recurrence of the GIST following the resection of the primary gastric wall GIST. Small GISTs, like the initial one in our case, are usually an incidental surgical finding, while large tumours are usually symptomatic. In our case, following resection of the insulinoma and the small incidental gastric GIST, the GIST recurred locally with rapid enlargement. The tumour showed marked cystic transformation probably as result of central necrosis and liquefaction. The reason for the rapid recurrence of the GIST is unclear but evidence from animal studies demonstrates that a primary tumour can inhibit its remote metastases via circulating angiostatin such that after primary tumour removal, the inhibition is removed and metastases become vascularized and grow rapidly [16]. We suspect that in our case, the primary GIST may have had a suppressive effect on satellite micro-lesions which was lost when the GIST was resected leading to aggressive local recurrence. An additional finding is the unique cystic change in the recurrent GIST. Although it has been reported that a rapidly growing primary GIST can form a lobulated cystic mass lesion [17], such rapid cystic mass recurrence has never been reported in the literature following resection of a small incidental tumour. We were surprised by the recurrence of the GIST lesion as the initial GIST of the gastric wall had a low mitotic rate and also a low ki-67 index. We accept that the mechanism of the GIST 'recurrence' may be one of four possibilities: true

recurrence of the primary gastric wall GIST, undetected primary at initial surgery when the stomach wall GIST was removed, residual tumour from initial surgery when the stomach wall GIST was removed, or metastatic disease related to the primary gastric wall GIST.

In summary, this is the first case report of a non-NF-1 patient that had a pancreatic insulinoma co-existent with a GIST, and also, the first case report of a GIST that underwent rapid cystic recurrence following resection of the primary GIST lesion. Unfortunately our unique case report raises more questions than provides answers because there are very few cases of NF-1-related concurrent GEP NE tumours and GISTs and also very little understanding of the prognostic implications of such concurrent tumours. Available evidence suggests that mutations in the NF-1 gene might be involved in the pathogenesis of GIST in NF-1 patients [18]. However it is unknown if the same mutation exists in NF-1 patients with co-existent GISTs and GEP NE tumours, and more importantly, it is unknown if there are such mutations in non-NF-1 patients with co-existent GISTs and GEP NE tumours. Our unit routinely performs gene mutation analysis on GIST tumours but unfortunately there is a 2% failure rate in our mutation analysis and attempts to analyse the primary GIST lesion in this case were unsuccessful. Completing this mutation analysis would have greatly enhanced our understanding of the unusual co-existence of this tumour in the setting of a non-NF-1 patient, and, also shed more light on its unusual pattern of recurrence.

Consent

Written informed consent was obtained from the patient for publication of this case report and any accompanying images. A copy of the written consent is available for review by the Editor-in-Chief of this journal.

Competing interests

The authors declare that they have no competing interests.

Authors' contributions

EA conceived and designed the report, analyzed all the reports and drafted the manuscript. SB performed surgery on the patient and participated in designing the report. BO performed mutation analysis on the GIST tumour and participated in the analysis of histological specimens. BM performed the radiological procedures on the patient and participated in designing the report. PT analyzed and reported on all the histological specimens in the case and participated in designing the report. All authors read and approved the final manuscript.

References

1. Reznick RH: **CT/MRI of neuroendocrine tumours.** *Cancer Imaging* 2006, **6**:S163-S177.

2. Leotlela PD, Jauch A, Holtgreve-Grez H, Thakker RV: **Genetics of neuroendocrine and carcinoid tumours.** *Endocr Relat Cancer* 2003, **10**:437-450.
3. Ghrist TD: **Gastrointestinal involvement in neurofibromatosis.** *Arch Intern Med* 1963, **112**:357-362.
4. Miettinen M, Fetsch JF, Sobin LH, Lasota J: **Gastrointestinal stromal tumors in patients with neurofibromatosis I: a clinicopathologic and molecular genetic study of 45 cases.** *Am J Surg Pathol* 2006, **30**:90-96.
5. Fujisawa T, Osuga T, Maeda M, Sakamoto N, Maeda T, Sakaguchi K, Onishi Y, Toyoda M, Maeda H, Miyamoto K, Kawaraya N, Kusumoto C, Nishigami T: **Malignant endocrine tumor of the pancreas associated with von Recklinghausen's disease.** *J Gastroenterol* 2002, **37**:59-67.
6. Perren A, Wiesli P, Schmid S, Montani M, Schmitt A, Schmid C, Moch H, Komminoth P: **Pancreatic endocrine tumors are a rare manifestation of the neurofibromatosis type I phenotype: molecular analysis of a malignant insulinoma in a NF-I patient.** *Am J Surg Pathol* 2006, **30**:1047-1051.
7. Karatzas G, Kouraklis G, Karayiannakis A, Patapis P, Givalos N, Kaperonis E: **Ampullary carcinoid and jejunal stromal tumour associated with von Recklinghausen's disease presenting as gastrointestinal bleeding and jaundice.** *Eur J Surg Oncol* 2000, **26**:428-429.
8. Kramer K, Siech M, Strater J, Aschoff AJ, Henne-Bruns D: **[GI hemorrhage with fulminant shock induced by jejunal gastrointestinal stromal tumor (GIST) coincident with duodenal neuroendocrine carcinoma (NET) + neurofibromatosis (NF) – case report and review of the literature].** *Z Gastroenterol* 2005, **43**:281-288.
9. Kramer K, Hasel C, Aschoff AJ, Henne-Bruns D, Wuerl P: **Multiple gastrointestinal stromal tumors and bilateral pheochromocytoma in neurofibromatosis.** *World J Gastroenterol* 2007, **13**:3384-3387.
10. Lisewski D, Ryan S, Lim EM, Frost F, Nguyen H: **Concomitant composite adrenal pheochromocytoma, multiple gastric stromal tumours and pseudohermaphroditism in a patient with von Recklinghausen's disease.** *Int Semin Surg Oncol* 2006, **3**:11.
11. Rizzo S, Bonomo S, Moser A, Bottura D, Castellini C, Mazzola F, Lauro E, Vicenzi L, Betresini B, Angeli G, Brazzarola P, D'Azzò G, Rosa G: **[Bilateral pheochromocytoma associated with duodeno-jejunal GIST in patient with von Recklinghausen disease: report of a clinical case].** *Chir Ital* 2001, **53**:243-246.
12. Teramoto S, Ota T, Maniwa A, Matsui T, Itaya N, Aoyagi K, Kusanagi H, Narita M: **Two von Recklinghausen's disease cases with pheochromocytomas and gastrointestinal stromal tumors (GIST) in combination.** *Int J Urol* 2007, **14**:73-74.
13. Usui M, Matsuda S, Suzuki H, Hirata K, Ogura Y, Shiraishi T: **Somatostatinoma of the papilla of Vater with multiple gastrointestinal stromal tumors in a patient with von Recklinghausen's disease.** *J Gastroenterol* 2002, **37**:947-953.
14. Pagogna S, Zanini N, Tomassetti P, Casadei R, Grottola T, Ricci C, Minni F: **Neuroendocrine Tumor of the Pancreas and GIST: Is there a Correlation?** *J Pancreas (Online)* 2004, **6**:501-502.
15. Guiteau J, Fanucchi M, Folpe A, Staley CA III, Kooby DA: **Hypoglycemia in the setting of advanced gastrointestinal stromal tumor.** *Am Surg* 2006, **72**:1225-1230.
16. O'Reilly MS, Holmgren L, Shing Y, Chen C, Rosenthal RA, Moses M, Lane WS, Cao Y, Sage EH, Folkman J: **Angiostatin: a novel angiogenesis inhibitor that mediates the suppression of metastases by a Lewis lung carcinoma.** *Cell* 1994, **79**:315-328.
17. Ding G, Yang J, Cheng S, Kai L, Nan L, Zhang S, Cong W, Wu M: **A rare case of rapid growth of exophytic gastrointestinal stromal tumor of the stomach.** *Dig Dis Sci* 2005, **50**:820-823.
18. Maertens O, Prenen H, Debiec-Rychter M, Wozniak A, Sciot R, Pauwels P, De Wever I, Vermeesch JR, de Raedt T, De Paepe A, Speleman F, van Oosterom A, Messiaen L, Legius E: **Molecular pathogenesis of multiple gastrointestinal stromal tumors in NF1 patients.** *Hum Mol Genet* 2006, **15**:1015-1023.

Publish with **BioMed Central** and every scientist can read your work free of charge

"BioMed Central will be the most significant development for disseminating the results of biomedical research in our lifetime."

Sir Paul Nurse, Cancer Research UK

Your research papers will be:

- available free of charge to the entire biomedical community
- peer reviewed and published immediately upon acceptance
- cited in PubMed and archived on PubMed Central
- yours — you keep the copyright

Submit your manuscript here:
http://www.biomedcentral.com/info/publishing_adv.asp

