

Morphological and biomolecular evidence for tuberculosis in 8th century AD skeletons from Bélmegyer-Csömöki domb, Hungary

Molnár, Erika; Donoghue, Helen D.; Lee, Oona Y.-c.; Wu, Houdini H.t.; Besra, Gurdyal S.; Minnikin, David E.; Bull, Ian D.; Llewellyn, Gareth; Williams, Christopher M.; Spekter, Olga; Pálfi, György

DOI:

[10.1016/j.tube.2015.02.032](https://doi.org/10.1016/j.tube.2015.02.032)

License:

Other (please specify with Rights Statement)

Document Version

Peer reviewed version

Citation for published version (Harvard):

Molnár, E, Donoghue, HD, Lee, OY, Wu, HHT, Besra, GS, Minnikin, DE, Bull, ID, Llewellyn, G, Williams, CM, Spekter, O & Pálfi, G 2015, 'Morphological and biomolecular evidence for tuberculosis in 8th century AD skeletons from Bélmegyer-Csömöki domb, Hungary', *Tuberculosis*. <https://doi.org/10.1016/j.tube.2015.02.032>

[Link to publication on Research at Birmingham portal](#)

Publisher Rights Statement:

NOTICE: this is the author's version of a work that was accepted for publication. Changes resulting from the publishing process, such as peer review, editing, corrections, structural formatting, and other quality control mechanisms may not be reflected in this document. Changes may have been made to this work since it was submitted for publication. A definitive version was subsequently published as Molnár E, Donoghue HD, Lee OY-C, Wu HHT, Besra GS, Minnikin DE, Bull ID, Llewellyn G, Williams CM, Spekter O, Pálfi G, Morphological and biomolecular evidence for tuberculosis in 8th century AD skeletons from Bélmegyer-Csömöki domb, Hungary, *Tuberculosis* (2015), doi: 10.1016/j.tube.2015.02.032.

General rights

Unless a licence is specified above, all rights (including copyright and moral rights) in this document are retained by the authors and/or the copyright holders. The express permission of the copyright holder must be obtained for any use of this material other than for purposes permitted by law.

- Users may freely distribute the URL that is used to identify this publication.
- Users may download and/or print one copy of the publication from the University of Birmingham research portal for the purpose of private study or non-commercial research.
- User may use extracts from the document in line with the concept of 'fair dealing' under the Copyright, Designs and Patents Act 1988 (?)
- Users may not further distribute the material nor use it for the purposes of commercial gain.

Where a licence is displayed above, please note the terms and conditions of the licence govern your use of this document.

When citing, please reference the published version.

Take down policy

While the University of Birmingham exercises care and attention in making items available there are rare occasions when an item has been uploaded in error or has been deemed to be commercially or otherwise sensitive.

If you believe that this is the case for this document, please contact UBIRA@lists.bham.ac.uk providing details and we will remove access to the work immediately and investigate.

Accepted Manuscript

Morphological and biomolecular evidence for tuberculosis in 8th century AD skeletons from Bélmegyer-Csömöki domb, Hungary

Erika Molnár, Helen D. Donoghue, Oona Y-C. Lee, Houdini H.T. Wu, Gurdyal S. Besra, David E. Minnikin, Ian D. Bull, Gareth Llewellyn, Christopher M. Williams, Olga Spekker, György Pálfi

PII: S1472-9792(15)00033-5

DOI: [10.1016/j.tube.2015.02.032](https://doi.org/10.1016/j.tube.2015.02.032)

Reference: YTUBE 1293

To appear in: *Tuberculosis*



Please cite this article as: Molnár E, Donoghue HD, Lee OY-C, Wu HHT, Besra GS, Minnikin DE, Bull ID, Llewellyn G, Williams CM, Spekker O, Pálfi G, Morphological and biomolecular evidence for tuberculosis in 8th century AD skeletons from Bélmegyer-Csömöki domb, Hungary, *Tuberculosis* (2015), doi: 10.1016/j.tube.2015.02.032.

This is a PDF file of an unedited manuscript that has been accepted for publication. As a service to our customers we are providing this early version of the manuscript. The manuscript will undergo copyediting, typesetting, and review of the resulting proof before it is published in its final form. Please note that during the production process errors may be discovered which could affect the content, and all legal disclaimers that apply to the journal pertain.

**Morphological and biomolecular evidence for tuberculosis in 8th century AD skeletons from
Bélmegyer-Csömöki domb, Hungary**

Erika Molnár^{a*}, Helen D. Donoghue^b, Oona Y-C. Lee^c, Houdini H.T. Wu^c, Gurdyal S. Besra^c,
David E. Minnikin^c, Ian D. Bull^d, Gareth Llewellyn^e, Christopher M. Williams^e, Olga Spekker^a and
György Pálfi^a

^a Department of Biological Anthropology, University of Szeged, Szeged, Hungary

^b Centre for Clinical Microbiology and Centre for the History of Medicine, University College
London, London, UK

^c Institute of Microbiology and Infection, School of Biosciences, University of Birmingham,
Edgbaston, Birmingham, UK

^d Organic Geochemistry Unit, School of Chemistry, University of Bristol, Bristol, UK

^e National Mass Spectrometry Service Centre, School of Medicine, Grove Building, Swansea
University, Swansea, UK

Email addresses:

balinte@bio.u-szeged.hu; h.donoghue@ucl.ac.uk; o.y.lee@bham.ac.uk; h.wu.2@bham.ac.uk;
g.besra@bham.ac.uk; d.e.minnikin@bham.ac.uk; ian.d.bull@bristol.ac.uk;
g.llewellyn@swansea.ac.uk; christopher.matthew.williams@swansea.ac.uk;
olga.spekker@gmail.com; palfigy@bio.u-szeged.hu

24 *Corresponding author:

25 H-6724, Szeged

26 Közép fasor 52.

27 E-mail : balinte@bio.u-szeged.hu

28 Fax/Telephone : +36 62 544 314

29 Word count summary : 184

30 Word count (excluding summary and references) : 3075

31

Summary

Macromorphological analysis of skeletons, from 20 selected graves of the 8th century AD BÉlmegyer-Csömöki domb, revealed 19 cases of possible skeletal tuberculosis. Biomolecular analyses provided general support for such diagnoses, including the individual without pathology, but the data did not show coherent consistency over the range of biomarkers examined. Amplification of ancient DNA fragments found evidence for the *Mycobacterium tuberculosis* complex DNA only in five graves. In contrast, varying degrees of lipid biomarker presence were recorded in all except two of the skeletons, though most lipid components appeared to be somewhat degraded. Mycobacterial mycolic acid biomarkers were absent in five cases, but the weak, possibly degraded profiles for the remainder were smaller and inconclusive for either tuberculosis or leprosy. The most positive lipid biomarker evidence for tuberculosis was provided by mycolipenic acid, with 13 clear cases, supported by five distinct possible cases. Combinations of mycocerosic acids were present in all but three graves, but in one case a tuberculosis-leprosy co-infection was indicated. In two specimens with pathology, no lipid biomarker evidence was recorded, but one of these specimens provided *M. tuberculosis* complex DNA fragments.

Key words: ancient DNA; lipid biomarkers; *Mycobacterium tuberculosis* complex; palaeopathology; PCR

1. Introduction

The macromorphological diagnosis of skeletal tuberculosis (TB) in human remains is based upon the detection of secondary skeletal lesions.¹ The most common representation of skeletal TB is spondylitis tuberculosa, which affects the vertebral column. After vertebral involvement, the second most frequent alteration in TB is arthritis of the large, weight-bearing joints.² Initially, the diagnosis of TB in osteoarchaeological samples focused only on these classical TB lesions, representing a fairly developed stage of tuberculosis. However, TB may have affected many individuals without classical pathological changes, thus patients died in an earlier stage of tuberculosis long before these symptoms could have developed. Clearly, this early-stage TB is not recognizable on the basis of classical TB alterations, so if we consider only individuals with visible TB-related lesions, it is likely this will significantly underestimate the prevalence of tuberculosis in the examined historical populations.^{1,3}

Because of the problems of tuberculosis diagnostics, the importance of establishing diagnostic criteria for early-stage TB became recognized in the late 20th century. A number of studies – mainly based on the examination of skeletal collections with known causes of death – have focused on searching for atypical or early-stage lesions in connection with tuberculosis infection. These investigations enabled the recognition of three types of atypical or early-stage TB alterations: rib lesions, superficial vertebral changes including hypervascularisation, and endocranial alterations.³⁻⁷ Positive correlations between tuberculosis and stress indicators, such as long bone periostitis, *cribra orbitalia* and *cribra cranii*, were also recognized.^{7,8} Since the 1990s, the identification of skeletal tuberculosis in ancient human remains has been facilitated by the confirmation of atypical or early-stage TB lesions by new biomolecular methods based on mycobacterial ancient DNA (aDNA) and lipid biomarker analyses.^{1,9-12}

In 1990, the first paleopathological analyses of the 8th century AD series Bélmegyer-Csömöki domb were essentially based on macromorphological and radiological examinations, biomolecular methods were used only in a few cases. From a macromorphological point of view, those investigations only considered classical TB alterations.^{9,13,14,15} An advanced-age female skeleton from the grave No. 65 showed severe osteolytic lesions of the anterior portion of the thoracic and lumbar vertebral bodies, causing an unequal collapse, which led to angular kyphosis (Suppl. Fig. S1 a-b).¹⁴ Mycobacterial DNA targets IS6110 and the 65-kDa antigen gene, of the *Mycobacterium tuberculosis* complex (MTBC), were found in samples from this specimen.⁹ In another case, of a mature male individual (grave No. 90), the pathological remodelling and fusion of the lumbosacral region and the irregular *ante-mortem* erosion on the ventral surface of the sacrum, support the diagnosis of a lumbo-sacral tuberculous involvement with cold abscess. In addition, the severe destruction both of the left hip bone and proximal femur is suggestive of tuberculous arthritis or *coxitis tuberculosa* (Suppl. Fig. S1 c-d).¹⁵ The diagnosis of skeletal TB was confirmed by biomolecular results, the identification of the DNA-fragment (65-kDa antigen gene) of the MTBC was successful.⁹ In a further case, the complete ankylosis of the right knee indicated *gonitis tuberculosa* of an elderly male individual from grave No. 215.¹³

Marcsik and co-workers published two further classical TB cases in 2007.¹⁶ A young female skeleton from grave No. 38 exhibited signs of probable tuberculous arthritis (*coxitis tuberculosa*) of the right hip joint. Skeletal remains of an adult male individual (grave No. 189) presented complete ankylosis of the 9th and 10th thoracic vertebrae and fusion of the 1st and 2nd and the 3rd and 4th lumbar vertebrae. In addition, new bone formation and osteophytes were found on the ventral surfaces of all lumbar vertebral bodies. These alterations suggest the diagnosis of spondylitis tuberculosa.¹⁶

The above mentioned former investigations of the series from the Bélmegyer-Csömöki domb have provided interesting paleopathological cases of skeletal tuberculosis. However, the complete

skeletal material has never been analysed systematically for both classical and early-stage TB lesions, and biomolecular analyses had been undertaken only in a few cases. The recent development of diagnostic criteria in the field of paleopathology of TB and biomolecular methods for detection of the MTBC encouraged us to perform a re-examination of the series from 2009. The aim of this study is to summarize the results of this re-examination.

2. Material and Methods

2.1 Archaeological background

The skeletal material for this study derives from the archaeological site of the Bélmegyer-Csömöki domb, rising about three kilometres south-east of the village Bélmegyer, in South-Eastern Hungary. During a long-running excavation (1985 – 1989), skeletal remains of 240 individuals were unearthed. On the basis of the grave goods found in the completely excavated cemetery, it was used for burials between 670 – 800 AD during the late Avar Period.^{17,18}

Our research strategy was to combine different diagnostic methods in order to get independent verification using different biomarkers. First we conducted the morphological analysis of the skeletal series. Next, bone samples were taken from the skeletal remains of the suspected TB cases. Small pieces from the same rib were selected and sent to separate centres for the aDNA and lipid biomarker analyses.

2.2 Macromorphological analysis

The paleopathological examination of the mostly well-preserved skeletal remains of the 240 individuals (95 males, 72 females, 73 undeterminable) was carried out in the Department of Biological Anthropology, University of Szeged, Hungary. These investigations were performed using macromorphological methods, focussing on previously detailed classical² and atypical TB alterations.³⁻⁷

2.3 *Mycobacterial aDNA analysis*

2.3.1 *Mycobacterial DNA extraction*

Possible cases of skeletal TB, defined according to skeletal morphological alterations, were examined for the presence of aDNA from the *Mycobacterium tuberculosis* complex (MTBC). Recommended protocols for aDNA work were followed¹⁹ with separate rooms and equipment for different stages of the process. Well-established methods were employed for aDNA extraction and amplification²⁰⁻²⁷ as detailed in Donoghue *et al* in this volume²⁸ and in Supplementary data. The approach used was of a slow but thorough period of sample disruption, one aliquot treated with N-phenacylthiozolium bromide (PTB), to cleave any covalent cross-links thus facilitating DNA strand separation and amplification.²¹ Subsequently, samples were treated with guanidium thiocyanate, followed by sample and bacterial cell disruption, using boiling and snap-freezing in liquid nitrogen. All fractions of the sample were used in the extraction. DNA was captured with silica and the pellets washed and dried.²⁸ Silica supernates from PTB-negative samples were also processed by removal of protein followed by DNA precipitation with isopropanol (−20 °C).²⁸ Dried samples were re-hydrated with elution buffer and used immediately or stored at −20 °C. Negative extraction controls were processed in parallel with the test samples.

2.3.2 DNA amplification and detection

Two specific regions of the *M. tuberculosis* complex were targeted – the repetitive elements IS6110 (1–25 copies/cell) and IS1081 (6 copies/cell). The IS6110 primers used for conventional PCR had a target region of 123 bp²² and the IS1081 primers produce an amplicon of 113 bp.²³ Later, specific *M. tuberculosis* primers and a fluorescent probe were used²⁴ to enable shorter DNA fragments to be detected in a real-time PCR reaction (Supplementary data).

2.3.3 The PCR conditions

The PCR mix included 2mM bovine serum albumin to reduce PCR inhibition²⁵ and 2.0mM MgCl₂. PCR assays were initially run at an annealing temperature of 58°C and amplified DNA was

examined by agarose gel electrophoresis.²⁶ Subsequently, amplification was performed in a final volume of 25µl using a RotorGene[®] 3000 (Qiagen) real-time platform²⁷ to enable the detection of DNA using SYBR Green and melt analysis or specific primers with fluorescent probe. Annealing was at 60°C. A hot-start *Taq* polymerase was used to minimize non-specific primer and template binding. Negative DNA extraction and PCR controls were processed alongside the test samples.

2.4 Lipid Biomarker Analysis

Details of the methods and analysis are given in the Supplementary data. Specimens were hydrolysed by heating with 30% potassium hydroxide in methanol (2ml) and toluene (1ml) at 100°C overnight.^{11,29} In parallel, standard biomass of *M. tuberculosis* and *M. leprae* was processed. Long-chain compounds were extracted as described previously²⁹ and the extract was treated with pentafluorobenzyl bromide, under phase-transfer conditions^{11,29} to convert acidic components into pentafluorobenzyl (PFB) esters. Subsequent separation on an Alltech 209250 (500mg) normal phase silica gel cartridge gave fractions containing non-hydroxylated fatty acid PFB esters, mycolic acid (MA) PFB esters and free phthiocerols.^{11,29} The MA PFB esters reacted with pyrenebutyric acid (PBA) to produce PBA-PFB MA derivatives, which were purified on an Alltech 205250 (500mg) C₁₈ reverse phase cartridge.^{11,29} The PBA-PFB mycolates were analysed by reverse phase HPLC, as described previously.^{11,29} The non-hydroxylated PFB ester fractions were refined on an Alltech 205250 (500mg) reverse phase silica gel cartridge, using a water-methanol/methanol/methanol-toluene elution sequence.²⁹ A fraction enriched in mycocerosic acid and other longer chain (> C₂₀) PFB esters was eluted by 100% methanol with the more usual C₁₂ to C₂₀ esters eluting in the earlier water/methanol fractions. The fractions containing possible mycocerosates, were analysed by negative ion chemical ionization gas chromatography mass spectrometry (NICI-GCMS), as previously described.²⁹

3. Results

3.1 Macromorphological analysis

During the macromorphological analysis of the skeletal material of the Bélmegyer-Csömöki domb, 19 cases of probable skeletal tuberculosis were detected. Classical TB changes were observed in the five cases detailed above in the Introduction (Suppl. Fig. S1 a-d; Table 1), while atypical or early-stage TB lesions were observed in a further 14 cases (Suppl. Fig. S2 a-c; Table 1). It is clear, therefore, that these atypical or early TB changes occurred significantly more often than the classical alterations. Only grave No. 86 showed no macromorphological evidence of tuberculosis (Table 1).

The most frequent lesions were periosteal reactions on the visceral rib surfaces and abnormal vertebral vascularisation. Ten cases of superficial vertebral changes were detected (Table 1). With the exception of three specimens (two mature males and one elderly female), the affected individuals belong to younger age groups: one Infans II, three juveniles and three young adult males. Eight individuals exhibited hypervascularisation of the anterior aspect of vertebral bodies, while lytic vertebral lesions were revealed in only two cases.

As for rib changes, eight individuals (one juvenile, four adults, two mature and one elderly) showed signs of periosteal appositions on the visceral costal surfaces (Table 1). In the majority of the cases, rib periostitis showed a woven-remodelled character, indicating a less active process generating these pathological changes. In two other cases (grave No. 17 and grave No. 212) it was noticed that the visceral surfaces of ribs had a roughened texture.

Endocranial alterations were revealed in five individuals only (Table 1). Except for a mature male specimen (grave No. 33), the affected individuals represent younger age groups: one juvenile and three young adults (one male and two females). Concerning lesion morphology, abnormal blood vessel impressions on the internal surface of the skull were observed in three of the five cases, though the endocranial lamina of grave No. 22 exhibited small granular impressions similar

to those described by Schultz⁵ and in the skeleton of a young adult female individual (grave No. 233) *serpens endocrania symmetrica* (SES) was identified.

With the exception of two cases (grave No. 88 and grave No. 188), an association of different alterations could be detected. Atypical or early-stage TB changes were accompanied by stress factors in a number of cases: *cribra orbitalia* (mainly the porotic form) was observed in seven cases, while long bone periostitis occurred in six cases (Table 1). Long bone periostitis appeared mostly on femora and tibiae, but in three cases the long bones of the upper extremities were also affected.

3.2 Biomolecular Analyses

The aDNA amplification studies gave positive results for nine of the 20 graves investigated, but for only one of the four “classical TB cases” (Table 1). Full data of the aDNA analysis are provided in Supplementary data. Total mycolic acid (MA) profiles are recorded in Fig. 1 that also includes a summary of the overall lipid biomarker and aDNA results. All the MA profiles were too weak to allow further diagnostic analyses, by sequential normal and reverse phase HPLC.^{11,29} Material from five graves (Nos. 33, 66, 154, 188, 212) yielded no MAs. Fig. 2 shows three representative profiles of mycolipenic (ML) and mycocerosic (MC) acids; full data are provided in Supplementary Figures S3, S4 and S5.

The results of the lipid biomarker analyses could be placed into 6 groups (Table 1, Figs. S3-5). Group 1 (grave Nos. 22, 86, 88, 134) had clear evidence of all three MA, ML and MC lipid biomarker classes; grave No. 22, however, also included C₃₃ and C₃₄ mycocerosates, indicative of leprosy. The major Group 2 (grave Nos. 12, 17, 48, 65, 90, 189, 215) was characterised by the presence of a clear signal for mycolipenate (ML), with less convincing evidence for the other MA and MC classes. Group 3 (grave Nos. 66, 188) had two representatives with good ML, weak MCs, but no MA; a single member of Group 4 (grave No. 154) had only a poor ML signal. Four

representatives in Group 5 (grave Nos. 38, 92, 116, 233) provided weak inconclusive evidence for ML and MC biomarkers. Final Group 6 (grave Nos. 33, 212) lacked any evidence of mycobacterial lipid biomarkers. A close correlation with the aDNA data was not observed. Only one (grave No. 88) of four in the best Group 1 lipid class gave amplified DNA. Correlation was better for the Group 2 lipid class with four of seven having aDNA. In the less strong or negative lipid Groups 3-6, only one grave in each group had a positive aDNA result.

4. Discussion and conclusions

In 19 out of the 20 skeletons from BÉlmegyer-Csömöki domb a range of macromorphological changes, indicative of tuberculosis, were observed. Only nine of the 20 graves yielded *M. tuberculosis* aDNA on amplification. Lipid biomarker evidence for *M. tuberculosis* was discerned in all but two of the specimens, but the strength and conclusiveness of the lipid signals could be allocated to five levels (Groups 1-5) (Fig. 2). Taken by themselves, the weak total mycolic acid profiles (Fig. 2) cannot be regarded as positive evidence for ancient tuberculosis. The constituents of the profiles are significantly smaller than those of standard *M. tuberculosis*, suggesting either considerable degradation or the presence of environmental mycobacteria. The former alternative is favoured, as the two specimens (grave Nos. 33, 212) that lacked any evidence of mycolipenate (ML) and mycocerosate (MC) biomarkers (Table 1), showed no evidence of any mycolates (Fig. 2). Given that assumption, the MA profiles provide background support for mycobacterial infection.

The most positive evidence for the presence of tuberculosis resides in the MLs, which were found to be usually, as strong as, or stronger than the MCs, an exception being grave No. 88 with an excellent MC profile. Indeed in grave No. 154 the only lipid biomarker evidence is a very weak ML signal; this is probably genuine as aDNA was amplified from this sample.

Of five classical tuberculosis cases (Table 1) with skeletal alterations characteristic for advanced stage TB, one only (grave No. 189) was positive for MTBC DNA with clear lipid biomarker

support (Fig. 2; Table 1). Four of the diagnosed classical TB cases were DNA negative. However, in three of these negative cases (grave Nos. 65, 90, 215) the diagnosis of skeletal tuberculosis was confirmed by lipid biomarker analysis with quite strong evidence (Fig. 2). For grave No. 38, lipid biomarker data were weak.

For cases, showing atypical or early-stage TB lesions (Table 1), many of the biomarker results were inconsistent. The best lipid profiles (Group. 1) were recorded for grave Nos. 22, 86, 88 and 134, but only the very fragmented material from grave No. 88 was supported by aDNA. Interestingly, grave No. 22 appeared to be a co-infection with tuberculosis and leprosy, the former being confirmed with a strong mycolipenate peak and the latter by C₃₃ and C₃₄ mycocerosates (Fig. 2). The next Group 2 lipid biomarker level, with clear ML backed up by MCs in seven graves (Nos. 12, 17, 48, 65, 90, 189, 215) was supported by aDNA in three atypical cases (grave Nos. 12, 17, 48) in addition to the classical case in grave No. 189 (Table 1). Only one (grave No. 66) of the two Group 3 biomarker level specimens had aDNA support, but both graves (Nos. 66, 188) had good ML backed up by weak but clear MCs. Dropping down to the single lipid biomarker Group 4 representative (grave No. 154), as mentioned above, aDNA amplification was supported by a weak but clear ML. The four graves (Nos. 38, 92, 116, 233) assigned to lipid Group 5 had only minimal ML and MC evidence but aDNA was obtained from No. 92. Although grave No. 33 was MTBC DNA positive, negative lipid profiles were recorded. A juvenile male (grave No. 212.) was the only specimen showing atypical or early-stage TB lesions, where the biomolecular analyses gave negative results for the presence of both MTBC DNA and lipid biomarkers. The presence of mycolic acid biomarkers in material from grave No. 65 was previously suggested³⁰ but the scientific basis for such a diagnosis has been dismissed.³¹

Morphological assessment, detection of ancient DNA and demonstration of *M. tuberculosis* complex cell wall lipid markers proves there was widespread TB infection in this 8th century population. A variety of lesions at different stages of development were observed. The biomolecular

studies confirmed the presence of tuberculosis and lipid analysis also indicated a TB/leprosy coinfection. Our study highlights the difficulties of demonstrating TB in these individuals from over 1300 years ago and the importance of using different methods is very clear. The relative success of lipid biomarkers compared with aDNA is probably due to their greater stability over time. This underlines the complementarity of morphological, aDNA and lipid biomarkers analyses in the diagnosis of ancient TB infections.

Ethical approval

Not required

Funding

The Leverhulme Trust Project Grant F/00 094/BL (OY-CL, DEM, GSB). GSB was supported by a Personal Research Chair from Mr. James Bardrick and the UK Medical Research Council. The UK Engineering and Physical Sciences Research Council (EPSRC) funded the UK National Mass Spectrometry Facility at Swansea University (GL, CMW). The UK National Environmental Research Council (NERC) provided funding for the mass spectrometry facilities at Bristol (Contract no. R8/H12/15; www.lsmsf.co.uk) (IDB). The Hungarian Scientific Research Fund OTKA (OTKA Grant No. K78555 and NN 78696) provided funding for the macromorphological studies.

Author contributions

EM and GP conceived the study and with OS performed the macromorphological analysis. HD performed the aDNA studies. DM and GB conceived the lipid work, which was performed by OL, HW, IB, GL and CW. The lipid data were analyzed by DM, GB, OL and HW. EM, DM and HD wrote the manuscript and all authors approved the final version.

Competing interests

None declared.

References

1. Pálfi Gy, Bereczki Zs, Ortner DJ, Dutour O. Juvenile cases of skeletal tuberculosis from the Terry Anatomical Collection (Smithsonian Institution, Washington, D.C., USA). *Acta Biologica Szegediensis* 2012; **56**:1-12.
2. Ortner DJ. *Identification of paleopathological conditions in human skeletal remains*. San Diego: Academic Press, 2003.
3. Dutour O. Archaeology of human pathogens: palaeopathological appraisal of palaeoepidemiology. In: Raoult D, Drancourt M, editors. *Paleomicrobiology: past human infections*. Berlin, Heidelberg: Springer-Verlag GmbH, 2008. p. 125-144.
4. Baker BJ. Early manifestations of tuberculosis in the skeleton. In: Pálfi Gy, Dutour O, Deák J, Hutás I, editors. *Tuberculosis: past and present*. Szeged & Budapest: TB Foundation & Golden Book Publisher, 1999. p. 301-307.
5. Schultz M. Paleohistopathology of bone: a new approach to the study of ancient diseases. *Yearbook of Physical Anthropology* 2001; 44:106-147.
6. HersHKovitz I, Greenwald CM, Latimer B, Jellema LM, Wish-Baratz S, Eshed V, Dutour O, Rothschild BM. Serpens Endocrania Symmetrica (SES): a new term and a possible clue for identifying intrathoracic disease in skeletal populations. *American Journal of Physical Anthropology* 2002; 118:201-216.
7. Pálfi Gy. Paleoepidemiological reconstruction of tuberculosis with particular attention to Europe. In: Bennike P, Bodzsár E, Susanne C, eds. *Biennial Books of EAA* 2002;2:193-210.
8. Stuart-Macadam PL. Nutritional deficiency diseases: a survey of scurvy, rickets and iron deficiency anemia. In: Isçan MY, Kennedy KAR, editors. *Reconstruction of life from the skeleton*. New York: Alan R. Liss Publisher, 1989. p. 201-222.
9. Haas CJ, Zink A, Molnár E, Szeimies U, Reischl U, Marcsik A, Ardagna Y, Dutour O, Pálfi Gy, Nerlich AG. Molecular evidence for different stages of tuberculosis in ancient bone samples from Hungary. *American Journal of Physical Anthropology* 2000; 113: 293-304.

10. Zink AR, Molnár E, Motamedi N, Pálfi Gy, Marcsik A, Nerlich AG. Molecular history of tuberculosis from ancient mummies and skeletons. *International Journal of Osteoarchaeology* 2007; 17:380-391.
11. HersHKovitz I, Donoghue HD, Minnikin DE, Besra GS, Lee OY-C, Gernaey AM, Galili E, Eshed V, Greenblatt CL, Lemma E, Bar-Gal GK, Spigelman M. Detection and molecular characterization of 9000-year-old *Mycobacterium tuberculosis* from a Neolithic settlement in the Eastern Mediterranean. *PLoS ONE* 2008; 3:e3426.
12. Pósa A, Maixner F, Lovász G, Molnár E, Bereczki Zs, Perrin P, Zink AR, Pálfi Gy. Revision of tuberculous lesions in the Bácsalmás-Óalmás series – preliminary morphological and biomolecular studies. *Anthropologischer Anzeiger* 2012, doi: 10.1127/0003-5548/2012/0260.
13. Pálfi Gy, Csernus Z. Arthrite infectieuse ankylosante dans une série du VIII^e siècle en Hongrie. *Paléobios* 1990; 6:37-41.
14. Pálfi Gy. The osteoarchaeological evidence of vertebral tuberculosis in the 8th century. *Acta Biologica Szegediensis* 1991; 37:101-105.
15. Pálfi Gy, Marcsik A, Kovács J. Lumbosacral and hip tuberculosis in a Migration period skeleton. *Journal of Paleopathology* 1992; 4:179-184.
16. Marcsik A, Molnár E, Ősz B. *Specifikus fertőző megbetegedések csontelváltozásai történeti népesség körében*. Szeged: JatePress, 2007.
17. Medgyesi P. Késő avar temető BÉlmegyer-Csömöki dombon (Előzetes jelentés). Spätawarenzeitliches Gräberfeld auf Hügel BÉlmegyer-Csömök (Vorbericht). In: *A Móra Ferenc Múzeum Évkönyve*. Szeged: 1991. p. 241-256.
18. Medgyesi P. BÉlmegyer. In: Jankovich BD, editor. *Magyarország régészeti topográfiája. 10. Békés megye régészeti topográfiája*. Budapest: Akadémiai Kiadó, 1998. p. 342-348.
19. Taylor GM, Mays SA, Huggett JF. Ancient DNA (aDNA) studies of man and microbes: general similarities, specific differences. *International Journal of Osteoarchaeology* 2010; 20:747-751.

20. Donoghue HD, Marcsik A, Matheson C, Vernon K, Nuorala E, Molto J, Greenblatt C, Spigelman M. Co-infection of *Mycobacterium tuberculosis* and *Mycobacterium leprae* in human archaeological samples—a possible explanation for the historical decline of leprosy. *Proceedings of the Royal Society B: Biological Sciences* 2005; 272:389-394.
21. Poinar HN, Hofreiter M, Spaulding WG, Martin PS, Stankiewicz BA, Bland H, Evershed EP, Possnert G, Pääbo S. Molecular coproscopy: dung and diet of the extinct ground sloth *Nothrotheriops shastensis*. *Science* 1998; 281:402-406.
22. Eisenach KD, Cave MD, Bates JH, Crawford JT. Polymerase chain reaction amplification of a repetitive DNA sequence specific for *Mycobacterium tuberculosis*. *The Journal of Infectious Diseases* 1990; 161:977-981.
23. Taylor GM, Stewart GR, Cooke M, Chaplin S, Ladva S, Kirkup J, Palmer S, Young DB. Koch's Bacillus—a look at the first isolate of *Mycobacterium tuberculosis* from a modern perspective. *Microbiology* 2003; 149:3213-3220.
24. Évinger S, Bernert Zs, Fóthi E, Wolff K, Kővári I, Marcsik A, Donoghue HD, O'Grady J, Kiss KK, Hajdu T. New skeletal tuberculosis cases in past populations from Western Hungary (Transdanubia). *HOMO – Journal of Comparative Human Biology* 2011; 62:165-183.
25. Abu Al-Soud W, Rådström P. Effects of amplification facilitators on diagnostic PCR in the presence of blood, feces and meat. *Journal of Clinical Microbiology* 2000; 38:4463-4470.
26. Hajdu T, Donoghue HD, Bernert Zs, Fóthi E, Kővári I, Marcsik A. A case of spinal tuberculosis from the Middle Ages in Transylvania (Romania). *Spine* 2012; 37:e1598-1601.
27. Taylor GM, Worth DR, Palmer S, Jahans K, Hewinson RG. Rapid detection of *Mycobacterium bovis* DNA in cattle lymph nodes with visible lesions using PCR. *BMC Veterinary Research* 2007; 3:12-22.
28. Donoghue HD, Spigelman M, O'Grady J, Szikossy I, Pap I, Lee OY-C, Wu HHT, Besra GS, Minnikin DE. Ancient DNA analysis – an established technique in charting the evolution of tuberculosis and leprosy. In: *Proceedings of ICEPT-2 – The Past & Present of Tuberculosis: a*

multidisciplinary overview on the origin and evolution of TB. One of the Conference series on the occasion of the 75th Anniversary of Albert Szent-Györgyi 's Nobel Prize Award, Szeged, Hungary, 22nd – 25th March 2012.

29. Lee OY-C, Wu HHT, Donoghue HD, Spigelman M, Greenblatt CL, Bull ID, Rothschild BM, Martin LD, Minnikin DE, Besra GS. *Mycobacterium tuberculosis* complex lipid virulence factors preserved in the 17,000-year-old skeleton of an extinct bison, *Bison antiquus*. *PLoS ONE* 2012; 7:e41923.

30. Mark L, Patonai Z, Vaczy A, Lorand T, Marcsik A. High-throughput mass spectrometric analysis of 1400-year-old mycolic acids as biomarkers for ancient tuberculosis infection. *J Archaeol Sci*, 2010;37, 302–305.

31. Minnikin D, Lee OY-C, Wu HHT, Besra G, Donoghue H. Molecular biomarkers for ancient tuberculosis. In: Cardona, P-J. (ed.) *Understanding tuberculosis - deciphering the secret life of the bacilli*. Rijeka, Croatia: InTech Open Access Publisher 2012. p. 3–36. ISBN-13: 978-953-307-946. Available from: <http://www.intechopen.com/articles/show/title/molecular-biomarkers-for-ancient-tuberculosis>

Figure legends

Figure 1. Reverse phase fluorescence HPLC of total mycolates. The grave numbers are accompanied (in brackets) by the amount of sample analysed (mg). The “Lipid” column indicates the diagnostic power of mycolate (MA), mycolipenate (ML) and mycocerosate (MC) lipid biomarkers: +++++ (group 1), clear evidence of MA, ML and MC; +++ (group 2), clear ML signal with less strong MA and MC; ++ (group 3), good ML, weak MC and no MA; + (group 4), only a clear weak ML peak; +? (group 5), weak inconclusive ML and MC with some MA support; - (group 6), no evidence of mycobacterial lipids; +++++*, strong *M. tuberculosis* lipid signals with additional MC indicating *M. leprae*. The “aDNA” list records the presence of amplified DNA fragments.

Figure 2. Representative selected ion monitoring (SIM) negative ion-chemical ionization gas chromatography-mass spectrometry (NI-CI GC-MS) profiles of mycolipenate and mycocerosates. **A, C, E** grave Nos. 88 (Bristol University), 134 and 22 (Swansea University); **B, C** *M. tuberculosis* standard recorded at Bristol and Swansea, respectively; **F**, *M. leprae* standard recorded at Swansea. Ions monitored are exemplified by $C_{27} m/z$ 407 and $C_{27} m/z$ 409, representing C_{27} mycolipenate and C_{27} mycocerosate, respectively. Relative intensities (**bold in brackets**) are shown normalized to the major component (**100**).

404 **Table 1.** Data for material investigated from BÉlmegyer-Csömöki domb.

CLASSICAL TB CASES											
Gr No	sex	age at death	macromorphology			aDNA	lipid biomarkers				
			ST	CT	GT		MA	ML	MC		
38	F	16□18	□	+	□	□	+	+?	+?		
65	F	Maturus	+	□	□	□	+?	+	+		
90	M	57□62	+	+	□	□	+	+	+?		
189	M	25□28	+	□	□	+	+	+	+?		
215	F	55□60	□	□	+	□	+?	+	+		
ATYPICAL (EARLY-STAGE) TB CASES											
Gr No	sex	age at death	macromorphology					aDNA	lipid biomarkers		
			SVC	RP	EL	LBP	CO		MA	ML	MC
12	M	33□39	□	+++	□	+	□	+	+?	++	+?
17	M	22□25	+	+	+	+	+	+	+?	++	+?
22	undet.	16□18	+	□	+	□	□	□	+	++	+
33	M	40□45	+	□	+	+	+	+	□	□	□
48	M	55□60	+	+	□	+(DP)	□	+	+	+	+
66	F	61□67	+	+	□	□	□	+	□	+	+?
86	M	59□64	□	□	□	□	□	□	+	++	+
88	F	40□45	□	+++	□	□	□	+	+	+	+++
92	M	20□25	+	+++	□	+	□	+	+	+?	+?
116	F	25□30	□	+++	+	+++ (DP)	□	□	+	+?	+?
134	F	16□18	+	□	□	□	+	□	++	+	+
154	M	20□24	+	□	□	□	+	+	□	+?	□

188	undet.	7	+	□	□	□	□	□	□	++	+
212	M	18□20	+	+	□	□	□	□	□	□	□
233	F	23□25	□	□	+	□	□	□	□	+	+? +?

405

406 **Gr No** = grave No; **F** = female; **M** = male; **undet.** = undeterminable sex; **ST** = spondylitis
407 tuberculosa; **CT** = coxitis tuberculosa; **GT** = gonitis tuberculosa; **SVC** = superficial vertebral
408 changes; **RP** = rib periostitis; **EL** = endocranial lesions; **LBP** = long bone periostitis; **CO** = cribra
409 orbitalia; **DP** = diffuse periostitis; **MA** = mycolates; **ML** = mycolipenate; **MC** = mycocerosates.

410

411 Figure 1



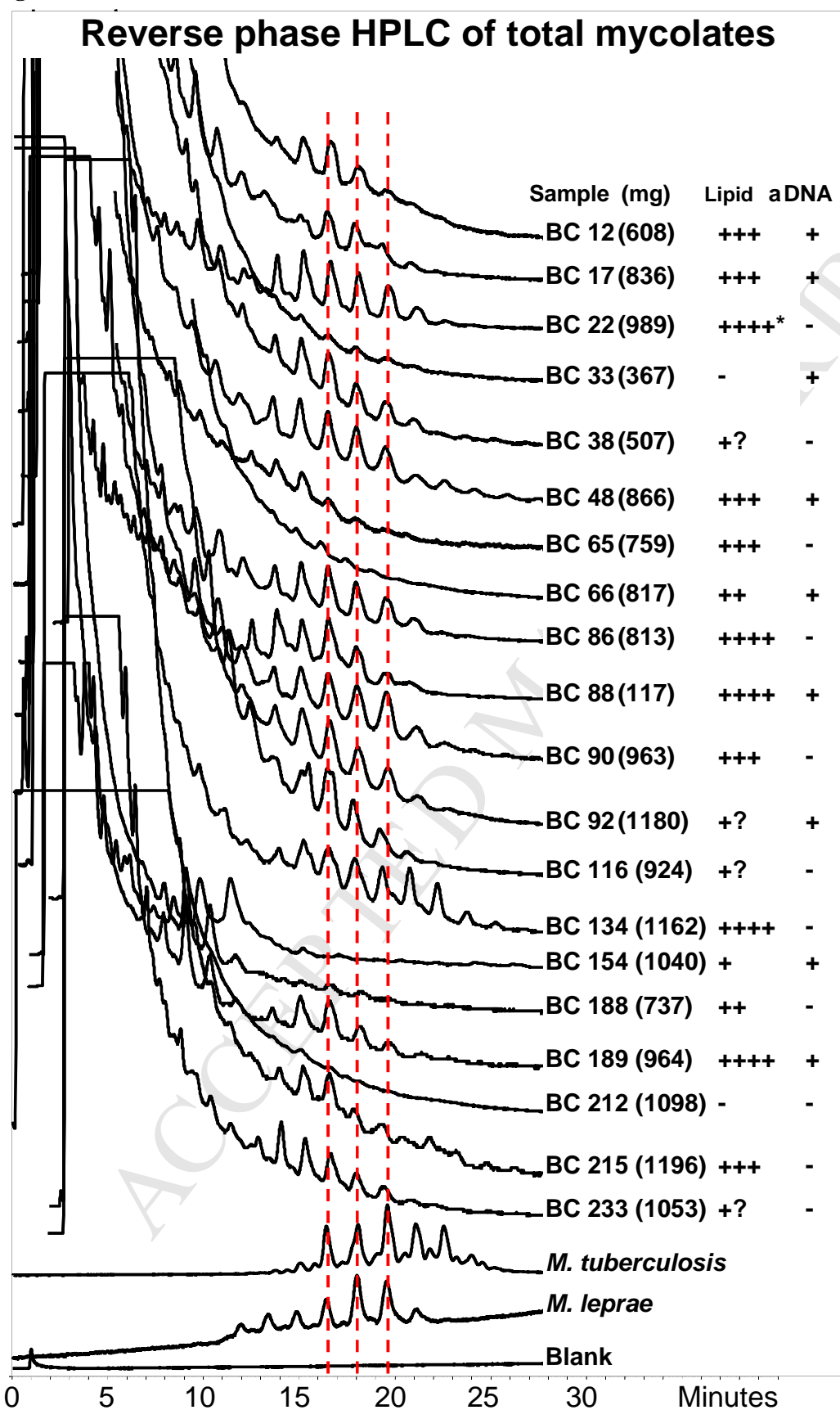

412

413 **Figure 2**



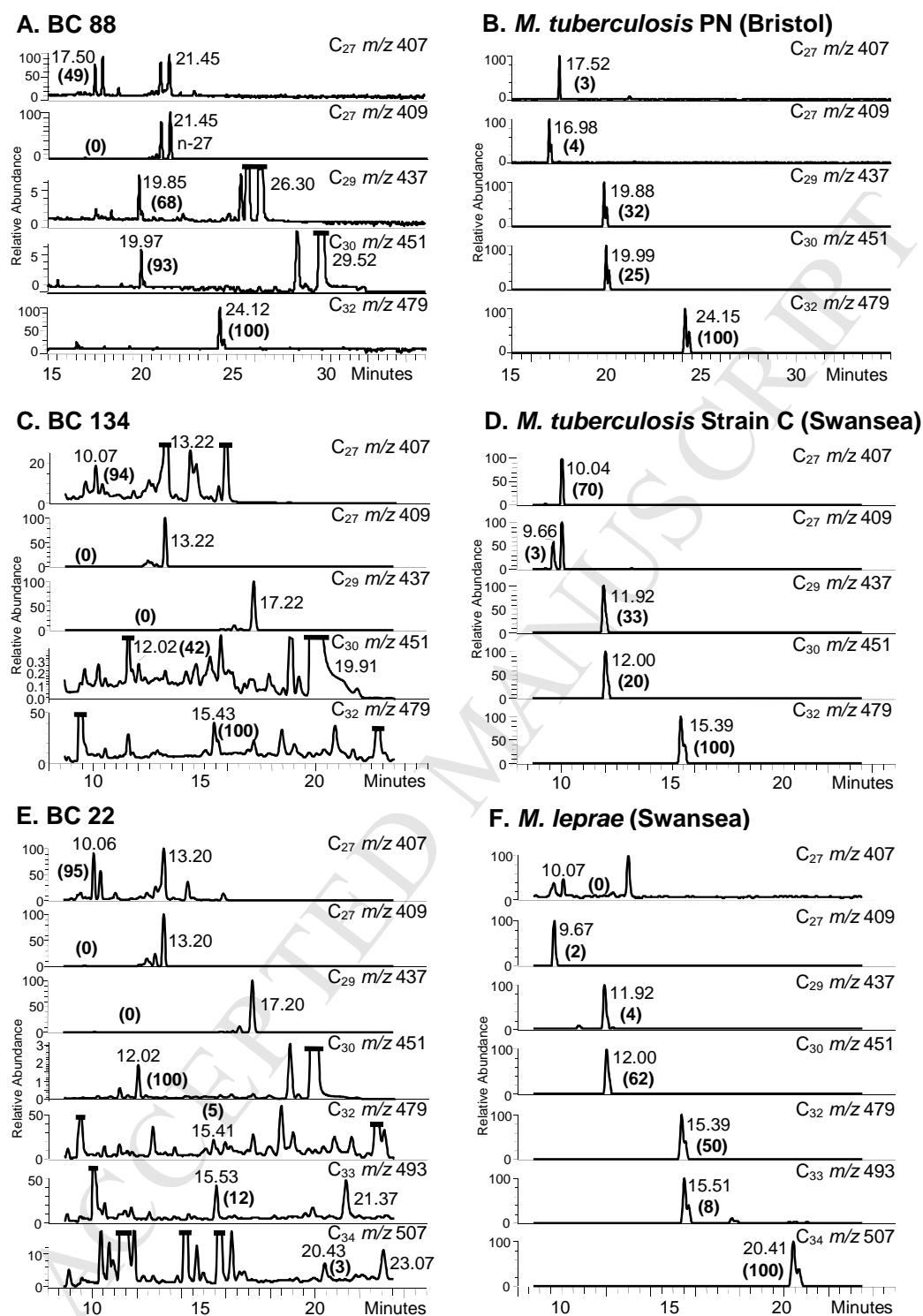

SUPPLEMENTARY DATA

Paleopathological analysis

The distinction between classical and atypical or early-stage TB cases is shown in the figures below.

Legend to Figure S1**Classical TB cases**

- a) Tuberculous spondylitis healed with gibbus formation (L1-L3) - Grave No. 65. (female, mature)
- b) Severe destruction of the 3rd vertebral body (inferior view) - Grave No. 65. (female, mature)
- c) Lumbosacral tuberculosis: severe erosion of the ventral sacral surface (traces of cold abscess) - Grave No. 90. (male, elderly)
- d) *Coxitis tuberculosa*: complete destruction and remodelling of the acetabulum - Grave No. 90. (male, elderly)

a)



b)



c)



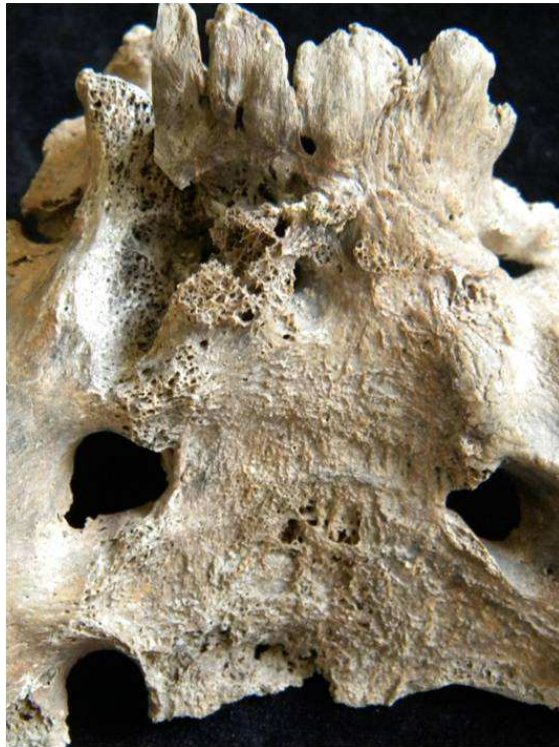

d)



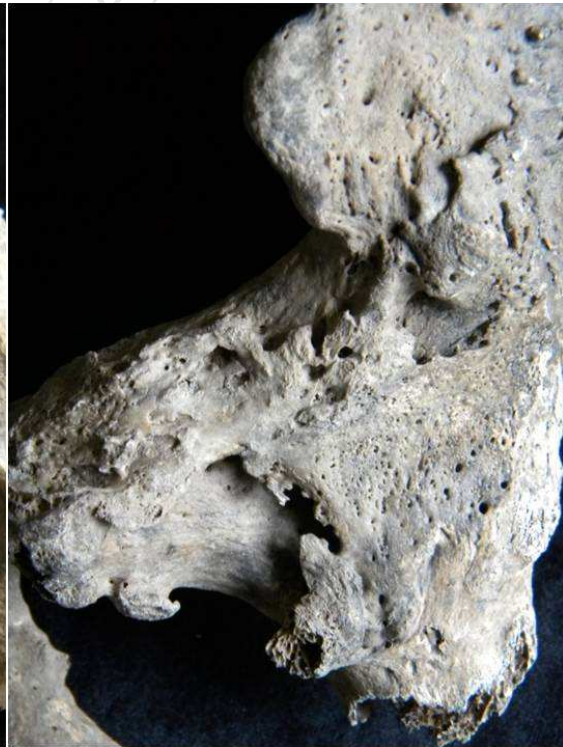

Legend to Figure S2**Atypical or early-stage TB changes**

- a) Periosteal apposition on the visceral costal surface – Grave No. 88. (female, mature)
- b) Maze like surface excavation (*serpens endocrania symmetrica*)- Grave No. 233. (female, young adult)
- c) Abnormal vertebral vascularisation - Grave No. 92. (male, young adult)

a)



b)



c)



Details of DNA extraction

(a) Disaggregation of samples and DNA extraction

A small quantity (22–78mg) of each sample was crushed by a sterile pestle in a mortar and added to 400µl of Proteinase K/EDTA. Samples were processed in batches of 7 plus a negative extraction control. The slurry was incubated at 56°C²⁴, and mixed on a bead beater daily. When the sample was solubilised, it was divided and one aliquot treated with 40µl of 0.1mol⁻¹ of N-phenacylthiozolum bromide (PTB), to cleave any covalent cross-links thus enabling DNA strand separation and amplification²¹. Sample tube contents were transferred into separate 9ml tubes of NucliSens® (bioMérieux) lysis buffer containing 5mol⁻¹ guanidium thiocyanate and incubated for 1–3 days at 56°C. To complete the disruption of bone and any mycobacterial cell wall remnants, samples were boiled, then snap-frozen in liquid nitrogen and thawed in a 65°C waterbath. This procedure was repeated twice. Sample tubes were centrifuged at 5000g for 15 min at 5°C and the supernatants carefully removed into clean, sterile tubes. DNA was captured by adding 40µl silica suspension (NucliSens®) and mixing on a rotator wheel for 1 h. Tube contents were centrifuged and silica pellets washed once with wash buffer (NucliSens®), twice with 70% (v/v) ethanol (□20°C) and once with acetone (□20°C). After drying in a heated block, DNA was eluted using 60µl elution buffer (NucliSens®), aliquoted and used immediately or stored at □20°C. Silica supernates (500µl) from PTB-negative samples were also collected from the 9ml tubes of lysis buffer, and the 2.0ml screw-capped Eppendorf tubes used to wash the silica. After chilling at 5°C, supernates were mixed vigorously for 20 s with 200µl of Protein Precipitation Solution (SLS Ltd., UK) and centrifuged for 3min at 10,000g. Any pellet was discarded and 600µl isopropanol (□20°C) added to 550µl of each supernate. Tubes were mixed by inversion 50 times and spun 3min. Supernates were discarded and tubes washed once with 500µl 70% ethanol (□20°C). After draining, tubes were dried in a heating block. Any precipitated DNA was re-hydrated with 60µl elution buffer (NucliSens®), aliquoted and used immediately or stored at □20°C. Negative extraction controls were processed in parallel with the test samples.

(b) DNA amplification and detection

Two specific regions of the MTBC were targeted in the repetitive elements IS6110 (1–25 copies/cell) and IS1081 (6 copies/cell). The IS6110 primers had a target region of 123 bp²² and the IS1081 primers designed by Taylor *et al.*²³ produce an amplicon of 113 bp. Later,

specific *M. tuberculosis* primers and a fluorescent probe were used²⁴ to enable shorter DNA fragments to be detected in a real-time PCR reaction.

(c) The PCR conditions

The PCR mix included 2mM bovine serum albumin (BSA) to reduce PCR inhibition²⁵ and 2.0mM MgCl₂. PCR assays were initially run at an annealing temperature of 58°C and amplified DNA was examined by agarose gel electrophoresis.²⁶ Subsequently, amplification was performed in a final volume of 25µl using a RotorGene© 3000 (Qiagen) real-time platform²⁷, to enable the detection of DNA using SYBR Green and melt analysis or specific primers with fluorescent probe. Annealing was at 60°C. A hot-start Taq polymerase was used to minimize non-specific primer and template binding. Negative DNA extraction and PCR controls were processed alongside the test samples.

(d) Results

Single-stage PCRs with outer primer pairs

Gel with IS6110 PCR products



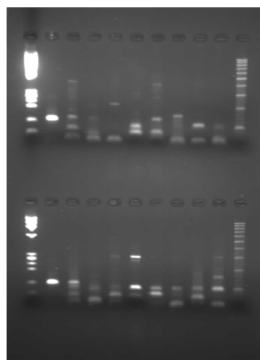

Gel with IS1081 PCR products



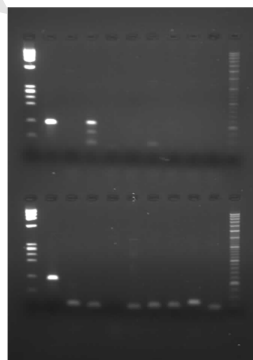

Key to abbreviations:

EC = negative extraction control; s = silica supernate (fluid left in 2 ml tubes after silica spun down, normally short aDNA fragments); LVs = large volume silica supernate (fluid left in 9 ml lysis buffer tubes after silica spun down, short aDNA fragments); wb = water blank negative control in PCR.

Lanes (left to right): 1: Phi X-174 *Hae*III markers; 11: 20bp and 100bp molecular markers

Top row: 2: +ve control; 3: BC-12s; 4: BC-12 LVs; 5: wb1; 6: BC-17s; 7: BC-17 LVs; 8: BC-22s; 9: wb2; 10: BC-22 LVs;

Bottom row: 2: +ve control; 3: BC-33s; 4: BC-33 LVs; 5: BC-38s; 6: ECs; 7: BC-38 LVs; 8: BC-48s; 9: BC-48 LVs; 10: EC LVs;

Conclusions:

IS6110: possible weak positives with BC-12 LVs and BC-17 LVs. Positive with BC-33s.

Non-specific bands from BC-12s, BC-22s, BC-33 LVs, and BC-48 LVs. Others negative.

IS1081: positive with BC-12 LVs. All other samples (except positive controls) were negative

Single-stage *IS1081* PCRs using inner primers (113 bp)



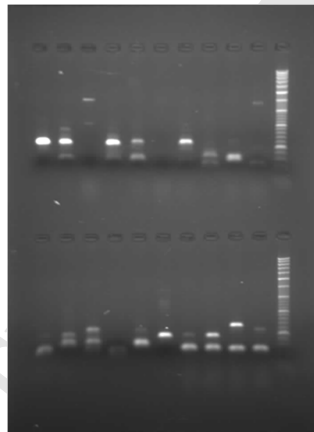

Lanes (left to right): 11: 20bp and 100bp molecular markers

Top row: Lane 1: +ve control; 2: BC-12; 3: wb5; 4: BC-12+; 5: BC-17; 6: wb6; 7: BC-17+; 8: BC-22; 9: BC22+; 10: wb7.

Bottom row: Lane 1: BC-33; 2: BC-33+; 3: BC-48; 4: wb8; 5: BC-48+; 6: EC; (lanes 7–10: different samples and another PCR)

Conclusions:

Positives from samples BC-12, BC-12+, BC-17, BC-17+, BC-48.

Doubtful results from BC-22, BC-22+ (very faint trace) and BC-48+.

Negatives from BC-33 and 33+, and all water blanks.

BC-51 was examined separately for MTB *IS1081* but was negative.

Nested IS6110 PCRs using inner primer pair



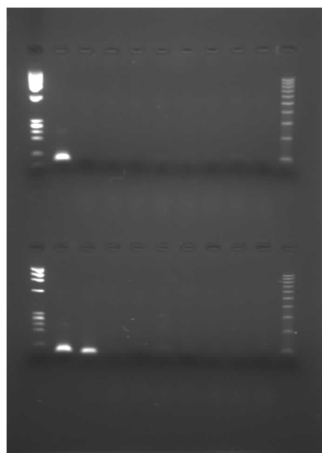

Samples loaded in the same order as above, using the stage 1 PCR products that were re-amplified for a further 25 cycles.

Conclusions:

Positive and negative controls were satisfactory. Only BC-33s was positive.

Real-time experiments were also carried out with the same primers and melt analysis. Results are summarized at the end of the document.

Real-time PCR with IS1081 primers and probe

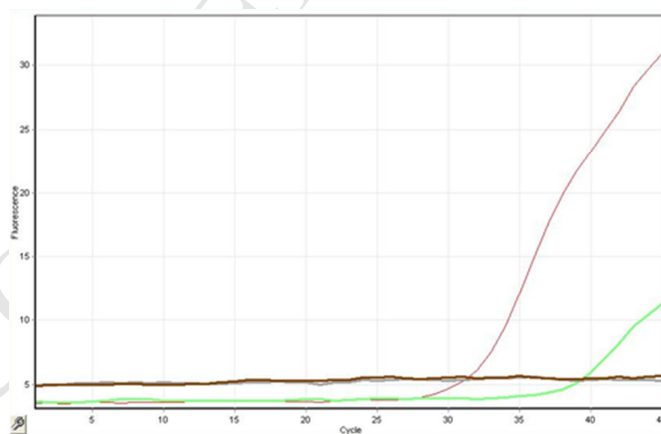

The lower the cycle threshold (C_t) the greater the quantity of target aDNA in the sample. In this image, the positive samples in order of their C_t was as follows:

Positive control (a 1/10 dilution of extract from a Vác mummy) C_t 32 cycles

BC-189+ (+ indicates the DNA was extracted using PTB) C_t 39 cycles

Negatives were obtained from BC-12, BC-22, BC-116+, BC-116, BC-134+, BC-134, BC-134s, BC-188+, BC-188, BC-189, BC-215, wb1, wb2, wb3, wb4, EC, EC1, EC+, ECs



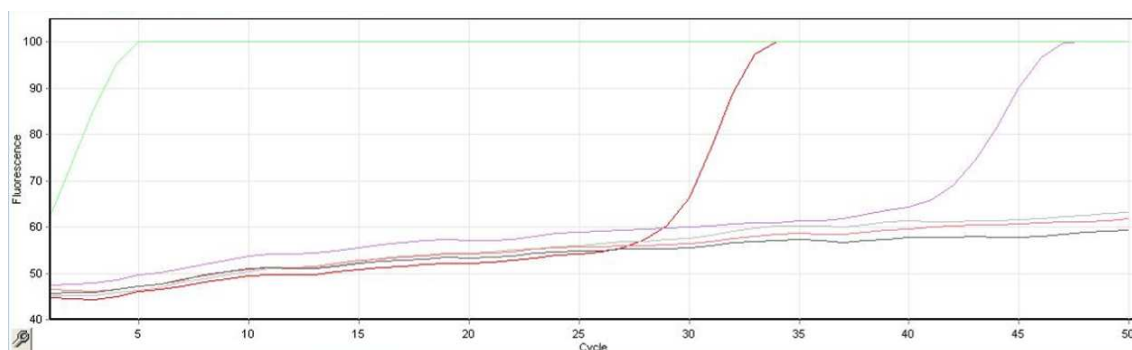

In this experiment a nested PCR was performed on the PCR product from BC-189+ which explains the high level of signal at the start of the reaction. The positive control had a C_t of 28 and sample BC-92 had a C_t of 41.

Negatives were obtained from BC-22, BC-65+, BC-65, BC-66+, BC-66, BC86+, BC-86, BC-88+, BC-88, BC-90+, BC-90, BC-92+, BC-154+, BC-154, wb1, wb2, wb3, wb4, EC+, EC.



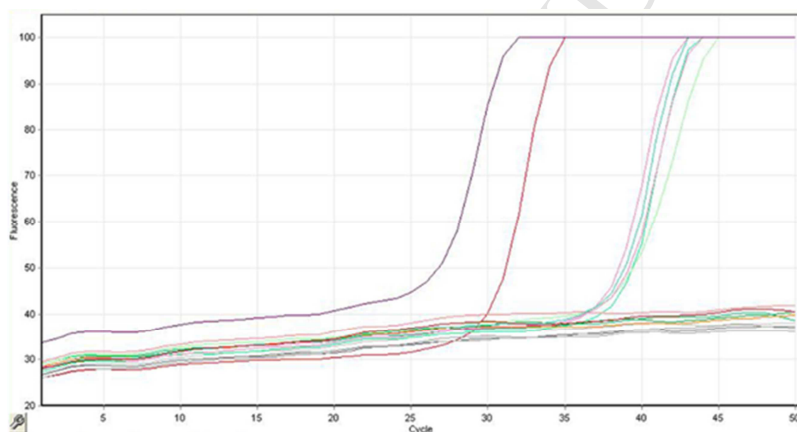

The positive control had a C_t of 28.6, BC-66s: 36.6, BC-86s: 36.9, BC-92: 36.0, BC-92s: 36.3, and BC-154: 36.1. Individual screenshots are available for each positive sample. Negative results were obtained from BC-65s, BC-86s, BC-90s, wb, EC and ECs. These results were confirmed by agarose gel electrophoresis.

Overall findings for *M. tuberculosis* complex in these samples

Positives with one or both target regions:

BC-12, BC-17, BC-33, BC-48, BC-66, BC-88, BC-92, BC-154, BC-189

Negative (but cannot exclude poor preservation):

BC-22, BC-38, BC-65, BC-86, BC-90, BC-116, BC-134, BC-188, BC-212, BC-215, BC-233

Analysis of mycolipenate and mycocerosates

The initial analyses were performed at Bristol University, using a ThermoFinnigan MAT95 XP-Trap mass spectrometer, fitted with a Phenomenex Zebron ZB-5 (5% phenyl, 95% dimethylpolysiloxane) capillary column (30 m \times 0.25 mm i.d. \times 0.25 μ m film thickness) using He as carrier gas (constant flow mode 1 ml min⁻¹) and ammonia as the CI reagent gas. A GC oven temperature gradient from 200 to 300°C at 6.7°C min⁻¹ was used, the final temperature being held for 20 min. The ion source temperature was 250°C, the injector 300°C and the transfer line 300°C. Selected ion monitoring (SIM) was used for mycocerosate ions at m/z 367.6311 (C₂₄), 395.6844 (C₂₆), 409.7111 (C₂₇), 437.7645 (C₂₉), 451.7911 (C₃₀), 479.8445 (C₃₂), 493.8712 (C₃₃) and 507.8978 (C₃₄); additionally, m/z 407.6952 was monitored for the presence of C₂₇ mycolipenic acid. Later studies were carried out at Swansea University with the same Phenomenex Zebron ZB-5 column, using He as carrier gas. PFB esters, on NCI-GCMS, fragment to produce negative carboxylate [M – H]⁻ ions, which can be detected at high sensitivity. Selected ion monitoring (SIM) was used to search for mycocerosate carboxylate ions at m/z 367.6311 (C₂₄), 395.6844 (C₂₆), 409.7111 (C₂₇), 437.7645 (C₂₉), 451.7911 (C₃₀), 479.8445 (C₃₂), 493.8712 (C₃₃) and 507.8978 (C₃₄).²⁹ Additionally, m/z 407.6952 was monitored for the presence of the C₂₇ mycolipenate carboxylate ion.²⁹ Partial racemisation of mycocerosates during the alkaline hydrolysis leads to the formation of diastereoisomers, which resolve on gas chromatography to give characteristic doublets; in contrast, mycolipenates are singlets as they cannot racemise.²⁹

Legend to Figure S3

Selected ion monitoring (SIM) negative ion chemical ionisation (NI-CI) gas chromatography mass spectrometry (GC-MS) of pentafluorobenzyl esters (Swansea University). **A.** Standard *M. leprae* (Swansea University); **B-H.** Samples extracted from graves (BC) 22, 12, 17, 33, 38, 65, 66, respectively. Intensities (**bold in brackets**) are normalised to the major component (**100**).

Figure S3



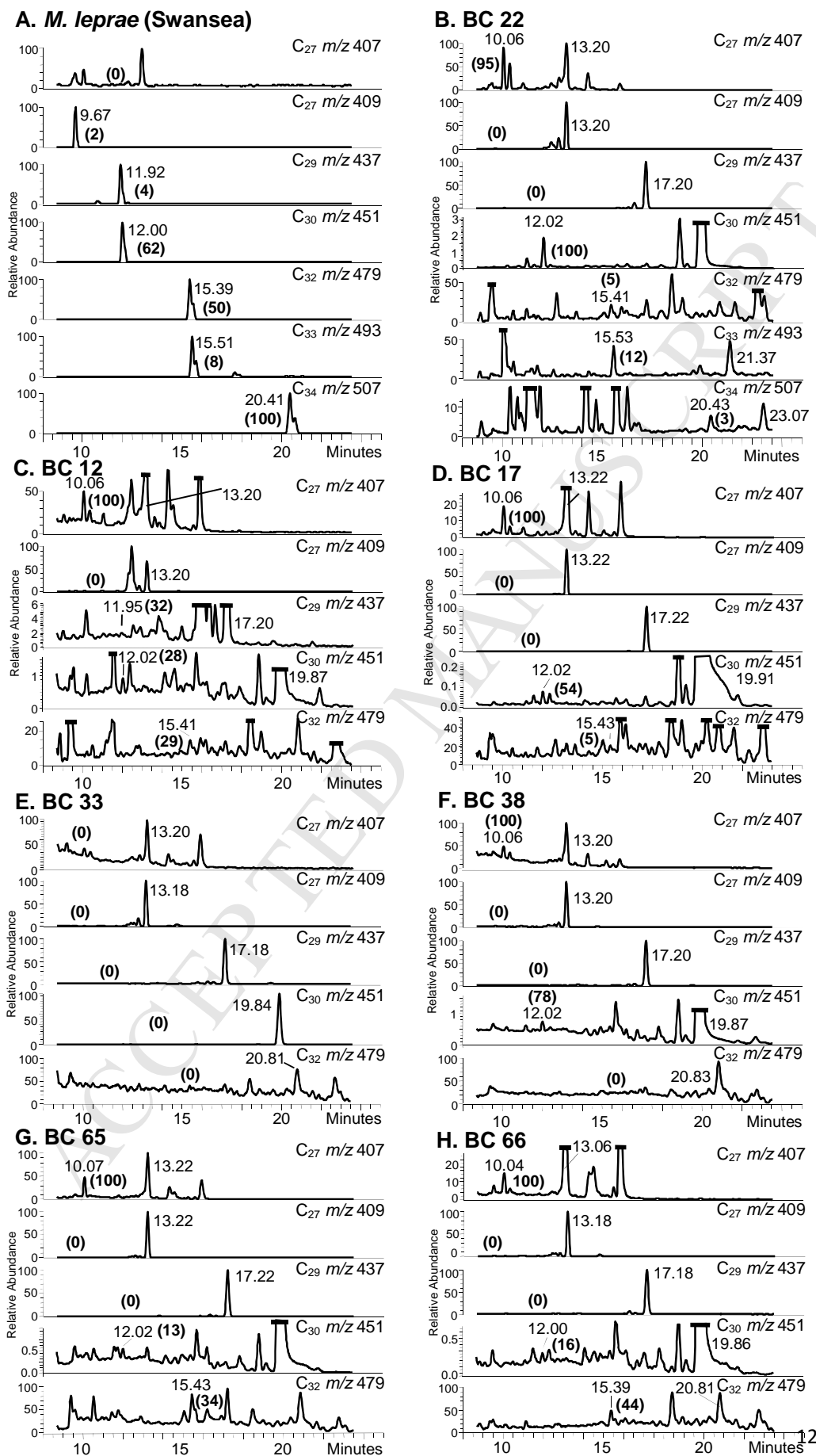

Legend to Figure S4

Selected ion monitoring (SIM) negative ion chemical ionisation (NI-CI) gas chromatography mass spectrometry (GC-MS) of pentafluorobenzyl esters (Swansea University). **A.** Standard *M. tuberculosis* (Strain C) (Swansea University); **B-H.** Samples extracted from graves (BC) 116, 134, 154, 188, 189, 212, 215, respectively. Intensities (**bold in brackets**) are normalised to the major component (**100**).

Figure S4



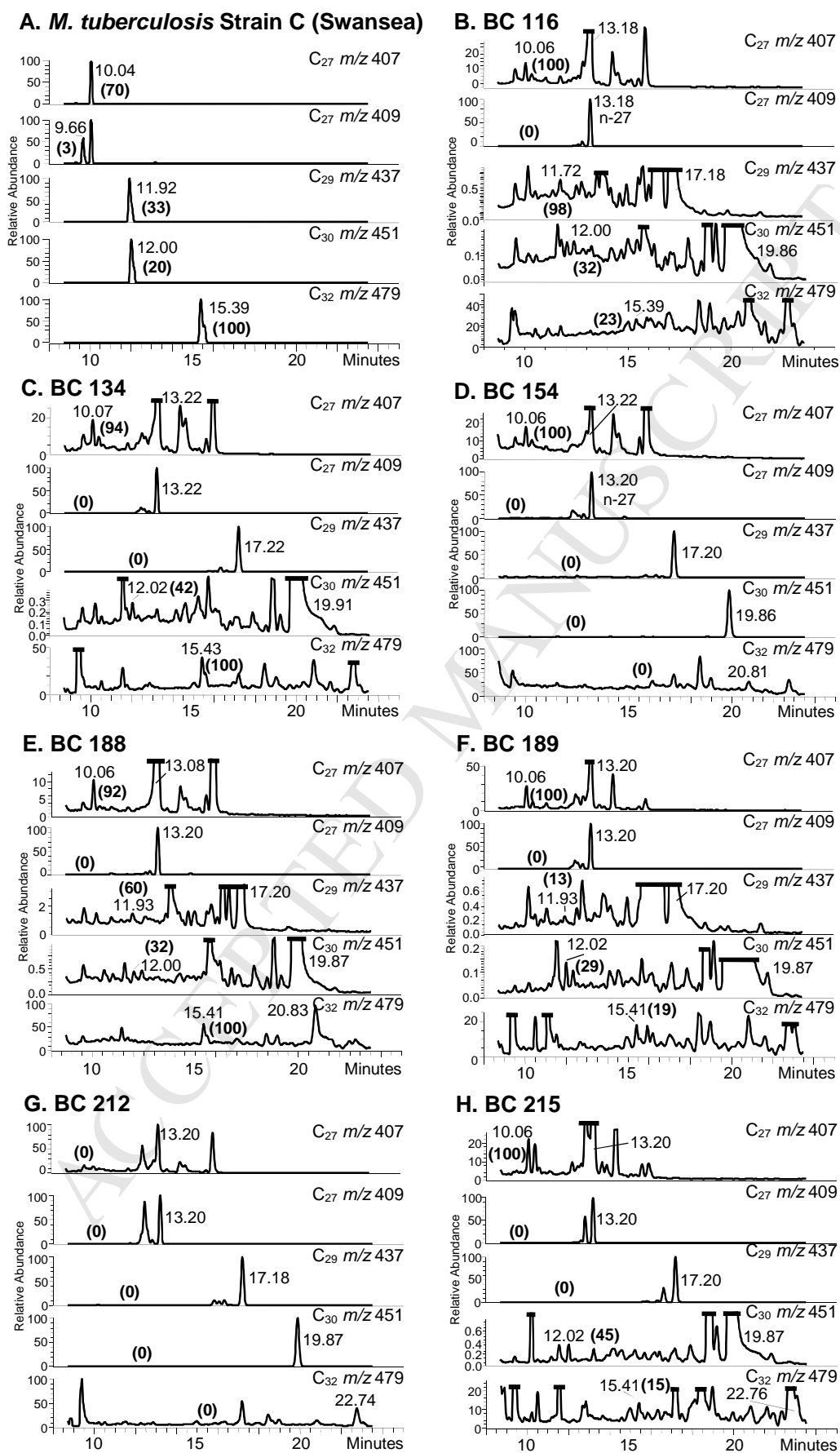

Legend to Figure S5

Selected ion monitoring (SIM) negative ion chemical ionisation (NI-CI) gas chromatography mass spectrometry (GC-MS) of pentafluorobenzyl esters (Bristol University). **A-F.** Samples extracted from graves (BC) 48, 86, 88, 90, 92, 233, respectively. Intensities (**bold in brackets**) are normalised to the major component (**100**).

Figure S5

