

## Astute clinician report

Robertson, Nic; Engelhardt, Karin R; Morgan, Neil V; Barge, Dawn; Cant, Andrew J; Hughes, Stephen M; Abinun, Mario; Xu, Yaobo; Koref, Mauro Santibanez; Arkwright, Peter D; Hambleton, Sophie

DOI:

[10.1007/s10875-015-0193-x](https://doi.org/10.1007/s10875-015-0193-x)

License:

Creative Commons: Attribution (CC BY)

*Document Version*

Publisher's PDF, also known as Version of record

*Citation for published version (Harvard):*

Robertson, N, Engelhardt, KR, Morgan, NV, Barge, D, Cant, AJ, Hughes, SM, Abinun, M, Xu, Y, Koref, MS, Arkwright, PD & Hambleton, S 2015, 'Astute clinician report: A novel 10 bp frameshift deletion in exon 2 of ICOS causes a combined immunodeficiency associated with an enteritis and hepatitis', *Journal of Clinical Immunology*, vol. 35, no. 7, pp. 598-603. <https://doi.org/10.1007/s10875-015-0193-x>

[Link to publication on Research at Birmingham portal](#)

### **Publisher Rights Statement:**

This article is distributed under the terms of the Creative Commons Attribution 4.0 International License (<http://creativecommons.org/licenses/by/4.0/>), which permits unrestricted use, distribution, and reproduction in any medium, provided you give appropriate credit to the original author(s) and the source, provide a link to the Creative Commons license, and indicate if changes were made.

### **General rights**

Unless a licence is specified above, all rights (including copyright and moral rights) in this document are retained by the authors and/or the copyright holders. The express permission of the copyright holder must be obtained for any use of this material other than for purposes permitted by law.

- Users may freely distribute the URL that is used to identify this publication.
- Users may download and/or print one copy of the publication from the University of Birmingham research portal for the purpose of private study or non-commercial research.
- User may use extracts from the document in line with the concept of 'fair dealing' under the Copyright, Designs and Patents Act 1988 (?)
- Users may not further distribute the material nor use it for the purposes of commercial gain.

Where a licence is displayed above, please note the terms and conditions of the licence govern your use of this document.

When citing, please reference the published version.

### **Take down policy**

While the University of Birmingham exercises care and attention in making items available there are rare occasions when an item has been uploaded in error or has been deemed to be commercially or otherwise sensitive.

If you believe that this is the case for this document, please contact [UBIRA@lists.bham.ac.uk](mailto:UBIRA@lists.bham.ac.uk) providing details and we will remove access to the work immediately and investigate.

# Astute Clinician Report: A Novel 10 bp Frameshift Deletion in Exon 2 of *ICOS* Causes a Combined Immunodeficiency Associated with an Enteritis and Hepatitis

Nic Robertson<sup>1,2</sup> · Karin R. Engelhardt<sup>1</sup> · Neil V. Morgan<sup>3</sup> · Dawn Barge<sup>4</sup> · Andrew J. Cant<sup>2</sup> · Stephen M. Hughes<sup>5</sup> · Mario Abinun<sup>2</sup> · Yaobo Xu<sup>6</sup> · Mauro Santibanez Koref<sup>6</sup> · Peter D. Arkwright<sup>5</sup> · Sophie Hambleton<sup>1,2</sup>

Received: 29 May 2015 / Accepted: 4 September 2015 / Published online: 23 September 2015  
© The Author(s) 2015. This article is published with open access at Springerlink.com

**Abstract** *ICOS* encodes the Inducible T-cell Co-Stimulator (ICOS). Deficiency of this receptor in humans causes a common variable immunodeficiency (CVID) characterised by an absence of class-switched memory B cells and hypogammaglobulinemia. Three pathogenic mutations in *ICOS* have been described to date in a total of 13 cases. Here we report a novel homozygous 10 base pair frameshift deletion in exon 2 discovered by whole exome sequencing of two siblings from a family of Pakistani origin. Both patients presented in early childhood with diarrhea, colitis and transaminitis and one showed defective handling of human herpesvirus 6. Activated patient CD3<sup>+</sup>CD4<sup>+</sup> T lymphocytes demonstrated a complete absence of ICOS expression and,

consistent with previous reports, we detected a reduction in circulating T follicular helper cells. Findings in this kindred emphasise the phenotypic variability of ICOS deficiency and, in particular, the variably impaired antiviral immunity that is a poorly understood facet of this rare disorder.

**Keywords** ICOS · primary immunodeficiency · common variable immunodeficiency · CVID

## Introduction

The Inducible T-cell Co-Stimulator (ICOS) is a receptor structurally related to CD28. ICOS is expressed by T cells following activation while its ligand (ICOS-L) is expressed on antigen presenting cells including B cells [1]. Co-stimulation through ICOS enhances many aspects of helper T cell function and is important in the generation of multiple lymphocyte subsets; currently its most clearly defined role in humans is in the differentiation of T follicular helper cells (Tfh) [2–4].

A homozygous 1815 base-pair deletion in the *ICOS*-encoding gene *ICOS* was reported in 2003 as the cause of adult-onset autosomal recessive common variable immunodeficiency in multiple patients from the Danube region [5]. Subsequently, two different pathogenic single base-pair frameshift deletions in exon 2 have been identified in homozygosity, the first in two siblings from Japan and the second, most recently, in two siblings from Kuwait [6, 7]. The phenotypic spectrum of ICOS deficiency has expanded as more patients are identified, with features varying from refractory diarrhea in early life to adult onset infection, autoimmunity and neoplasia [7–9].

We investigated two siblings who presented in early childhood with persistent pathogen-negative diarrhea and

**Electronic supplementary material** The online version of this article (doi:10.1007/s10875-015-0193-x) contains supplementary material, which is available to authorized users.

✉ Sophie Hambleton  
sophie.hambleton@ncl.ac.uk

<sup>1</sup> Primary Immunodeficiency Group, Institute of Cellular Medicine, Newcastle University, Newcastle upon Tyne NE2 4HH, UK

<sup>2</sup> Great North Children's Hospital, Newcastle upon Tyne Hospitals NHS Foundation Trust, Newcastle upon Tyne, UK

<sup>3</sup> Centre for Cardiovascular Sciences, School of Clinical and Experimental Medicine, University of Birmingham, Birmingham, UK

<sup>4</sup> Blood Sciences Flow Cytometry Laboratory, Newcastle upon Tyne Hospitals NHS Foundation Trust, Newcastle upon Tyne, UK

<sup>5</sup> Paediatric Immunology, Royal Manchester Children's Hospital, Manchester, UK

<sup>6</sup> Institute of Genetic Medicine, Newcastle University, Newcastle upon Tyne, UK

identified a novel homozygous 10 base-pair deletion in exon 2 of *ICOS*.

### Case Overview

The parents of the patients are from the same ethnic background and are not, to their knowledge, related (Fig. 1a).

From the age of 2 years, their second child (patient 1) suffered from chronic loose watery stools associated with abdominal pain, fever, lethargy and weight loss. She was referred to immunology services aged 3.5 years and was noted to have absent class-switched memory B-cells (CD19 + CD27 + IgD-), hypogammaglobulinemia and impaired vaccine responses (Table 1). She was commenced on immunoglobulin replacement therapy but diarrhea persisted and she developed

**Fig. 1** 10 base pair deletion in *ICOS* in two siblings. **a** Family tree. Diamonds represent healthy siblings whose gender is not disclosed to protect the family's privacy. **b** Sanger sequencing of family members. Arrow indicates the start of the deletion. **c** Alignment of patient sequence with a parental sequence reconstructed by Poly Peak Parser to show reference and pathogenic alleles [10]



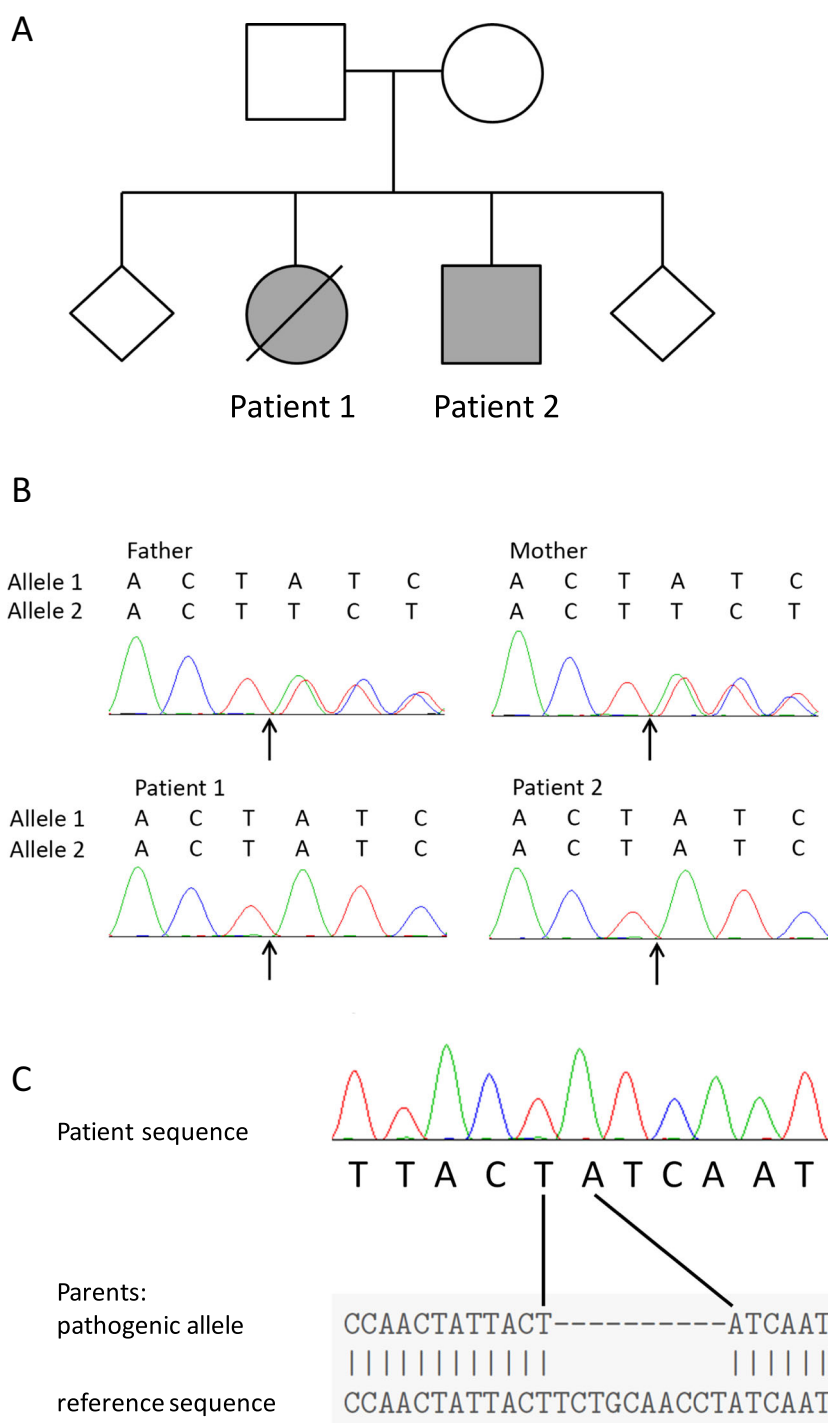

hepatomegaly associated with raised liver enzymes (alanine aminotransferase [ALT] of 2907 IU/L, normal range 10 to 40; gamma-glutamyl transferase [GGT] 152 IU/L, normal range 0–51). Stools were free of enteric pathogens with the exception of single samples positive for norovirus, adenovirus and *Cryptosporidium*.

Liver and gut biopsies showed mild chronic hepatitis and severe active chronic panenteritis, respectively. Samples from sigmoid colon, duodenum and liver were PCR positive for human herpesvirus 6 (HHV6). Treatment with intravenous ganciclovir and then oral valganciclovir together with nitazoxanide resulted in some improvement of the hepatitis: liver and duodenal samples became negative for HHV6 but sigmoid biopsy remained positive. However, the patient continued to have clinically severe colitis with persistent diarrhea and abdominal pain which limited her school attendance. By analogy with other combined immunodeficiencies we were concerned that this situation would only deteriorate over time. Following extensive discussion among the team and with family, it was therefore decided to attempt curative treatment with hematopoietic stem cell transplantation (HSCT). She received an unrelated 11/12 HLA matched transplant following reduced intensity conditioning. Unfortunately she developed capillary leak syndrome on day 5 with respiratory distress followed by toxic epidermal necrolysis and died from these complications.

The younger brother of the proband (patient 2) presented similarly at age two years with an episode of diarrhea. Investigations again revealed low immunoglobulins, absent class-switched memory B-cells and raised liver enzymes (Table 1 and data not shown). PCR analyses of blood for CMV, EBV, HHV6 and adenovirus were negative. The family have so far refused immunoglobulin replacement therapy; the patient is 7 years old and currently remains well.

## Investigations

We explored the hypothesis that the affected siblings had an autosomal recessive disorder caused by homozygosity for a mutation derived from a shared parental ancestor. DNA from both children was submitted for whole exome sequencing and analysed in conjunction with homozygosity mapping data (full methods in supplemental file). Filtering out common variants left a homozygous 10 base-pair deletion in *ICOS* as the only plausible candidate disease-causing variant in the linkage regions. Sanger sequencing confirmed segregation in keeping with autosomal recessive inheritance: both parents possessed one wild-type allele and one allele carrying the deletion (c.321\_330del; Fig. 1b and c), while both affected children were homozygous for the deletion. The deletion leads to a

**Table 1** Immunological parameters from ICOS deficient patients

Parameter	Patient 1	Patient 2	Reference range [11–14]
Neutrophils	$4.7 \times 10^9/L$	$5.82 \times 10^9/L$	$1.5\text{--}8 \times 10^9/L$
Lymphocytes	$2.9 \times 10^9/L$	$5.3 \times 10^9/L$	$1.7\text{--}6.9 \times 10^9/L$
CD3+	2352 cells/ $\mu$ l	2856 cells/ $\mu$ l	900–4500 cells/ $\mu$ l
CD4+	1748 cells/ $\mu$ l	1877 cells/ $\mu$ l	500–2400 cells/ $\mu$ l
CD8+	469 cells/ $\mu$ l	879 cells/ $\mu$ l	300–1600 cells/ $\mu$ l
CD19+	1607 cells/ $\mu$ l	2824 cells/ $\mu$ l	200–2100 cells/ $\mu$ l
CD19 + CD27-IgD+ (naïve B Cell)	86 %	97 %	83.4–90.1 %
CD19 + CD27 + IgD+ (memory B cell)	2 %	3 %	4.2–6.9 %
CD19 + CD27 + IgD- (class switched B Cell)	<1 %	0 %	1.5–4.1 %
CD4-CD45RA + CD27- (effector CD8+)	0 cells/ $\mu$ l	86 cells/ $\mu$ l	
CD4-CD45RA + CD27+ (naïve CD8+)	353 cells/ $\mu$ l	742 cells/ $\mu$ l	
CD4 + CD45RA + CD27+ (naïve CD4+)	706 cells/ $\mu$ l	799 cells/ $\mu$ l	
Activated T cells (HLA-DR+)	5 %	7 %	
IgM	0.17 g/L	0.32 g/L	0.48–1.68 g/L
IgG	2.07 g/L	1.5 g/L	4.24–10.51 g/L
IgA	0.43 g/L	0.29 g/L	0.14–1.23 g/L
Tetanus	non-protective	non-protective	
Hib	0.36 $\mu$ g/ml	0.02 $\mu$ g/ml	0.22–42.8 $\mu$ g/ml
Pneumococcal serotypes: protective responses	0/12 serotypes	2/12 serotypes	
Measles IgG	Not done	Positive	
Mumps IgG	Not done	Positive	
Rubella IgG	Not done	Negative	

frameshift and a premature stop after 10 codons in the new reading frame (p.F108YfsX118).

To confirm ICOS deficiency at protein level, cryopreserved frozen aliquots of peripheral blood mononuclear cells from patient 2 were analyzed by flow cytometry after stimulation with PHA. This demonstrated complete absence of ICOS expression (Fig. 2a) despite upregulation of the T-cell activation marker CD69 (Fig. 2b). Unfortunately no cryopreserved material for this assay was available from patient 1.

Previous reports have concluded that there is an association between ICOS deficiency and a reduction in the circulating pool of Tfh, as represented by the CXCR5<sup>hi</sup> proportion of the memory (CD4RA<sup>lo</sup>) peripheral CD4<sup>+</sup> T cell population [7, 15]. Defective Tfh generation would be consistent with the histopathological finding of aberrant germinal centres in ICOS deficient patients [9, 16]. In contrast to all controls tested, patient 2 had no discrete population of CD4RA<sup>lo</sup>CXCR5<sup>hi</sup>CD4<sup>+</sup> T cells, and the overall proportion of CD4<sup>+</sup> lying in this region was lower than the normal range



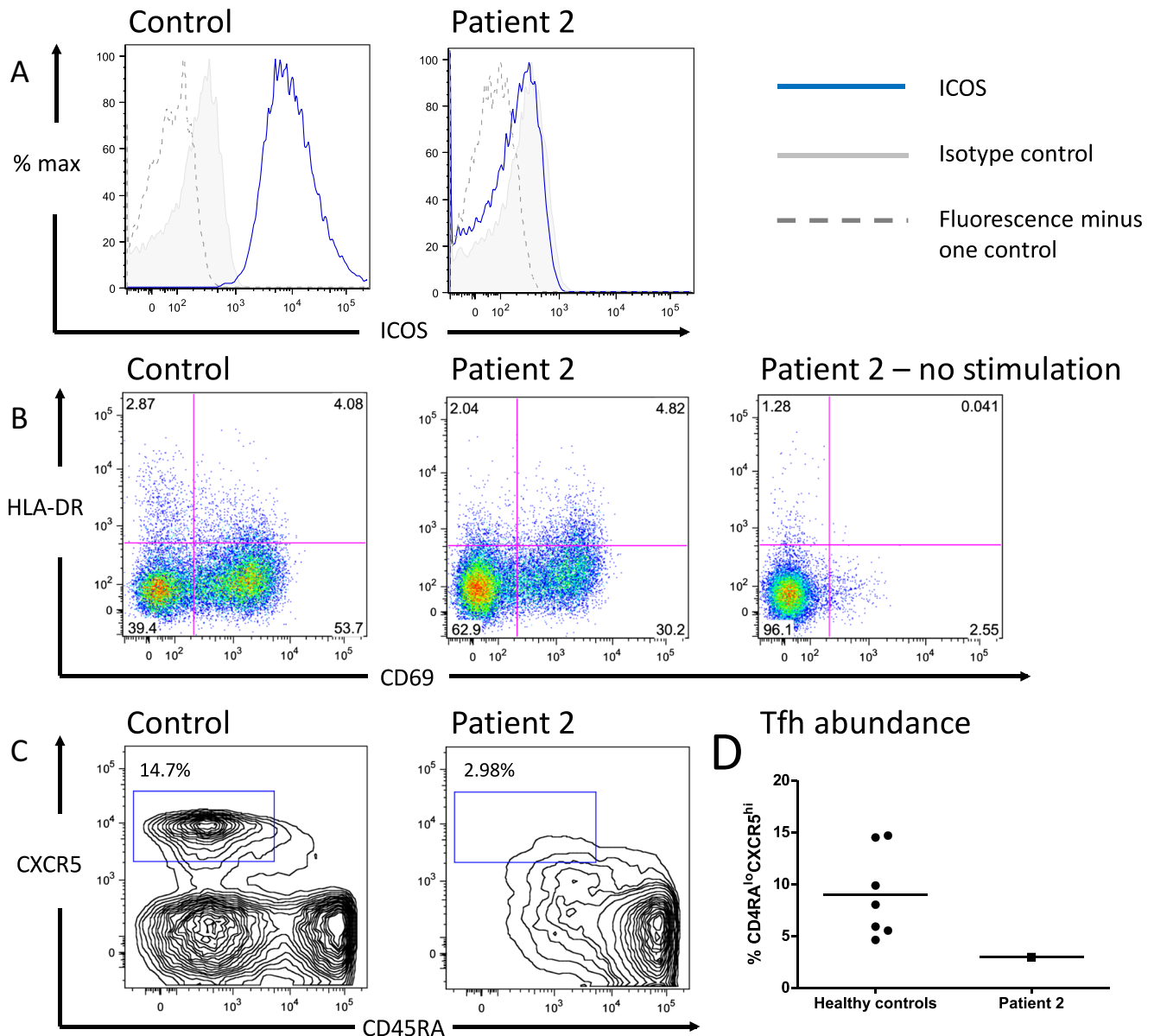

**Fig. 2** Frameshift deletion in *ICOS* causes failure of ICOS expression on activated T cells and reduced Tfh. **a** ICOS expression on control and patient cells. Peripheral blood mononuclear cells (PBMCs) were stimulated with PHA for 18 h before staining. Plots are gated on live CD3<sup>+</sup>CD4<sup>+</sup> lymphocytes. **b** ICOS deficiency does not impair T cell activation as assessed by CD69 expression. Cells were treated and

gated as in (A). **c** Reduction in circulating Tfh in ICOS deficient patient. Healthy control or patient PBMCs were stained for the Tfh markers CXCR5 and CD45RA. Plots are gated on live CD3<sup>+</sup>CD4<sup>+</sup> lymphocytes. **d** Quantification of experiment shown in C showing multiple healthy controls. Line indicates mean value



(2.98 % of CD4<sup>+</sup> cells compared to an average of 9.02 % in controls, range 4.62–14.70 %; Fig. 2d). Patient 2 had a relatively low total proportion of CD45RA<sup>+</sup> helper memory T cells at 22.4 % of the total CD3<sup>+</sup>CD4<sup>+</sup> lymphocyte population. However, this figure lies within the normal range both from our adult controls (where the figure was 18.7–68.1 %), and a previously reported reference range for the patient's age group (approximately 15–65 %) [17].

## Discussion

This report clearly demonstrates that ICOS-deficiency can be associated with clinical features of cellular as well as humoral immunodeficiency. The most common presentation in previous cases was pneumonia, which could be mechanistically explained by defective antibody production [9]. In contrast, features described here and in the recently reported Kuwaiti siblings suggest a broader disorder of T cell function: patient 1 demonstrated defective handling of HHV6 and possibly also of *Cryptosporidium*, while the Kuwaiti patients suffered from *Pneumocystis jirovecii* pneumonia (PJP) and cytomegalovirus viremia [7]. Thus the clinical features of ICOS deficiency parallel those of another T-B cell costimulatory defect, CD40 ligand deficiency, in which patients not only show hypogammaglobulinemia but also evidence of an accompanying T-cell immunodeficiency, commonly in the form of *Pneumocystis* or *Cryptosporidium* infections [18].

Although a less prominent feature, earlier reports of ICOS deficiency also included evidence of impaired viral immunity. Patients from the Danube cohort have been reported to experience recurrent HSV infection and one individual developed HPV-driven vulval carcinoma, while one of the Japanese siblings is described as having prolonged viral infections in infancy [6, 9]. The mechanism behind this dysfunction is not entirely clear but may be related to defective cytokine secretion [1]. One factor in the milder course of our patient 2 to date may relate to age of exposure to microbial pathogens: age at presentation varies widely in both ICOS and CD40 ligand deficiency, but CD40 ligand deficiency appears to be more consistently apparent in childhood [9, 18].

Patient 2 lacked a discrete Tfh population, but the size of this compartment varied markedly in healthy controls. This finding is consistent with data from the Danube cohort where average Tfh proportions were markedly lower in the patient group compared to controls, but outliers from the two groups had overlapping values [15]. This suggests that the putative Tfh defect in ICOS deficiency may be qualitative as much as quantitative; another intriguing possibility is that the size of the Tfh population could correlate with the severity of the phenotype, as has recently been reported in CD40L deficiency [19].

ICOS deficiency should be considered as part of the differential diagnosis in patients with antibody deficiency or

combined immunodeficiency. An early clue is the complete lack of class switched memory B cells, which is a consistent feature of the disorder. In the absence of another molecular diagnosis we suggest that such patients should undergo an assay in which CD4<sup>+</sup> T cells are activated before being evaluated for expression of ICOS and activation markers including CD69 and CD25 or HLA-DR. Inclusion of these markers is important because there is a danger that non-damaging variants in *ICOS* could be incorrectly designated as pathogenic if T cell activation is defective for another reason, resulting in a failure of ICOS induction. Evaluation of Tfh numbers might also contribute diagnostically although, as we show, these may overlap normal values.

Haematopoietic stem cell transplantation offers patients with ICOS deficiency a chance of cure should their disease be clinically severe. Although transplantation was sadly unsuccessful in our patient, one of the Kuwaiti siblings reported by Chou et al. was successfully transplanted with improvement in his colitis [7]. By analogy with other combined immunodeficiencies, earlier transplant is likely to be less hazardous for the patient than a later procedure, when complications have accumulated. Conservative management of patients who decline or are unsuitable for transplantation remains a difficult challenge, but we suggest a combination of immunoglobulin replacement, antimicrobial (including PJP) prophylaxis and judicious antiviral therapy.

**Acknowledgments** We would like to thank David McDonald (Newcastle University Flow Cytometry Core Facility) and Angela Grainger for providing valuable technical support, and Amy Anderson for kindly providing frozen control samples. We are grateful for scientific and technical advice from Stuart Tangye. Sophie Hambleton's lab is supported by the Sir Jules Thorn Charitable Trust. Nic Robertson is a National Institute for Health Research (NIHR) Academic Clinical Fellow in paediatrics.

**Ethical Approval** Informed consent was obtained from all individual participants included in the study: parental consent was obtained for all children. All procedures were in accordance with the ethical standards of the National Research Ethics Service and with the 1964 Helsinki declaration.

**Open Access** This article is distributed under the terms of the Creative Commons Attribution 4.0 International License (<http://creativecommons.org/licenses/by/4.0/>), which permits unrestricted use, distribution, and reproduction in any medium, provided you give appropriate credit to the original author(s) and the source, provide a link to the Creative Commons license, and indicate if changes were made.

## References

1. Simpson TR, Quezada SA, Allison JP. Regulation of CD4 T cell activation and effector function by inducible costimulator (ICOS). *Curr Opin Immunol*. 2010;22:326–32.

2. Liu X, Nurieva RI, Dong C. Transcriptional regulation of follicular T-helper (T<sub>fh</sub>) cells. *Immunol Rev.* 2013;252:139–45.
3. Zheng J, Chan P-L, Liu Y, Qin G, Xiang Z, et al. (2013) ICOS regulates the generation and function of human CD4<sup>+</sup> treg in a CTLA-4 dependent manner. *PLoS One* 8: e82203.
4. Paulos CM, Carpenito C, Plesa G, Suhoski MM, Varela-Rohena A, et al. (2010) The Inducible Costimulator (ICOS) Is Critical for the Development of Human TH17 Cells. *Sci Transl Med* 2: 55ra78–55ra78.
5. Grimbacher B, Hutloff A, Schlesier M, Glocker E, Warnatz K, et al. Homozygous loss of ICOS is associated with adult-onset common variable immunodeficiency. *Nat Immunol.* 2003;4:261–8.
6. Takahashi N, Matsumoto K, Saito H, Nanki T, Miyasaka N, et al. Impaired CD4 and CD8 effector function and decreased memory T cell populations in ICOS-deficient patients. *J Immunol.* 2009;182: 5515–27.
7. Chou J, Massaad MJ, Cangemi B, Bainter W, Platt C, et al. (2015) A novel mutation in ICOS presenting as hypogammaglobulinemia with susceptibility to opportunistic pathogens. *J Allergy Clin Immunol.* 2015;136:794–97.
8. Yong PFK, Thaventhiran JED, Grimbacher B (2011) “A rose is a rose is a rose,” but CVID is Not CVID common variable immune deficiency (CVID), what do we know in 2011? *Adv Immunol* 111: 47–107.
9. Warnatz K, Bossaller L, Salzer U, Skrabl-Baumgartner A, Schwinger W, et al. Human ICOS deficiency abrogates the germinal center reaction and provides a monogenic model for common variable immunodeficiency. *Blood.* 2006;107:3045–52.
10. Hill JT, Demarest BL, Bisgrove BW, Su Y-C, Smith M, et al. Poly peak parser: method and software for identification of unknown indels using sanger sequencing of polymerase chain reaction products. *Dev Dyn.* 2014;243:1632–6.
11. Comans-Bitter WM, de Groot R, van den Beemd R, Neijens HJ, Hop WC, et al. Immunophenotyping of blood lymphocytes in childhood. Reference Values for Lymphocyte Subpopulations *J Pediatr.* 1997;130:388–93.
12. Morbach H, Eichhorn EM, Liese JG, Girschick HJ. Reference values for B cell subpopulations from infancy to adulthood. *Clin Exp Immunol.* 2010;162:271–9.
13. Schauer U, Stemberg F, Rieger CH, Büttner W, Borte M, et al. Levels of antibodies specific to tetanus toxoid, haemophilus influenzae type b, and pneumococcal capsular polysaccharide in healthy children and adults. *Clin Diagn Lab Immunol.* 2003;10: 202–7.
14. Jolliff CR, Cost KM, Stivins PC, Grossman PP, Nolte CR, et al. Reference intervals for serum IgG, IgA, IgM, C3, and C4 as determined by rate nephelometry. *Clin Chem.* 1982;28:126–8.
15. Bossaller L, Burger J, Draeger R, Grimbacher B, Knoth R, et al. ICOS deficiency is associated with a severe reduction of CXCR5 + CD4 germinal center Th cells. *J Immunol.* 2006;177:4927–32.
16. Tangye SG, Ma CS, Brink R, Deenick EK. The good, the bad and the ugly - TFH cells in human health and disease. *Nat Rev Immunol.* 2013;13:412–26.
17. Schatorjé EJ, Gemen EF, Driessen GJ, Leuvenink J, van Hout RW, de Vries E. Paediatric reference values for the peripheral T cell compartment. *Scand J Immunol.* 2012;75:436–44.
18. Winkelstein JA, Marino MC, Ochs H, Fuleihan R, Scholl PR, et al. The X-linked hyper-IgM syndrome: clinical and immunologic features of 79 patients. *Medicine.* 2003;82:373–84.
19. Ma CS, Wong N, Roa G, Avery DT, Torpy J, et al. Monogenic mutations differentially impact the quantity and quality of T follicular helper cells in human primary immunodeficiencies. *J Allergy Clin Immunol.* 2015. doi:10.1016/j.jaci.2015.05.036.