

## Single-gene association between GATA-2 and autoimmune hepatitis

Webb, Gwilym; Chen, Yung-Yi; Li, Ka-Kit; Neil, Desley; Oo, Ye Htun; Richter, Alex; Bigley, Venetia; Collin, Matthew; Adams, David H; Hirschfield, Gideon M

DOI:

[10.1016/j.jhep.2016.01.017](https://doi.org/10.1016/j.jhep.2016.01.017)

License:

Creative Commons: Attribution (CC BY)

*Document Version*

Publisher's PDF, also known as Version of record

*Citation for published version (Harvard):*

Webb, G, Chen, Y-Y, Li, K-K, Neil, D, Oo, YH, Richter, A, Bigley, V, Collin, M, Adams, DH & Hirschfield, GM 2016, 'Single-gene association between GATA-2 and autoimmune hepatitis: a novel genetic insight highlighting immunologic pathways to disease', *Journal of Hepatology*, vol. 64, no. 5, pp. 1190–1193.  
<https://doi.org/10.1016/j.jhep.2016.01.017>

[Link to publication on Research at Birmingham portal](#)

### General rights

Unless a licence is specified above, all rights (including copyright and moral rights) in this document are retained by the authors and/or the copyright holders. The express permission of the copyright holder must be obtained for any use of this material other than for purposes permitted by law.

- Users may freely distribute the URL that is used to identify this publication.
- Users may download and/or print one copy of the publication from the University of Birmingham research portal for the purpose of private study or non-commercial research.
- User may use extracts from the document in line with the concept of 'fair dealing' under the Copyright, Designs and Patents Act 1988 (?)
- Users may not further distribute the material nor use it for the purposes of commercial gain.

Where a licence is displayed above, please note the terms and conditions of the licence govern your use of this document.

When citing, please reference the published version.

### Take down policy

While the University of Birmingham exercises care and attention in making items available there are rare occasions when an item has been uploaded in error or has been deemed to be commercially or otherwise sensitive.

If you believe that this is the case for this document, please contact [UBIRA@lists.bham.ac.uk](mailto:UBIRA@lists.bham.ac.uk) providing details and we will remove access to the work immediately and investigate.

# Single-gene association between *GATA-2* and autoimmune hepatitis: A novel genetic insight highlighting immunologic pathways to disease

Gwilym Webb<sup>1</sup>, Yung-Yi Chen<sup>1</sup>, Ka-Kit Li<sup>1</sup>, Desley Neil<sup>2</sup>, Ye Htun Oo<sup>1</sup>, Alex Richter<sup>3</sup>, Venetia Bigley<sup>4</sup>, Matthew Collin<sup>4</sup>, David H. Adams<sup>1</sup>, Gideon M. Hirschfield<sup>1,\*</sup>

<sup>1</sup>Centre for Liver Research, University of Birmingham and NIHR Birmingham Liver Biomedical Research Unit, Birmingham, UK;

<sup>2</sup>Department of Pathology, Queen Elizabeth Hospital, Birmingham, UK; <sup>3</sup>Department of Immunology, Queen Elizabeth Hospital, Birmingham, UK; <sup>4</sup>Institute of Cellular Medicine, Newcastle University, Newcastle, UK

## Abstract

**Background & Aims:** Autoimmune hepatitis (AIH), an immune-mediated liver disease, originates as a consequence of interacting genetic and environmental risk factors. Treatment remains non-specific and prone to side effects. Deficiencies in regulatory T cell (Treg) function are hypothesized to contribute to the pathogenesis of AIH.

**Methods:** We describe an adult patient who presented with AIH in the context of monocytopenia. The patient was characterized by *GATA2* gene sequencing, flow cytometry of peripheral blood for leucocyte subsets, ELISA for serum Flt-3 ligand, and immunohistochemistry of liver biopsy tissue.

**Results:** Sequencing confirmed a *GATA2* mutation. Peripheral Treg were absent in the context of a preserved total T cell count. Immunostaining for the Treg transcription factor FOXP3 was reduced in liver tissue as compared to a control AIH specimen. There were marked deficiencies in multiple antigen-presenting cell subsets and Flt-3 ligand was elevated. These findings are consistent with previous reports of *GATA2* dysfunction.

**Conclusions:** The association of a *GATA2* mutation with AIH is previously unrecognized. *GATA2* encodes a hematopoietic cell transcription factor, and mutations may manifest as monocytopenia, dendritic and B cell deficiencies, myelodysplasia, and immunodeficiency. Tregs may be depleted as in this case. Our findings provide support for the role of Tregs in AIH, complement reports of other deficiencies in T cell regulation causing AIH-like syndromes, and support the rationale of attempting to modulate the Treg axis for the therapeutic benefit of AIH patients.

© 2016 European Association for the Study of the Liver. Published by Elsevier B.V. All rights reserved.

## Introduction

Autoimmune hepatitis (AIH) is an immune-mediated liver disease with environmental and genetic risk factors. Deficits in immunoregulation, most notably regulatory T cell (Treg) function, are associated with etiopathogenesis [1].

HLA associations with AIH represent the strongest genetic risk factors, implying specific immune presentation of triggering antigens [2]. Rare Mendelian genetic variation is additionally mechanistically informative, with strong association between AIH and recessive mutations in the autoimmune regulator gene, *AIRE* [3]. Such mutations prevent the thymic medulla presenting tissue-restricted antigens to developing T cells, impairing both negative selection of autoreactive cells and generation of self-specific Tregs. Furthermore, murine immune-mediated hepatitis can be generated by medullary thymic epithelial cell depletion through deletion of *TRAF6* and Treg deficiency causes periportal inflammation [4,5].

We report and characterize AIH associated with a mutation in *GATA2*, a novel observation with mechanistic and therapeutic insights.

## Patient

Our patient, of European Caucasian ancestry and without family history of note, presented at age 27, but gave a history of lymphedema, possible porphyria cutanea tarda, and intermittent superficial skin infections as a teenager. Aged 21 she developed trilineage cytopenias including monocytopenia initially diagnosed as myelodysplastic syndrome (MDS). Bone marrow aspiration revealed absolute loss of multi-lymphoid and granulocyte-macrophage progenitors in a hypocellular marrow. She developed an erythrocyte transfusion requirement and her infections became more frequent.

Aged 27, she developed elevated liver biochemistry consistent with hepatitis, which resolved spontaneously. Aged 28, whilst free of medical immunosuppression, she developed hepatitis with ascites. Ultrasound and magnetic resonance cholangiopancreatography showed hepatosplenomegaly and showed no evidence of biliary disease. Total IgG was elevated peaking at

**Keywords:** Regulatory T cell; Pathogenesis; Immune-mediated liver disease.

Received 13 August 2015; received in revised form 15 January 2016; accepted 19 January 2016

\* Corresponding author. Address: Centre for Liver Research, Institute of Immunology and Immunotherapy, Wolfson Drive, University of Birmingham, Birmingham B15 2TT, UK.

E-mail address: [g.hirschfield@bham.ac.uk](mailto:g.hirschfield@bham.ac.uk) (G.M. Hirschfield).



ELSEVIER

41.05 g/L, polyclonal and predominantly IgG1. Anti-nuclear antibodies were positive at 1:100 in a speckled pattern; other autoantibodies including anti-mitochondrial antibody were negative (Supplementary Tables 1 and 2). Liver biopsy revealed plasma cells and interface hepatitis consistent with AIH (Fig. 1). There was mild macrovesicular steatosis, moderate iron deposition consistent with previous repeated transfusions and moderate fibrosis; staining suggestive of alternate etiologies was negative, including specific staining for Epstein-Barr virus (EBV; Supplementary materials). An EBV viral load of  $10^4$ – $10^5$  copies/ml was present throughout; no other viral factors were identified including negative PCR for hepatitis B, C, E and cytomegalovirus. Human leukocyte antigen (HLA) genotyping revealed non-AIH risk alleles: *HLA-DPB1\*03:01* and *HLA-DPB1\*10:01* (Supplementary Table 3). Functional antibody testing confirmed preserved ability to generate antigen-specific responses (Supplementary Table 4).

Corticosteroids were commenced as prednisolone 40 mg/day, and her ascites and liver biochemistry tests resolved. Shortly afterwards, she developed JC/polyoma virus-positive progressive multifocal leukoencephalopathy (PML). Corticosteroids were discontinued, PML treatment commenced, and she regained the ability to walk. On discontinuing corticosteroids, her liver biochemistry again deteriorated. Over subsequent years she received variable corticosteroid-tacrolimus immunosuppression without recurrence of PML but with varying elevations in transaminases.

Repeat liver biopsy at the age of 32 showed similar features with progressing fibrosis. She later developed human papilloma virus-associated vulval carcinoma, which was treated with radiotherapy. At this point investigations were initiated for suspected *GATA2* mutation.

After investigations confirmed *GATA2* mutation, hematopoietic stem cell transplantation was performed. The allograft was unsuccessful and the patient ultimately died from complications of vulval carcinoma.

## Results

DNA sequencing revealed a coding 1081C>T R361C abnormality in exon 7 of *GATA2*. Serum Fms-like tyrosine kinase 3 ligand (Flt-3L) was markedly elevated at 1267.2 pg/ml (normal 48.3–173.8 pg/ml); sequencing for Flt-3 receptor mutations was negative. Flow cytometry demonstrated marked reductions in numbers of dendritic cells, monocytes, B and natural killer (NK) cells in keeping with 'DCML deficiency' [6] (Table 1). There was a maintained T cell population but near absence of FOXP3+ Treg (Fig. 2; Supplementary Fig. 1). Sparse FOXP3+ cells were seen in the hepatic inflammatory infiltrate and fewer than when compared to control AIH, or prior reports (Fig. 1) [7]. *In situ* hybridization staining was negative for EBV (Supplementary Fig. 2).

The calculated AIH score according to the International autoimmune hepatitis group revised diagnostic scoring system was 21 with a score >17 suggesting definite AIH (Table 2).

## Discussion

Specific therapy in AIH is limited by our understanding of disease etiopathogenesis. Here we demonstrate the association of a missense mutation in *GATA2*, a hematopoietic transcription factor,



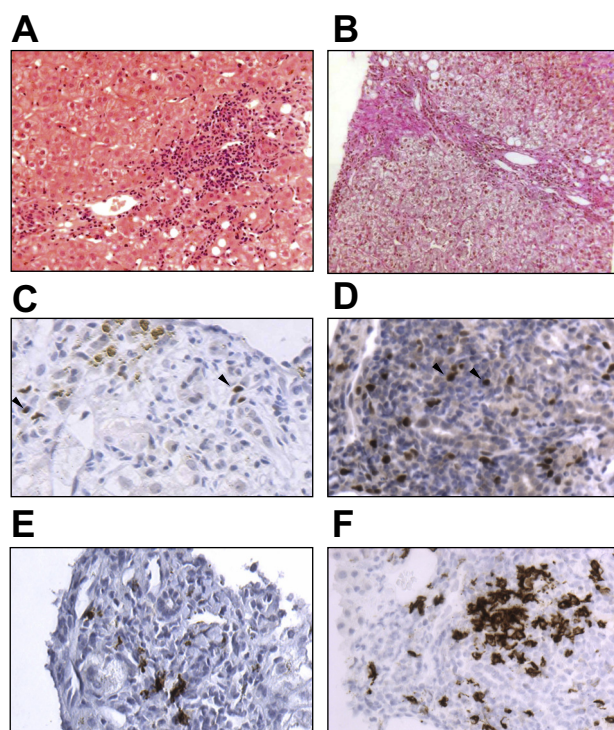

**Fig. 1. Liver histopathology.** (A) Transjugular liver biopsy sample demonstrating dense lymphocytic infiltrate with interface hepatitis consistent with AIH (haematoxylin and eosin; 20 $\times$ ). (B) Fibrosis bridging between portal areas (Van Gieson; 20 $\times$ ). (C and D) Cells positive for the Treg transcription factor FOXP3 were scant in the inflammatory infiltrate of patient liver (C), but more frequent in a control AIH sample (D) (both 32 $\times$ ; example positive staining denoted by arrowheads). (E and F) CD20-positive B cells were present in patient liver biopsy specimen (E) in contrast to peripheral blood but at a reduced frequency to a control AIH sample (F; 32 $\times$ ). (This figure appears in colour on the web.)

**Table 1. Leucocyte subtypes.**

Parameter	Normal range	This patient
Leucocyte subtypes ( $\times 10^4$ /ml)		
T cells	91.9–201.9	343.3
CD4+ T cells	30–140	80
CD8+ T cells	20–90	130
B cells	3.3–28.9	0.6
NK cells	7.9–52.5	0.05
Antigen presenting cells ( $\times 10^4$ /ml)		
CD14+ monocytes	31.5–59.7	7.2
CD16+ monocytes	2.1–8.2	0.18
CD1c+ dendritic cells	0.7–2.0	0.006
CD141+ dendritic cells	0.05–0.19	0.000
Plasmacytoid dendritic cells	0.8–2.2	0.003
CD34+ progenitors	0.1–0.5	0.46

with classical AIH and systemic Treg deficiency. This new molecular insight in AIH supports the relevance of developing novel therapies focused on reconstituting regulatory balance.

*GATA2* dysfunction may present in the first two decades with lymphedema, deafness and myelodysplasia (Emberger syndrome), or acute myeloid leukemia without preceding immunodeficiency [8]. Presentation may also be with non-tuberculous mycobacterial infections and monocytopenia, DCML deficiency

## Case Report



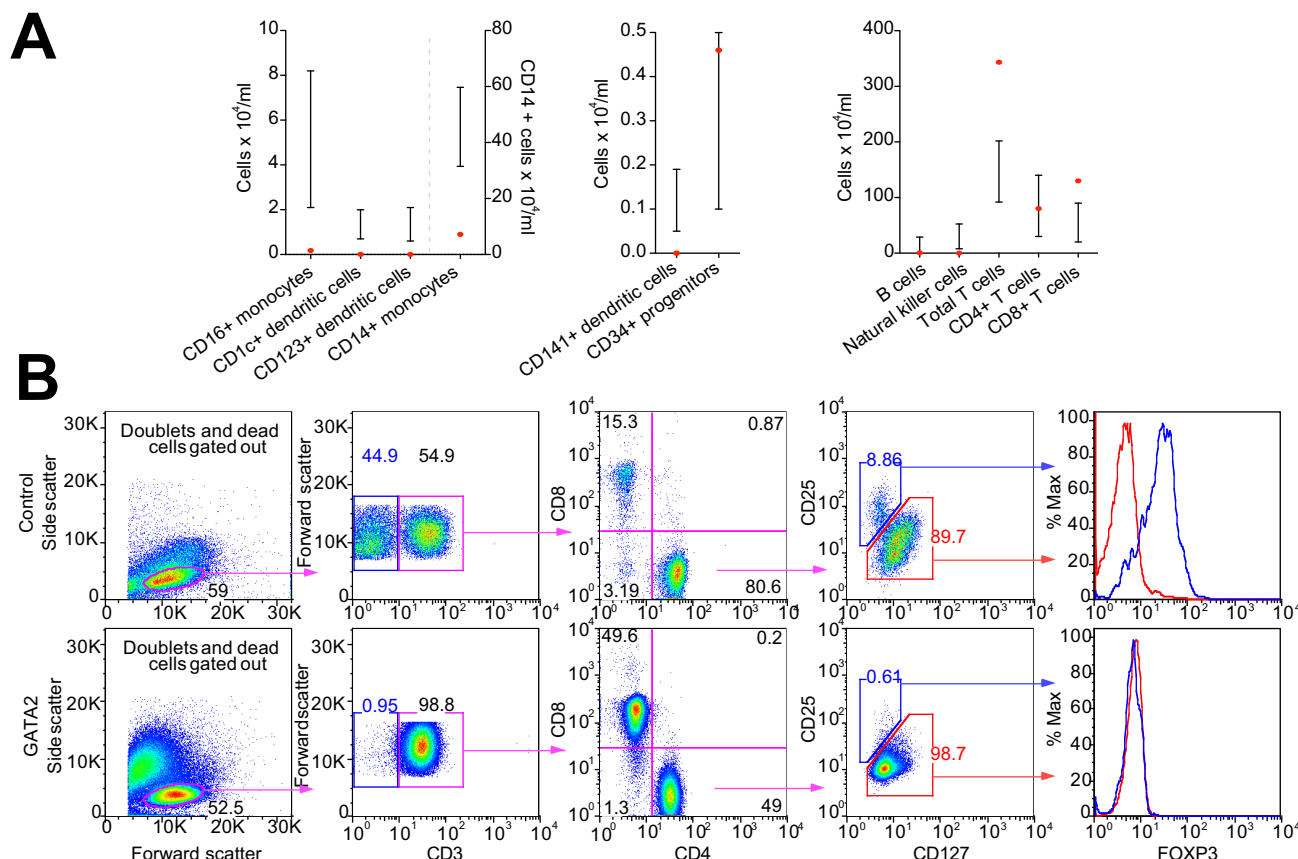

**Fig. 2. Immunophenotyping by flow cytometry.** (A) Flow cytometric analysis of peripheral blood demonstrated antigen-presenting cell deficiencies and leukocytopenias in multiple subsets with preserved total T cells. (B) Analysis of T cell populations revealed minimal CD25<sup>low</sup>CD127<sup>hi</sup> cells and no evidence of expression of the transcription factor FOXP3 in a patient sample. This confirmed a marked deficiency in Treg. Approximately 8% of peripheral CD4<sup>+</sup> T cells were CD25<sup>low</sup>CD127<sup>hi</sup>FOXP3<sup>+</sup>Treg in a control sample. The absence of CD3-negative cells (blue gate, second panel) highlights B- and NK-cell deficiency. CD4:CD8 ratio was altered from the CD4-predominance seen in normality to equality, as reported in GATA2 dysfunction. (This figure appears in colour on the web.)

or familial MDS/acute myeloid leukemia [9,10]. Related carriers may remain healthy for decades. The cause of the variable age of onset may be unidentified environmental exposures or additional genetic risk, for example *AXL1* mutation [5]. Most individuals with GATA2 dysfunction develop MDS; elevated serum Flt-3 ligand is almost universal [11]. Monocytopenia is a vital clue to this rare diagnosis; chronic neutropenia and NK deficiency may also be suggestive [9]. This is the first characterization of associated AIH, but autoimmune phenomena including arthritis and hypothyroidism are recognized [11].

Several features support the diagnosis of AIH: plasma cells and interface hepatitis on liver biopsy, steroid responsiveness with relapse on withdrawal, the presence of anti-nuclear antibody and elevated serum IgG. IgG is usually normal in GATA2 dysfunction, despite the near absence of peripheral B cells [5]. In our case, B cells were present in the hepatic inflammatory infiltrate but not peripherally, suggesting local induction. The differential diagnosis of EBV-driven hepatitis was made unlikely by steroid responsiveness, stable viremia and negative *in situ* hybridization assay. We note that EBV viremia was reported amongst 11% of one cohort of patients with monoMAC but hepatitis was not reported [8].

The increase in absolute and relative numbers of CD8 T cells in the peripheral blood of this patient is of interest. CD8 cells have

been implicated in the pathogenesis of AIH: they are present in the inflammatory infiltrate, cells isolated from those with active disease may be resistant to regulation be more resistant than usual to regulation by Treg [1]. In addition, several animal models of AIH demonstrate increases in both peripheral and hepatic CD8 + T cell numbers [1]. Serum soluble CD8, which is increased in CD8 T cell activation, is also reported to be elevated in AIH. Although it is tempting to link the elevation in CD8+ T cells to AIH, it is notable that accumulation of CD8+ T cells is a feature of progressing GATA2 dysfunction without AIH [11].

Of particular interest in this patient is the Treg deficiency despite preserved numbers of total CD4<sup>+</sup> and CD8<sup>+</sup> T cells. Tregs may be depleted in association with dendritic cell deficiency, including in GATA2 dysfunction [12,13]. We speculate that this deficiency may have contributed to a loss of immunological tolerance. Sparse FOXP3 staining on liver biopsy may reflect activated T cells transiently expressing FOXP3 or alternatively induced/trans-differentiated Treg in an inflammatory environment [14]. Reduced CD127 expression on peripheral T cells was consistent with impaired memory cell induction as reported in GATA2 dysfunction [11]. This may have contributed to a susceptibility to viral infections.

The association of a functional mutation in GATA2 with AIH and Treg deficiency informs efforts to further examine regulatory



**Table 2. International autoimmune hepatitis group revised diagnostic scoring system.**

Parameter	Feature	Score	This case
Gender	Female	+2	2
ALP:AST (or ALT) ratio	>3	-2	
	1.5-3	0	0
	<1.5	+2	
Serum IgG (×ULN)	>2	+3	3
	1.5-2	+2	
	1-1.5	+1	
ANA, SMA or anti-LKM-1 titres	>1:80	+3	3
	1:80	+2	
	1:40	+1	
	<1:40	0	
AMA	Positive	-4	0
Viral markers of active infection	Positive	-3	
	Negative	+3	3
Hepatotoxic drug history	Yes	-4	
	No	+2	2
Average alcohol consumption	<25 g/day	+2	2
	>60 g/day	-2	
Histological features	Interface hepatitis	+3	3
	Plasma cells	+1	1
	Rosettes	+1	
	None of the above	-5	
	Biliary changes	-3	-3
Other immune disease	Yes	+2	2
	No		
HLA	DR3 or DR4	+1	0*
Seropositivity for anti-SLA/LP, actin, ASGPR or pANNA	Yes	+2	0
Response to therapy	Remission	+2	
	Remission-relapse	+3	3
Total:			21
A score of 12-17 denotes possible AIH; >17 definite AIH			

\*HLA type = HLA-DPB1\*03:01, DPB1\*10:01.

mechanisms in AIH to better understand pathogenesis and guide rational therapy.

### Conflict of interest

The authors who have taken part in this study declared that they do not have anything to disclose regarding funding or conflict of interest with respect to this manuscript.

### Authors' contributions

GW drafted the manuscript and analyzed patient samples; YC, KL and DN assisted with sample analysis; YO, AR, VB, MC, DA and GMH were involved with patient care and VB also analyzed patient samples; GMH conceived the study, finalized the manuscript and acts as guarantor. All authors approved submission.

### Acknowledgements

GW is a Medical Research Council Clinical Research Training Fellow. GMH is a co-investigator for UK-PBC ([www.uk-pbc.com](http://www.uk-pbc.com)) supported by a Stratified Medicine Award from the UK Medical Research Council, and Principal Investigator for UK-PSC, a NIHR Rare Disease Translational Collaboration ([www.uk-psc.com](http://www.uk-psc.com)). This report is independent research supported by the National Institute for Health Research Biomedical Research Unit Funding Scheme. The views expressed in this publication are those of the authors and not necessarily those of the NHS, the National Institute for Health Research or the Department of Health.

### Supplementary data

Supplementary data associated with this article can be found, in the online version, at <http://dx.doi.org/10.1016/j.jhep.2016.01.017>.

### References

*Author names in bold designate shared co-first authorship*

- [1] Liberal R, Grant CR, Mieli-Vergani G, Vergani D. Autoimmune hepatitis: a comprehensive review. *J Autoimmun* 2013;41:126–139.
- [2] **de Boer YS, van Gerven NM**, Zwiers A, Verwer BJ, van Hoek B, van Erpecum KJ, et al. Genome-wide association study identifies variants associated with autoimmune hepatitis type 1. *Gastroenterology* 2014;147:e445.
- [3] Obermayer-Straub P, Perheentupa J, Braun S, Kayser A, Barut A, Loges S, et al. Hepatic autoantigens in patients with autoimmune polyendocrinopathy-candidiasis-ectodermal dystrophy. *Gastroenterology* 2001;121:668–677.
- [4] Bonito AJ, Aloman C, Fiel MI, Danzl NM, Cha S, Weinstein EG, et al. Medullary thymic epithelial cell depletion leads to autoimmune hepatitis. *J Clin Invest* 2013;123:3510–3524.
- [5] Zhang W, Sharma R, Ju ST, He XS, Tao Y, Tsuneyama K, et al. Deficiency in regulatory T cells results in development of antimitochondrial antibodies and autoimmune cholangitis. *Hepatology* 2009;49:545–552.
- [6] Collin M, Dickinson R, Bigley V. Haematopoietic and immune defects associated with GATA2 mutation. *Br J Haematol* 2015;169:173–187.
- [7] Oo YH, Weston CJ, Lalor PF, Curbishley SM, Withers DR, Reynolds GM, et al. Distinct roles for CCR4 and CXCR3 in the recruitment and positioning of regulatory T cells in the inflamed human liver. *J Immunol* 2010;184:2886–2898.
- [8] Hsu AP, Sampaio EP, Khan J, Calvo KR, Lemieux JE, Patel SY, et al. Mutations in GATA2 are associated with the autosomal dominant and sporadic monocytopenia and mycobacterial infection (MonoMAC) syndrome. *Blood* 2011;118:2653–2655.
- [9] Spinner MA, Sanchez LA, Hsu AP, Shaw PA, Zerbe CS, Calvo KR, et al. GATA2 deficiency: a protean disorder of hematopoiesis, lymphatics, and immunity. *Blood* 2014;123:809–821.
- [10] **Vinh DC, Patel SY**, Uzel G, Anderson VL, Freeman AF, Olivier KN, et al. Autosomal dominant and sporadic monocytopenia with susceptibility to mycobacteria, fungi, papillomaviruses, and myelodysplasia. *Blood* 2010;115:1519–1529.
- [11] Dickinson RE, Milne P, Jardine L, Zandi S, Swierczek SI, McGovern N, et al. The evolution of cellular deficiency in GATA2 mutation. *Blood* 2014;123:863–874.
- [12] Bigley V, Haniffa M, Doulatov S, Wang XN, Dickinson R, McGovern N, et al. The human syndrome of dendritic cell, monocyte, B and NK lymphoid deficiency. *J Exp Med* 2011;208:1853–1862.
- [13] Darrasse-Jeze G, Deroubaix S, Mouquet H, Victora GD, Eisenreich T, Yao Kh, et al. Feedback control of regulatory T cell homeostasis by dendritic cells in vivo. *J Exp Med* 2009;206:1853–1862.
- [14] Gagliani N, Vesely MC, Iseppon A, Brockmann L, Xu H, Palm NW, et al. Th17 cells transdifferentiate into regulatory T cells during resolution of inflammation. *Nature* 2015;523:221–225.