

# Cholesterol granuloma of the anterior mediastinum

Drury, Nigel; Smith, Danielle; Phillips, Lucy; Trotter, Simon; Kalkat, Maninder

DOI:

[10.1136/thoraxjnl-2016-209481](https://doi.org/10.1136/thoraxjnl-2016-209481)

License:

None: All rights reserved

*Document Version*

Peer reviewed version

*Citation for published version (Harvard):*

Drury, N, Smith, D, Phillips, L, Trotter, S & Kalkat, M 2016, 'Cholesterol granuloma of the anterior mediastinum', *Thorax*. <https://doi.org/10.1136/thoraxjnl-2016-209481>

[Link to publication on Research at Birmingham portal](#)

**Publisher Rights Statement:**

Final Version of Record available as above.  
Checked 17/10/2016

**General rights**

Unless a licence is specified above, all rights (including copyright and moral rights) in this document are retained by the authors and/or the copyright holders. The express permission of the copyright holder must be obtained for any use of this material other than for purposes permitted by law.

- Users may freely distribute the URL that is used to identify this publication.
- Users may download and/or print one copy of the publication from the University of Birmingham research portal for the purpose of private study or non-commercial research.
- User may use extracts from the document in line with the concept of 'fair dealing' under the Copyright, Designs and Patents Act 1988 (?)
- Users may not further distribute the material nor use it for the purposes of commercial gain.

Where a licence is displayed above, please note the terms and conditions of the licence govern your use of this document.

When citing, please reference the published version.

**Take down policy**

While the University of Birmingham exercises care and attention in making items available there are rare occasions when an item has been uploaded in error or has been deemed to be commercially or otherwise sensitive.

If you believe that this is the case for this document, please contact [UBIRA@lists.bham.ac.uk](mailto:UBIRA@lists.bham.ac.uk) providing details and we will remove access to the work immediately and investigate.

**Cholesterol granuloma of the anterior mediastinum**

Nigel E. Drury, PhD FRCS(CTh) <sup>1,2</sup>

Danielle N.E. Smith <sup>3</sup>

Lucy M. Phillips <sup>3</sup>

Simon E. Trotter, MBBS FRCPATH <sup>4</sup>

Maninder S. Kalkat, MBBS FRCS(CTh) <sup>1</sup>

<sup>1</sup> Department of Thoracic Surgery, Birmingham Heartlands Hospital, Birmingham

<sup>2</sup> Institute of Cardiovascular Sciences and <sup>3</sup> School of Medicine, University of Birmingham, Birmingham

<sup>4</sup> Department of Histopathology, Birmingham Heartlands Hospital, Birmingham, UK

Correspondence to: Mr. Maninder S. Kalkat, Consultant Cardiothoracic Surgeon  
Birmingham Heartlands Hospital, Bordesley Green East, Birmingham B9 5SS, UK.

maninder.kalkat@heartofengland.nhs.uk

tel: +44 (0) 121 424 0732, fax: + 44 (0) 121 424 0562

Key words: Mediastinal mass, histology/cytology, imaging, thoracic surgery.

Word count: 498

A 74 year old man presented with dyspnoea and reduced exercise tolerance (MRC grade 4). He was a current smoker with a history of paroxysmal atrial fibrillation and COPD for which he was on bronchodilators. There was no history of previous chest trauma or surgery and physical examination was unremarkable. CT thorax showed a 3.2cm mass in the anterior mediastinum with two foci of coarse calcification (Figure 1A). PET/CT demonstrated significant uptake (SUV max 13.7) in the mass with a central area of inactivity (Figure 1B); there was no significant activity elsewhere. His gas transfer was reduced at 63% predicted.

The differential diagnosis included a thymic tumour or pathological lymph nodes and excision biopsy was recommended to establish a histological diagnosis. A right VATS total thymectomy was performed and the macroscopic appearance was consistent with a thymic tumour (Figure 2A). However, on histological examination, the mass comprised two separate well-circumscribed lobules composed exclusively of cholesterol crystal inclusions supported by a fibrous background matrix with foreign-body type giant cells and areas of dystrophic calcification, consistent with a mediastinal cholesterol granuloma (Figure 2B); there was no evidence of malignancy.

Cholesterol granuloma is an uncommon, benign pathological entity that is thought to be initiated by localised trauma or an inflammatory response predisposing to microscopic haemorrhage. Haemolysis liberates cholesterol from the cell membranes of degenerating erythrocytes to form crystals which stimulate a foreign-body type giant cell reaction, leading to chronic inflammation and granuloma formation [1]. An alternative pathogenesis involving inflammation in a benign cystic tumour has also been proposed [2]

Cholesterol granulomas occur most frequently in the petrous apex of the temporal bone adjacent to the middle ear, are associated with chronic infections and if left untreated, may cause bony erosion and cranial nerve injury. They have also been identified in the kidney, breast, peritoneum, parotid, testis, lung, liver and spleen with only a few cases reported in the mediastinum, including as an incidental finding at median sternotomy for cardiac surgery [1]. There are no reports of a mass effect or erosion of structures in the mediastinum.

The preoperative diagnosis of a mediastinal cholesterol granuloma may be challenging due to its rarity and radiological appearances resembling more common, sinister lesions. With a high uptake, FDG-PET proved unhelpful in differentiating it from a malignant tumour. Magnetic resonance may be valuable as it has been shown to have markedly low signal on T1- and T2-weighted imaging due to abundant hyalinised collagen fibres [3]; however this is not performed routinely in the evaluation of an anterior mediastinal mass. Indeed, as complete surgical resection is the standard of care for suspected thymic neoplasm, excision should be performed to confirm the diagnosis.

In conclusion, cholesterol granuloma is an extremely rare cause of an anterior mediastinal mass which may masquerade as a more sinister pathology or be found incidentally during cardiac surgery. Whilst its histological appearance is characteristic, the radiological diagnosis may prove more challenging and therefore surgical excision is indicated to exclude a thymic or other malignancy.

Contributors: All authors were involved in composing the manuscript.

Competing interests: None declared.

Patient consent: Obtained.

**Figure 1.** CT sagittal plane showing a 3.2cm lesion in the anterior mediastinum with areas of focal calcification (A) and PET/CT demonstrating significant metabolic activity (SUV Max 13.7) in this mass (B).

**Figure 2.** At VATS, the anterior mediastinal mass was found to be adherent to the pericardial reflection over the ascending aorta with which it was removed (A) and on microscopy, low power view showed a well-defined lesion comprising numerous cholesterol inclusions supported by a fibrous background matrix (Haematoxylin and Eosin) (B).

## References:

1. Krishnan TR, Sinha SK, Kejriwal NK. A rare case of cholesterol granuloma in the anterior mediastinum. *Heart Lung Circ* 2013;22:303-4.
2. Weissferdt A, Kalhor N, Moran C. Primary thymic cholesteroloma: a clinicopathological correlation of four cases of an unusual benign lesion. *Virchows Arch* 2015;467:609-11.
3. Fujimoto K, Takamori S, Yano H et al. Focal cholesterol granuloma in the anterior mediastinum: [18F]-fluoro-2-deoxy-D-glucose-positron emission tomography and magnetic resonance imaging findings. *J Thorac Oncol* 2007;2:1054-6.

**Figure 1**



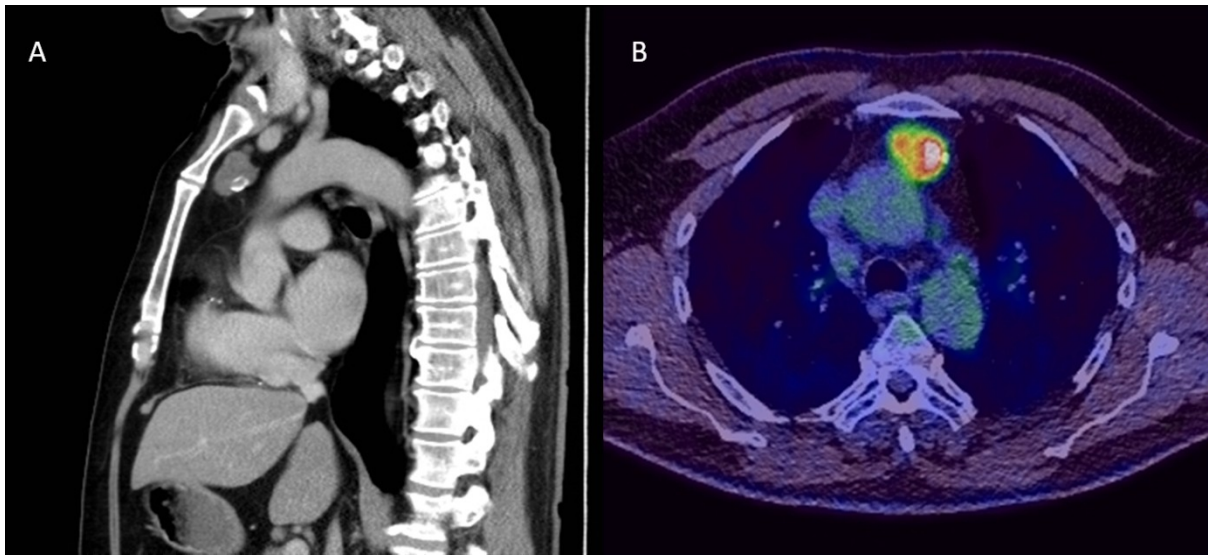

**Figure 2**

