

## An emerging evidence base for PET-CT in the management of childhood rhabdomyosarcoma

Norman, Gill; Fayter, Debra; Lewis-Light, Kate; Chisholm, Julia; McHugh, Kieran; Levine, Daniel; Jenney, Meriel; Mandeville, Henry; Gatz, Suzanne; Phillips, Bob

DOI:  
[10.1136/bmjopen-2014-006030](https://doi.org/10.1136/bmjopen-2014-006030)

License:  
Creative Commons: Attribution-NonCommercial (CC BY-NC)

*Document Version*  
Publisher's PDF, also known as Version of record

*Citation for published version (Harvard):*  
Norman, G, Fayter, D, Lewis-Light, K, Chisholm, J, McHugh, K, Levine, D, Jenney, M, Mandeville, H, Gatz, S & Phillips, B 2015, 'An emerging evidence base for PET-CT in the management of childhood rhabdomyosarcoma: systematic review', *BMJ open*, vol. 5, no. 1, e006030. <https://doi.org/10.1136/bmjopen-2014-006030>

[Link to publication on Research at Birmingham portal](#)

**Publisher Rights Statement:**  
Checked for eligibility: 22/11/2018

### General rights

Unless a licence is specified above, all rights (including copyright and moral rights) in this document are retained by the authors and/or the copyright holders. The express permission of the copyright holder must be obtained for any use of this material other than for purposes permitted by law.

- Users may freely distribute the URL that is used to identify this publication.
- Users may download and/or print one copy of the publication from the University of Birmingham research portal for the purpose of private study or non-commercial research.
- User may use extracts from the document in line with the concept of 'fair dealing' under the Copyright, Designs and Patents Act 1988 (?)
- Users may not further distribute the material nor use it for the purposes of commercial gain.

Where a licence is displayed above, please note the terms and conditions of the licence govern your use of this document.

When citing, please reference the published version.

### Take down policy

While the University of Birmingham exercises care and attention in making items available there are rare occasions when an item has been uploaded in error or has been deemed to be commercially or otherwise sensitive.

If you believe that this is the case for this document, please contact [UBIRA@lists.bham.ac.uk](mailto:UBIRA@lists.bham.ac.uk) providing details and we will remove access to the work immediately and investigate.

# BMJ Open An emerging evidence base for PET-CT in the management of childhood rhabdomyosarcoma: systematic review

Gill Norman,<sup>1</sup> Debra Fayter,<sup>1</sup> Kate Lewis-Light,<sup>1</sup> Julia Chisholm,<sup>2</sup> Kieran McHugh,<sup>3</sup> Daniel Levine,<sup>2</sup> Meriel Jenney,<sup>4</sup> Henry Mandeville,<sup>2</sup> Suzanne Gatz,<sup>2</sup> Bob Phillips<sup>1</sup>

**To cite:** Norman G, Fayter D, Lewis-Light K, *et al.* An emerging evidence base for PET-CT in the management of childhood rhabdomyosarcoma: systematic review. *BMJ Open* 2015;**5**:e006030. doi:10.1136/bmjopen-2014-006030

► Prepublication history and additional material is available. To view please visit the journal (<http://dx.doi.org/10.1136/bmjopen-2014-006030>).

Received 6 July 2014

Revised 30 October 2014

Accepted 6 November 2014



CrossMark

<sup>1</sup>Centre for Reviews and Dissemination, University of York, York, North Yorkshire, UK

<sup>2</sup>Royal Marsden Hospital, London, UK

<sup>3</sup>Great Ormond Street Hospital, London, UK

<sup>4</sup>Children's Hospital for Wales, Cardiff, UK

## Correspondence to

Dr Gill Norman;  
gill.norman@manchester.ac.uk

## ABSTRACT

**Introduction:** Rhabdomyosarcoma (RMS) management depends on risk stratification at diagnosis and treatment response. Assessment methods include CT, MRI, bone scintigraphy, histological analysis and bone marrow biopsy. Advanced functional imaging (FI) has potential to improve staging accuracy and management strategies.

**Methods and analysis:** We conducted a systematic review (PROSPERO 2013:CRD42013006128) of diagnostic accuracy and clinical effectiveness of FI in histologically proven paediatric RMS. PRISMA guidance was followed. We searched 10 databases to November 2013. Studies with  $\geq 10$  patients with RMS which compared positron emission tomography (PET), PET-CT or diffusion-weighted imaging (DWI) MRI to conventional imaging at any treatment stage were included. Study quality was assessed. Limited, heterogeneous effectiveness data required narrative synthesis, illustrated by plotting sensitivity and specificity in receiver operating curve (ROC) space.

**Results:** Eight studies (six PET-CT, two PET) with 272 RMS patients in total were included. No DWI-MRI studies met inclusion criteria. Pooled estimates were not calculated due to sparseness of data. Limited evidence indicated initial PET-CT results were predictive of survival. PET-CT changed management of 7/40 patients. Nodal involvement PET-CT: sensitivity ranged from 80% to 100%; specificity from 89% to 100%. Distant metastatic involvement: PET-CT sensitivity ranged from 95% to 100%; specificity from 80% to 100%. Data on metastases in different sites were sparse. Limited data were found on outcome prediction by PET-CT response.

**Dissemination and ethics:** PET/PET-CT may increase initial staging accuracy in paediatric RMS, specifically in the detection of nodal involvement and distant metastatic spread. There is a need to further assess PET-CT for this population, ideally in a representative, unbiased and transparently selected cohort of patients.

## BACKGROUND

Rhabdomyosarcoma (RMS) accounts for over 50% of sarcomas in children and young people.<sup>1 2</sup> Incidence is 4.6 per million aged  $<20$  years. RMS frequently presents as a soft-tissue mass. The commonest sites of origin

## Strengths and limitations of this study

- This is the first systematic review of the use of advanced functional imaging in the management of rhabdomyosarcoma (RMS) in children and young people.
- No studies of diffusion-weighted imaging-MRI in managing rhabdomyosarcoma of sufficient quality for inclusion were identified.
- Rigorous methodology identified the limitations of the existing research supporting this use of positron emission tomography (PET)/PET-CT in the staging, prognosis development and outcome assessment of diagnosed RMS.
- Paucity of evidence prevented meta-analysis of sensitivity and specificity and contributed to considerable uncertainty around the true value of PET-CT, including whether it should be considered as an additional or a replacement diagnostic tool.
- Potential benefits of PET-CT in increasing staging accuracy were identified: specifically identification of nodal involvement and metastatic spread. Clear research recommendations for incorporation of PET-CT into future treatment trials are presented.

are head and neck, genitourinary tract, and limbs. Treatment is based on a multimodality approach including neoadjuvant chemotherapy, surgery where possible, radiotherapy and adjuvant chemotherapy. Overall outcomes have improved but remain suboptimal, with 3-year event-free survival (EFS) rates for patients with localised disease of around 60% in Europe and a corresponding overall survival (OS) of 80%.<sup>3 4</sup> Patients who present with metastatic disease have much poorer prognoses and should be considered for novel treatment strategies. Correct staging is imperative.

Current treatment protocols rest on decisions at several points during therapy. Full initial staging employs cross-sectional imaging of the primary tumour (often with MRI); further cross-sectional imaging of the chest, abdomen and pelvis; a radiolabelled bone scan; and pelvic bone marrow biopsies. These methods are also used to assess disease

response for treatment modification and at the end of treatment as ongoing surveillance.<sup>3</sup> The usefulness of assessment methods is under ongoing evaluation; a recent European paediatric Soft tissue Sarcoma Group (EpSSG) analysis showed that otherwise low-risk patients are unlikely to have isolated bone metastasis; in future bone scans may be omitted for these patients.<sup>5</sup> Current assessment methods give discordant results at postchemotherapy evaluation, highlighting the potential importance of functional imaging (FI).<sup>6</sup>

FI has been incorporated into management of other malignancies (eg, staging non-small-cell lung cancer (NSCLC) and assessing treatment response in Hodgkin's lymphoma) after extensive reviews found strong evidence for positron emission tomography (PET)-CT.<sup>7</sup> It was found to be cost-effective for assessment of recurrent colorectal cancer,<sup>8</sup> but was less useful than non-nuclear technologies (eg, functional MRI and nodal biopsies) in regional node evaluation in breast cancer.<sup>9</sup> Previous systematic reviews with meta-analysis of sarcomas generally have found uncertain and heterogeneous results.<sup>10 11</sup>

This is the first systematic review of FI in children and young people with RMS diagnosis. FI has potential as an additional imaging technique or replacement for current imaging modalities for initial staging and/or response assessment.

## OBJECTIVE

To assess the role of FI (PET/PET-CT and diffusion-weighted imaging (DWI)-MRI) in the management of RMS in childhood and adolescence and to consider its potential as a tool for improving both diagnostic (staging) and prognostic evaluation. Assessment of FI for treatment response and end of treatment evaluations were secondary aims. The review was not designed to assess the differential diagnosis of RMS in patients with suspected sarcoma.

## METHODS

We undertook a systematic review of the diagnostic accuracy and clinical effectiveness of PET, PET-CT and DWI-MRI for assessment of histologically proven RMS in children and young people. The protocol was registered on PROSPERO (2013:CRD42013006128)<sup>12</sup> and PRISMA guidance adhered to. We consulted three public patient (PPI) representatives while writing the protocol and they contributed to the selection of outcomes assessed.

We searched 10 databases (including MEDLINE, EMBASE and Cochrane Central Register of Controlled Trials) from inception to November 2013 without restrictions on publication status, date or language (see online supplementary appendix 1 for full list of databases and complete search strategies).

The following prespecified inclusion criteria were applied:

- ▶ *Participants:* Children and young people aged 0–24 years of age who are diagnosed with histologically proven RMS of any type. Studies with mixed tumour types will be included if outcome data for RMS patients

are reported separately for at least one outcome. Studies with mixed populations of children/young people and adults were included where it was clear that a majority of patients were children/young people.

- ▶ *Interventions:* FI: PET±CT, or DWI-MRI used at any point in the management of RMS.
- ▶ *Comparator:* Conventional imaging (one or more of contrast-enhanced CT or standard MRI, technetium-99m bone scintigraphy).
- ▶ *Primary outcome:* EFS or OS at any time point.
- ▶ *Secondary outcomes:* Relapse rates, quality of life, adverse events or acceptability of the technology (by patient, carer or health professional), histological confirmation via lesional biopsy, or independent imaging or comparative classification of staging and risk classification of disease and treatment alteration in the light of imaging tests performed.
- ▶ *Study design:* Prospective and retrospective studies of any design with at least 10 patients with RMS for whom separate data are available for at least one outcome (following a protocol amendment due to lack of data; originally studies were required to include ≥20 patients with RMS).

Studies were assessed for inclusion and appraised for quality by two independent reviewers. We used a tool adapted from previous Health Technology Assessment (HTA) reviews<sup>13 14</sup> for quality assessment of case series. We also assessed the reliability of the processes followed in carrying out PET and the degree to which accepted guidelines for the semiquantification using standardised uptake values were followed.<sup>15</sup>

Data were extracted onto a prespecified form using the package EPPI-Reviewer 4 from the UK EPPI-Centre by one researcher and checked by a second (forms were piloted by two independent researchers). A third researcher was consulted where necessary. Patient-level data were extracted to enable construction of 2×2 tables for detection of nodal involvement and distant metastases. Sensitivity and specificity of PET and conventional imaging were calculated for each study and plotted in receiver operating curve (ROC) space using the METANDI package in STATA. There were insufficient data to calculate pooled sensitivity and specificity.

At all stages of the review process, we attempted to contact study authors about uncertain, missing or incomplete data.

Owing to the limited and incomplete nature of the data reported, data at the level of individual primary, nodal or metastatic sites were summarised in a narrative synthesis. Data on survival, tumour response and treatment modification were very limited and heterogeneous so were also summarised narratively.

## RESULTS

### Quantity and quality of evidence

We identified 1725 unique records and assessed 300 as full-text papers. Six studies of PET-CT<sup>16–21</sup> and two of

PET<sup>22 23</sup> were included; these were reported in a total of 15 publications<sup>16–30</sup> and the most up-to-date data were used in the review (see online supplementary appendix for flow diagram). All studies had a full primary English publication; in one case, survival data were available only in abstract.<sup>29</sup>

Seven studies included only patients with RMS;<sup>16–19 21–23</sup> one included a minority of patients with RMS with separate data.<sup>20</sup> Data were reported on a total of 272 patients with RMS. Two additional studies reported in abstract included >10 patients with RMS but were excluded as, despite author contact, we were unable to obtain separate RMS patient data.<sup>31 32</sup> One study reported separate RMS data only for the subset of patients with a primary tumour in the extremities and was included because of these data.<sup>20</sup> Three studies included one or more adults aged  $\geq 25$  years; these studies were included because it was clear that the great majority of patients were children/young people; median ages were 11 and 13 in two studies<sup>17 23</sup> and the mean age in the third was 19.8.<sup>19</sup>

No studies of DWI-MRI met inclusion criteria (even after protocol amendment from >20 cases to >10 cases); only studies that assessed it for differential diagnosis with very few RMS cases were found.<sup>33–39</sup> These studies of DWI are discussed elsewhere.<sup>40</sup> A full list of excluded studies is available on request.

All studies used fludeoxyglucose (fluorodeoxyglucose, 18F) as the radiopharmaceutical for PET. Most studies reported using all possible conventional imaging techniques as a comparator to PET or PET-CT (see table 2). The reference (gold) standard (as distinct from the comparison with conventional imaging) was typically a mixture of histopathology, clinical examination and follow-up.

Included studies often involved more children with unfavourable prognoses than would be expected in clinical practice: 52% of the patients in the series had an unfavourable, alveolar histology compared with 20–30% in clinical practice.<sup>1</sup> Histology was generally not well described and information on genetic predispositions was limited to one study which noted that no patient had a history of familial cancer syndrome.<sup>21</sup> Where reported, large numbers of patients had stage III or IV disease compared with around 15% with stage IV disease in clinical practice.<sup>41</sup> Several studies included higher numbers of patients with primary tumours of the extremities. Study characteristics are summarised in table 1.

All studies were opportunistic case series. Most were retrospective and did not comprise consecutive series of patients. It was often unclear how representative of the eligible population the included patients were. Details of FI procedures were often not reported. See online supplementary appendix 2 for a summary of quality assessment results. Outcome reporting was inconsistent and often incomplete. In some cases this was remedied by contacting authors.

### Survival and related outcomes

Only one study (N=41) reported data on OS.<sup>22</sup> This found that metabolic activity of the primary tumour on PET-CT

had prognostic significance for survival ( $p=0.007$ ). Also predictive of survival were PET-CT detection of nodal involvement ( $p=0.016$ ), PET-CT detection of metastases ( $p=0.002$ ) and a composite outcome (PET group;  $p=0.002$ ). Dichotomisation around the point  $SUV_{max}/SUV_{liver}=4.6$  was also predictive ( $p=0.002$ ). Nodal and metastatic involvement retained statistical significance in a multivariate analysis; primary tumour intensity did not.

Three studies reported data on EFS.<sup>17 22 29</sup> One (N=41) found similar results for EFS as for OS, with prognostic significance for primary tumour intensity ( $p=0.005$ ), lymph node detection ( $p=0.008$ ) and metastases detection ( $p=0.01$ ). Dichotomisation around the point  $SUV_{max}/SUV_{liver}=4.6$  did not predict EFS.<sup>22</sup> Another study (N=94) reported trends towards prognostic significance for PET-CT results dichotomised by  $SUV_{max}=7.0$  at initial staging ( $p=0.08$ ) and by pre-radiotherapy (RT) PET-CT-positivity (after median 15 weeks chemotherapy;  $p=0.06$ ).<sup>17</sup> At post-RT assessment PET-CT-negative patients were significantly less likely to relapse than PET-positive individuals ( $p=0.02$ ). The third study (N=38), available as an abstract, reported no prognostic significance of PET-CT at any point.<sup>29</sup> None of these reports demonstrated an additional prognostic value of metabolic activity indices above conventional prognostic criteria.

One study reported tumour response.<sup>16</sup> In a subset of 13 patients PET-CT was more likely than conventional imaging to show complete response to treatment; most of these patients were assessed by conventional imaging as having a partial response and 12 were in remission at follow-up.

### Treatment alteration

PET-CT changed the management or treatment course of 7/40 patients in studies that reported this outcome.<sup>16 20 21</sup>

### Quality of life and acceptability

There were no data on quality of life or acceptability of the technology. All three PPI representatives considered that additional scans (and their associated requirements of time, travel and additional procedures) were worthwhile if they could provide additional information to inform the treatment plan and/or prognosis.

### Diagnostic data

#### Lymph nodes

For nodal involvement, PET-CT or PET showed sensitivity of 80% (one study)<sup>18</sup> or 100% (three studies)<sup>19–21</sup> and specificity of 89–100% at the patient level. This is compared to sensitivity of between 67% and 86% and specificity of 90% or 100% for conventional imaging (table 2 and figure 1). The ROC space ‘cross-hairs’ plots show each study’s estimates of sensitivity and specificity as a marker at the point estimate, with 95% CIs demonstrated by lines. In reading such graphs, tests with better discriminatory ability fall in the top left corner of the plot, and non-discriminatory tests fall on a 45° line between the bottom left and top right.<sup>42</sup>



Table 1 Participant characteristics

Study	Intervention [Conventional imaging methods] (Reference standard)	N (% male)	Age (years): mean/ median (range)	Primary tumour location								Histology (%)	Tumour stage (%)	Risk classification (%)
				Orbit	HN (nPM)	HN (PM)	Trunk	Extremity	GU (nBP)	GU (BP)	Other			
Baum <i>et al</i> <sup>P22</sup> Germany	PET-CT (whole body) 5 patients received PET only. [MRI, ultrasound, contrast-enhanced CT] (clinical diagnosis including CT)	41 (58)	9.9* (1–20)	2	5	2	0	19	2	3	8	Alveolar 24 (59) Embryonal 17 (41)	NR	Group 1 0 Group 2 11 (27) Group 3 18 (44) Group 4 12 (29)
Dharmarajan <i>et al</i> <sup>17</sup> USA	PET-CT (coverage NR) Minority had no CT available. [CT] (NR)	94 (50)	11† (0.2–43)	5	3	34	19	21	3	9	0	Alveolar 44 (47) Embryonal 49 (52) Other 1 (1)	Stage I 10 (11) Stage II 4 (4) Stage III 48 (51) Stage IV 32 (34)	Group 1:0 Group 2: 9 (10) Group 3:53 (56) Group 4:32 (34)
Eugene <i>et al</i> <sup>16</sup> France	PET-CT (whole body) [Bone marrow biopsy, chest radiograph, CT, MRI, bone scintigraphy] (Clinical examination, histopathology, follow-up, US)	23 (70)	8.7†(0.75–21.6)	5	3	4	0	1	1	4	4	Alveolar 9 (39) Embryonal 13 (61) Other 1 (0)	NR	NR
Federico <i>et al</i> <sup>18</sup> USA	PET-CT (Vertex to toes) [Chest CT, CT/MRI of primary and local-regional nodal basin, bone scan] (Clinical assessment, histology)	30 (57)	7.3† (1.3–23.5)	0	4	8	4	9	0	3	2	Alveolar 11 (37) Embryonal 14 (47) Other 5 (16)	NR	Unclear
Klem <i>et al</i> <sup>23</sup> USA	PET (vertex to upper thigh, lower extremities depending on tumour location and clinical suspicion) [CT, MRI or bone scan] (Imaging, pathology, clinical findings at tumour board)	24 (42)	13† (1.3–56)	0	3	11	4	4	0	2	0	Alveolar 14 (58), Embryonal 10 (42)	Stage I 2 (8) Stage II 2 (8) Stage III 18 (75) Stage IV 5 (21)	Group 1 0 Group 2 1 (4) Group 3 18 (75) Group 4 5 (21)
Ricard <i>et al</i> <sup>21</sup> France	PET-CT (head to upper thigh (4 patients had scans including legs)) [MRI, CT (primary), bone scintigraphy (metastases)] (Histopathology and clinical evaluation at tumour board)	13 (92)	9.6† (1.8–19.1)	0	4	2	0	0	0	3	4	Alveolar 10 (77), Embryonal 3 (23)	Stage I 4 (31) Stage II 1 (8) Stage III 2 (15) Stage IV 6 (46)	NR
Tateishi <i>et al</i> <sup>19</sup> Japan	PET-CT (head to mid-thigh (2 patients had scans including legs)) [Chest radiograph, whole body CT, MRI (primary), bone scintigraphy] (Histopathology, clinical follow-up, CSF evaluation)	35 (69)	19.8* (3–38)	1	0	18	8	8	0	0	0	Alveolar 22 (63), Embryonal 12 (34) Other 1 (3)	Stage I: initial 3 (13) restage 7 (70) Stage II: initial 21 (87) restage 3 (30)	NR
Volker <i>et al</i> <sup>P0</sup> Germany	PET (whole body) [Radiography (primary), chest X-ray, CT, MRI (primary and additional regions where clinically indicated), US (abdominal and additional regions where clinically indicated), bone scintigraphy] (Histopathology, clinical examination including follow-up)	46 (52)‡	12.9* (1–18)‡	NR								NR	NR	NR

\*Mean.

†Median.

‡Whole group (data not available for patients only with RMS).

BP, bladder/prostate; GU, genitourinary; HN, head and neck; nBP, non-bladder/prostate; NR, not reported; nPM, non-parameningeal; PM, parameningeal; RMS, rhabdomyosarcoma.

**Table 2** Summary of patient-level diagnostic data: detection of nodal and distant metastatic involvement

Study	Image	N	Sensitivity		Specificity	
			PET	Conventional imaging	PET	Conventional imaging
Nodal involvement						
Federico <i>et al</i> <sup>18</sup>	PET-CT	30	0.8	—	1	—
Ricard <i>et al</i> <sup>26</sup>	PET-CT	13	1	0.75	0.89	1
Tateishi <i>et al</i> <sup>19</sup>	PET-CT	35	1	0.86	0.95	0.9
Volker <i>et al</i> <sup>20</sup>	PET	4*	1	0.67	1	1
Distant metastatic involvement						
Federico <i>et al</i> <sup>18</sup>	PET-CT	30	1	0.17	0.92	1
Ricard <i>et al</i> <sup>26</sup>	PET-CT	13	1	0.83	1	0.86
Tateishi <i>et al</i> <sup>19</sup>	PET-CT	35	0.95	0.55	0.8	0.43

\*Total N=46; 12 RMS; data available on 4 with extremity primary tumour.  
PET, positron emission tomography; RMS, rhabdomyosarcoma.

Nodal level data from three studies also indicated that PET-CT was able to detect more positive nodes than conventional imaging with very few false positives.<sup>16 18 21</sup> One study with fully reported data found sensitivity and specificity of 100% for PET-CT compared with 75% and 94% for conventional imaging.<sup>16</sup> Where reported, PET-CT generated many fewer indeterminate results (1 vs 18/35) and more true negatives than conventional imaging.<sup>18</sup>

#### Distant metastases

For detection of distant metastatic sites, PET-CT had a sensitivity of 95% (1 study)<sup>19</sup> or 100% (2 studies)<sup>18 21</sup> and specificity of 80–100% at the patient level. This is compared to sensitivity of between 17% and 83% and

specificity of between 43% and 100% for conventional imaging (table 2 and figure 2).

Site level data from another study also found higher sensitivity and specificity (100% and 96%) for PET-CT compared with 66% and 91% for conventional imaging.<sup>16</sup>

Information on detection of metastases in different sites was extremely limited and reported at the level of individual cases (table 3).<sup>16 18 19 21</sup> There were indications from this very limited evidence base that PET-CT may be superior to CI for detection of bone lesions, in that both additional lesions and patients with otherwise undetectable bone involvement were identified.<sup>16 18 19 21</sup> The number of false positives was low. PET-CT may also have potential to specifically identify marrow involvement in some patients but this finding is unclear and based on tiny numbers of patients; sensitivity appeared limited.<sup>18</sup> PET-CT appeared poor for detection of lung metastases.<sup>18 21</sup> There were indications that PET-CT may perform better than conventional imaging in detecting soft-tissue lesions in non-pulmonary locations,<sup>18 19</sup> possibly including distal nodal involvement.<sup>21</sup>



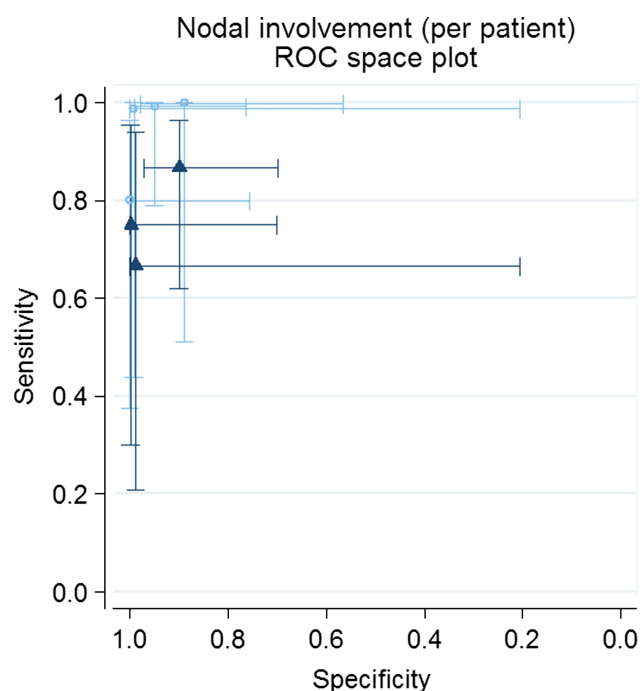

**Figure 1** Sensitivity and specificity of positron emission tomography-CT versus conventional imaging in detection of nodal involvement plotted in ROC space.



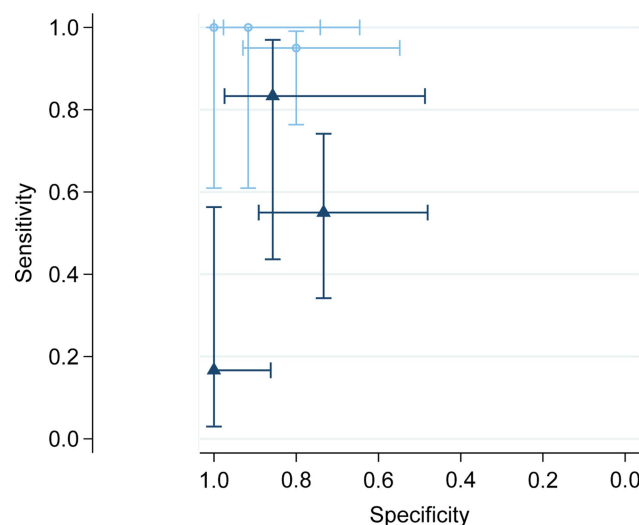

**Figure 2** Sensitivity and specificity of positron emission tomography (PET)-CT versus conventional imaging in detection of distant metastatic involvement plotted in ROC space.

**Table 3** Summary of detection of metastatic sites

Study	Image	N	Bone	Bone marrow	Lung	Soft tissue	Distant nodes
Federico <i>et al</i> <sup>18</sup>	PET-CT	30	PET-CT detected 3/4 patients. CI detected 1/4	FI detected 2/4 patients. CI detected 0	PET-CT detected 4 nodules compared with 7 (in 6 patients) detected by CI	PET-CT detected multiple metastatic sites in 2 patients missed by CI. Only one of these was detectable on physical examination	
Ricard <i>et al</i> <sup>26</sup>	PET-CT	13	4 other patients had some bone abnormality on PET-CT but not CI. Two of these were confirmed positives at follow-up	All 4 patients identified by both PET-CT and CI. PET detected 8 more lesions across 3 patients	PET-CT detected 1/2 patients compared with 2/2 patients by CI	PET-CT and CI identified 2/2 patients; PET-CT identified 4 sites compared with 3 for CI	PET-CT detected 4/4 patients compared with 3/4 for CI. PET-CT detected an additional 5 positive nodes
Tateishi <i>et al</i> <sup>19</sup>	PET-CT	35	PET-CT generated 3 false positives and 1 false negative. CI generated 3 false positives and 6 false negatives	PET-CT identified 3/3 patients compared with 2/3 for CI. CI also generated 1 false positive compared with 0 for PET-CT	PET-CT and CI both generated 1 false positive	PET-CT identified 3 patients missed by CI	
Eugene <i>et al</i> <sup>16</sup>	PET-CT	23	PET-CT identified 3/3 patients compared with 2/3 for CI. CI also generated 1 false positive compared with 0 for PET-CT			PET-CT generated 1 false positive compared with 0 for CI	

FI, functional imaging; PET, positron emission tomography.

## Primary tumours

The ability of PET-CT to detect primary tumours was good; only one known tumour site was missed<sup>16</sup> and one previously occult primary was identified<sup>21</sup>; further details are in online supplementary appendix 3.

## DISCUSSION

We identified eight studies (272 patients) of PET or PET-CT in children and young people with RMS and no eligible studies of DWI-MRI.

The studies identified had multiple limitations. All studies were opportunistic case series open to a range of biases. As such they addressed multiple aspects of the use of PET in RMS management. Patients already had a diagnosis of RMS, so the studies were not diagnostic in the conventional sense; rather they were concerned with accuracy of staging, determination of prognosis and, in some cases, evaluation of treatment outcome. The review was not designed to assess the value of PET-CT in imaging primary tumours, as the requirement for histologically proven RMS diagnosis meant that almost all patients had a known tumour site. This makes comparison to earlier reviews that included all sarcomas unhelpful.<sup>10</sup>

The studies included a higher proportion of more challenging cases than expected in clinical practice. Imaging methodology was not well reported. Duplicate blinded evaluation of the FI results relative to the conventional imaging results or reference standard was often absent or unclear. Results were often not clearly or fully reported and data remained inconsistent and incomplete even after contacting authors. Our findings are therefore tentative and require confirmation by further research.

PET-CT was consistently somewhat better than conventional imaging at identifying patients with nodal involvement at initial staging and was clearly more sensitive to individual positive nodes, with fewer indeterminate results. PET-CT appeared to improve sensitivity in identification of distant metastases including identifying patients in whom distal metastatic involvement was not otherwise indicated. There is a suggestion of a role for PET-CT in detection of bone involvement but a great deal of uncertainty. Data for lung lesions are sparse and do not suggest utility. These results accord with reviews of PET-CT in staging of osteosarcoma<sup>43</sup> and PET in general diagnosis of pulmonary nodules.<sup>44</sup>

There is very limited evidence on use of PET-CT for treatment response and end of treatment evaluation. Only three studies investigated the primary outcome of survival and one evaluated tumour response. PET-CT at initial staging may have predictive value for OS and EFS. The role of PET-CT in the assessment of treatment response before and after radiotherapy is unclear. PET-CT may be superior at ascertaining complete response to chemotherapy but this is based on one small study. The tentative findings of this review suggest that the performance of PET-CT in RMS may be closer to that in Hodgkin's lymphoma, NSCLC<sup>7</sup> and colorectal cancer<sup>8</sup> than in breast cancer.<sup>9</sup>

None of the studies reported data on the impact of FI or conventional imaging on quality of life or acceptability to any identified stakeholder group. Our PPI representatives indicated that potential additional information was highly valued and mattered more than a need for additional procedures and the resource implications of additional scans. They were particularly supportive of FI in further research with potential to clarify possible benefits of additional or alternative imaging procedures.

This systematic review represents the first thorough evaluation of the international evidence on FI in the management of childhood and adolescent RMS. Extensive searching without language restrictions ensured the inclusion of all relevant studies. We made substantial efforts to obtain supplementary data from authors. Although some studies contained patients aged >24 years, we are confident from the mean/median ages reported that these were a small minority of the populations and that the relevance of the studies to the paediatric population was not significantly impacted. Excluding these studies would have resulted in the loss of data on a significant proportion of documented PET use in paediatric RMS. Studies were quality assessed and synthesised to provide an unbiased comprehensive assessment of the evidence.

The key limitation was our inability to obtain all relevant data despite contacting authors. In particular we are aware of two case series in sarcoma patients which included >10 patients with RMS that we could not include as authors were unable to provide separate data on RMS cases. The lack of complete patient-level data from all included studies meant we were unable to calculate pooled estimates for the sensitivity and specificity of FI and conventional imaging. However, even had we acquired full data on all known patients with paediatric RMS, the total number would have remained under 300. Any answers to the review questions would have remained tentative and uncertain. There is an urgent need for more reliable disease assessment at all stages of RMS management. PET-CT may be an option for this with sufficient prospective testing through incorporation into any future trials of RMS treatments.

## CONCLUSION

This review highlights potential from PET-CT in imaging of children and adolescents with RMS but there is a high level of uncertainty in these data and their relevance to clinical practice. Limited evidence suggests that PET/PET-CT has potential to increase initial staging accuracy, specifically detection of nodal involvement and distant metastatic spread. There is little evidence on the impact of PET-CT in assessment of therapeutic response or post-treatment assessment. The ultimate impact of FI with PET-CT on treatment outcomes could not be addressed and it remains unclear whether and how increasing accuracy at initial staging might alter patient management and survival. It was impossible to determine whether PET-CT could replace any current imaging tests or should be used as an adjunct.

DWI-MRI has been insufficiently researched to answer questions of utility in RMS; the very limited evidence base for this is discussed elsewhere.<sup>40</sup>

## RECOMMENDATIONS FOR FURTHER RESEARCH

- ▶ A representative, unbiased and transparently selected cohort of patients (entering a treatment randomised controlled trial (RCT)) should be identified. All patients should be evaluated using PET-CT as an adjunct to conventional techniques at initial staging, treatment response and end of treatment.
- ▶ The protocol should specify interim data analysis, potentially enabling PET-CT to replace one or more conventional staging techniques or substantially modify treatment delivery by response assessment.
- ▶ Results should be fully reported and individual patient data made available.
- ▶ Methodology of the PET-CT process should be standardised and reported fully. This should include independent reading of scans by multiple assessors blinded to conventional imaging and clinical/histological results.
- ▶ Appropriate qualitative methodologies should be used to assess the additional burden of treatment to patients and healthcare system, and resource use prospectively evaluated.
- ▶ Further comparative research on DWI-MRI in RMS is needed; researchers using this technology in patients with RMS should be encouraged to publish case series in the first instance.

**Contributors** BP designed concept for study, wrote initial draft of protocol, supervised review, undertook analysis, reviewed and edited manuscript. GN contributed to protocol, screened and assessed all papers, developed and conducted data extraction, wrote initial and edited later drafts of manuscript. DF contributed to protocol, screened and assessed all papers, developed and conducted data extraction, reviewed and edited the manuscript. KLL designed and undertook the search strategy, managed the study database and reviewed and edited the manuscript. JC, MJ, SG, DL, HM and KM contributed to the protocol, provided clinical advice to the review, reviewed and edited the manuscript.

**Funding** This review was funded by the Children's Cancer and Leukaemia Group (UK).

**Competing interests** None.

**Provenance and peer review** Not commissioned; externally peer reviewed.

**Data sharing statement** No primary data were collected for this study. Full data extractions for all included studies and a full list of excluded studies are available on request from the authors.

**Open Access** This is an Open Access article distributed in accordance with the Creative Commons Attribution Non Commercial (CC BY-NC 4.0) license, which permits others to distribute, remix, adapt, build upon this work non-commercially, and license their derivative works on different terms, provided the original work is properly cited and the use is non-commercial. See: <http://creativecommons.org/licenses/by-nc/4.0/>

## REFERENCES

1. Ries LAG, Smith MA, Gurney JG, Linet M, Tamra T, Young JL, Bunin GR, eds. *Cancer incidence and survival among children and adolescents: United States SEER Program 1975–1995*. NIH Pub. No. 99-4649. Bethesda, MD: National Cancer Institute, 1999.



2. West Midlands Cancer Intelligence Unit. *Soft tissue sarcomas: incidence and survival rates in England*. The National Cancer Intelligence Network, 2011 (cited 04 March 2014). [http://www.ncin.org.uk/publications/data\\_briefings/soft\\_tissue\\_sarcoma](http://www.ncin.org.uk/publications/data_briefings/soft_tissue_sarcoma)
3. Chisholm JC, Marandet J, Rey A, *et al*. Prognostic factors after relapse in nonmetastatic rhabdomyosarcoma: a nomogram to better define patients who can be salvaged with further therapy. *J Clin Oncol* 2011;29:1319–25.
4. Oberlin O, Rey A, Lyden E, *et al*. Prognostic factors in metastatic rhabdomyosarcomas: results of a pooled analysis from United States and European cooperative groups. *J Clin Oncol* 2008;26:2384–9.
5. Weiss AR, Lyden ER, Anderson JR, *et al*. Histologic and clinical characteristics can guide staging evaluations for children and adolescents with rhabdomyosarcoma: a report from the Children's Oncology Group Soft Tissue Sarcoma Committee. *J Clin Oncol* 2013;31:3226–32.
6. Schoot RA, McHugh K, van Rijn RR, *et al*. Response assessment in pediatric rhabdomyosarcoma: can response evaluation criteria in solid tumors replace three-dimensional volume assessments? *Radiology* 2013;269:870–8.
7. Facey K, Bradbury I, Laking G, *et al*. Overview of the clinical effectiveness of positron emission tomography imaging in selected cancers. *Health Technol Assess* 2007;11:1–288.
8. Brush J, Boyd K, Chappell F, *et al*. The value of FDG positron emission tomography/computerised tomography (PET/CT) in pre-operative staging of colorectal cancer: a systematic review and economic evaluation. *Health Technol Assess* 2011;15:1–192.
9. Cooper KL, Meng Y, Harman S, *et al*. Positron emission tomography (PET) and magnetic resonance imaging (MRI) for the assessment of axillary lymph node metastases in early breast cancer: systematic review and economic evaluation. *Health Technol Assess* 2011;15:iii–iv, 1–134.
10. Bastiaannet E, Groen H, Jager PL, *et al*. The value of FDG-PET in the detection, grading and response to therapy of soft tissue and bone sarcomas: a systematic review and meta-analysis. *Cancer Treat Rev* 2004;30:83–101.
11. Institute for Quality and Efficiency in Health Care (Germany). *Positron emission tomography (PET) in bone and soft tissue tumors (Preliminary Report)*. Cologne, Germany: IQWiG, 2012.
12. Fayter D, Norman G, Phillips B, *et al*. A systematic review of the clinical effectiveness of advanced functional imaging assessment in children and young people with rhabdomyosarcoma. PROSPERO. 2013:CRD42013006128.
13. Maund E, Craig D, Suekarran S, *et al*. Management of frozen shoulder: a systematic review and cost-effectiveness analysis. *Health Technol Assess* 2012;16:1–264.
14. Norman G, Llewellyn A, Harden M, *et al*. Systematic review of the limited evidence base for treatments of Eustachian tube dysfunction: a health technology assessment. *Clin Otolaryngol* 2014;39:6–21.
15. Adams MC, Turkington TG, Wilson JM, *et al*. A systematic review of the factors affecting accuracy of SUV measurements. *AJR Am J Roentgenol* 2010;195:310–20.
16. Eugene T, Corradini N, Carlier T, *et al*. 18F-FDG-PET/CT in initial staging and assessment of early response to chemotherapy of pediatric rhabdomyosarcomas. *Nucl Med Commun* 2012;33:1089–95.
17. Dharmarajan KV, Wexler LH, Gavane S, *et al*. Positron emission tomography (PET) evaluation after initial chemotherapy and radiation therapy predicts local control in rhabdomyosarcoma. *Int J Radiat Oncol Biol Phys* 2012;84:996–1002.
18. Federico SM, Wu J, Spunt SL, *et al*. Comparison of PET–CT and conventional imaging in staging pediatric rhabdomyosarcoma. *Pediatr Blood Cancer* 2012;60:1128–34.
19. Tateishi U, Hosono A, Makimoto A, *et al*. Comparative study of FDG PET/CT and conventional imaging in the staging of rhabdomyosarcoma. *Ann Nucl Med* 2009;23:155–61.
20. Volker T, Denecke T, Steffen I, *et al*. Positron emission tomography for staging of pediatric sarcoma patients: results of a prospective multicenter trial. *J Clin Oncol* 2007;25:5435–41.
21. Ricard F, Cimorelli S, Deshayes E, *et al*. Additional benefit of F-18 FDG PET/CT in the staging and follow-up of pediatric rhabdomyosarcoma. *Clin Nucl Med* 2011;36:672–7.
22. Baum SH, Fruhwald M, Rahbar K, *et al*. Contribution of PET/CT to prediction of outcome in children and young adults with rhabdomyosarcoma. *J Nucl Med* 2011;52:1535–40.
23. Klem ML, Grewal RK, Wexler LH, *et al*. PET for staging in rhabdomyosarcoma: an evaluation of PET as an adjunct to current staging tools. *J Pediatr Hematol Oncol* 2007;29:9–14.
24. Eugene T, Ansquer C, Oudoux A, *et al*. FDG PET/CT in initial staging and early response to chemotherapy assessment of paediatric rhabdomyosarcomas. *Medecine Nucleaire* 2010;34:655–63.
25. Dharmarajan KV, Wexler LH, Tom A, *et al*. Positron emission tomography (PET) response to initial chemotherapy and radiation therapy (RT) predicts local control in rhabdomyosarcoma. *Int J Radiat Oncol Biol Phys* 2011;1:S116.
26. Ricard F, Cimorelli S, Deshayes E, *et al*. Utility of FDG PET/CT in childhood rhabdomyosarcoma. *Eur J Nucl Med Mol Imaging* 2010;37:S443.
27. McCarville B, Krasin M, Spunt S, *et al*. PET/CT in pediatric rhabdomyosarcoma. *Pediatr Radiol* 2011;41:S272.
28. Tateishi U, Yamaguchi U, Seki K, *et al*. Bone and soft-tissue sarcoma: preoperative staging with fluorine 18 fluorodeoxyglucose PET/CT and conventional imaging. *Radiology* 2007;245:839–47.
29. Krasin M, Hua C, Spunt SL, *et al*. FDG-PET/CT prior or subsequent to radiation is a poor predictor of local outcome in patients with group III rhabdomyosarcoma. *Int J Radiat Oncol Biol Phys* 2011;1:S116.
30. Federico S, McCarville B, Spunt S, *et al*. Comparison of PET-CT and conventional imaging in staging pediatric rhabdomyosarcoma. *Pediatr Blood Cancer* 2012;58:1018.
31. Nguyen JQ, Davis K, Mittra ES, *et al*. Clinical utility of 18F FDG PET/CT and 99mTc MDP bone scintigraphy in patients with Ewings sarcoma and other sarcomas. *Clin Nucl Med* 2011;36:620.
32. Dziuk M, Raciborska A, Bilska K, *et al*. The value of FDG PET-CT scanning in restaging of the sarcoma in children. *Eur J Nucl Med Mol Imaging* 2010;37:S252.
33. Abdel Razek AAK, Gaballa G, Elhawarey G, *et al*. Characterization of pediatric head and neck masses with diffusion-weighted MR imaging. *Eur Radiol* 2009;19:201–8.
34. Lope LA, Hutcheson KA, Khademan Z. Diffusion weighted imaging in the analysis of pediatric orbital tumors. *J AAPOS* 2009;13:e7.
35. Humphries PD, Sebire NJ, Siegel MJ, *et al*. Tumors in pediatric patients at diffusion-weighted MR imaging: apparent diffusion coefficient and tumor cellularity. *Radiology* 2007;245:848–54.
36. Kocaoglu M, Bulakbasi N, Sanal HT, *et al*. Pediatric abdominal masses: diagnostic accuracy of diffusion weighted MRI. *Magn Reson Imaging* 2010;28:629–36.
37. Neubauer H, Evangelista L, Hassold N, *et al*. Diffusion-weighted MRI for detection and differentiation of musculoskeletal tumorous and tumor-like lesions in pediatric patients. *World J Pediatr* 2012;8:342–9.
38. Oka K, Yakushiji T, Sato H, *et al*. Ability of diffusion-weighted imaging for the differential diagnosis between chronic expanding hematomas and malignant soft tissue tumors. *J Magn Reson Imaging* 2008;28:1195–200.
39. Roshdy N, Shahin M, Kishk H, *et al*. MRI in diagnosis of orbital masses. *Curr Eye Res* 2010;35:986–91.
40. Norman G, Fayter D, Lewis-Light K, *et al*. Mind the gap: extent of use of diffusion-weighted MRI in children with rhabdomyosarcoma. *Pediatric Radiology* [Epub ahead of print Sept 2014]. doi:0.1007/s00247-014-3120-z.
41. Hayes-Jordan A, Andrassy R. Rhabdomyosarcoma in children. *Curr Opin Pediatr* 2009;21:373–8.
42. Phillips B, Stewart LA, Sutton AJ. 'Cross hairs' plots for diagnostic meta-analysis. *Res Synth Methods* 2011;1:308–15.
43. Quartuccio N, Treglia G, Salsano M, *et al*. The role of Fluorine-18-Fluorodeoxyglucose positron emission tomography in staging and restaging of patients with osteosarcoma. *Radiol Oncol* 2013;47:97–102.
44. Barger RL, Nandalur KR. Diagnostic performance of dual-time 18F-FDG PET in the diagnosis of pulmonary nodules: a meta-analysis. *Acad Radiol* 2012;19:153–8.