

Proof of concept: liver splitting during normothermic machine perfusion

Stephenson, Barney; Bonney, Glenn; Laing, Richard; Bhogal, Ricky; Marcon, Francesca; Neil, Desley; Perera, M Thamara P R; Afford, Simon; Mergental, Hynek; Mirza, Darius F

DOI:

[10.1093/jscr/rjx218](https://doi.org/10.1093/jscr/rjx218)

License:

Creative Commons: Attribution (CC BY)

Document Version

Publisher's PDF, also known as Version of record

Citation for published version (Harvard):

Stephenson, B, Bonney, G, Laing, R, Bhogal, R, Marcon, F, Neil, D, Perera, MTPR, Afford, S, Mergental, H & Mirza, DF 2018, 'Proof of concept: liver splitting during normothermic machine perfusion', *Journal of Surgical Case Reports*, vol. 3, pp. 1-6. <https://doi.org/10.1093/jscr/rjx218>

[Link to publication on Research at Birmingham portal](#)

General rights

Unless a licence is specified above, all rights (including copyright and moral rights) in this document are retained by the authors and/or the copyright holders. The express permission of the copyright holder must be obtained for any use of this material other than for purposes permitted by law.

- Users may freely distribute the URL that is used to identify this publication.
- Users may download and/or print one copy of the publication from the University of Birmingham research portal for the purpose of private study or non-commercial research.
- User may use extracts from the document in line with the concept of 'fair dealing' under the Copyright, Designs and Patents Act 1988 (?)
- Users may not further distribute the material nor use it for the purposes of commercial gain.

Where a licence is displayed above, please note the terms and conditions of the licence govern your use of this document.

When citing, please reference the published version.

Take down policy

While the University of Birmingham exercises care and attention in making items available there are rare occasions when an item has been uploaded in error or has been deemed to be commercially or otherwise sensitive.

If you believe that this is the case for this document, please contact UBIRA@lists.bham.ac.uk providing details and we will remove access to the work immediately and investigate.

INNOVATION IN SURGERY

Proof of concept: liver splitting during normothermic machine perfusion

Barney T. F. Stephenson¹, Glenn K. Bonney², Richard W. Laing¹,
Ricky H. Bhogal¹, Francesca Marcon¹, Desley A. H. Neil¹, M. Thamara
P. R. Perera², Simon C. Afford¹, Hynek Mergental², and Darius F. Mirza^{2,*}

¹NIHR Birmingham Liver Biomedical Research Unit and Centre for Liver Research, University of Birmingham, Edgbaston, Birmingham B15 2TT, UK and ²The Liver Unit, Queen Elizabeth Hospital, University Hospitals Birmingham NHS Foundation Trust, Birmingham B15 2GW, UK

*Correspondence address. The Liver Unit, Queen Elizabeth Hospital, University Hospitals Birmingham NHS Foundation Trust, Mindelsohn Way, Edgbaston, Birmingham B15 2GW, UK. Tel: +44-121-371-4638; Fax: +44-121-414-1833; Email: Darius.Mirza@uhb.nhs.uk

Abstract

Introduction: Despite utilizing extended criteria donors, there remains a shortage of livers for transplantation. No data exists on splitting donor livers with concurrent NMP-L.

Methods: A liver recovered from a donor after circulatory death was subjected to NMP-L using a red cell based fluid. During NMP-L, a 'classical' left lateral + right trisegmentectomy split was performed using an integrated bipolar/ultrasonic device. After splitting, blood flow was confirmed using Doppler ultrasound in each lobe.

Results: Prior to splitting, flow rates were maintained physiologically. Lactate decreased from 13.9 to 3.0 mmol/L. Lactate before and after splitting were similar in the hepatic arteries, portal veins and IVC. Doppler ultrasound demonstrated arterial and venous waveforms in both lobes after splitting.

Conclusions: 'Classical' liver splitting during NMP-L is feasible, maintaining viability of both lobes. Establishing this procedure may attenuate cold ischaemic injury, allow pre-implantation monitoring of both grafts and facilitate logistics of transplanting two grafts.

INTRODUCTION

Each year 15% of patients on the UK liver transplant waiting list either die or been removed [1]. One strategy to increase organ availability is splitting, performed either *in situ* or *ex situ*. The most common approach is the 'classical' left lateral + right trisegmentectomy split. The less frequently performed full left-right split can provide livers for two adults but this is technically complex and questions remain over vascular and biliary outcomes [2].

Normothermic machine perfusion of the liver (NMP-L) was developed to attenuate IRI and improve organ utilization: early

data validated by transplantation [3, 4] are encouraging. Here, we report viability testing and resuscitation of a donor liver followed by splitting with concurrent NMP-L.

CASE REPORT

Donor

A 69-year-old female DCD liver, BMI 34.3 kg/m², DRI 3.053, with a hypoxic brain injury and a 7-day ITU admission, was initially accepted for transplantation. Withdrawal of life-sustaining

Received: September 2, 2017. Accepted: March 14, 2018

Published by Oxford University Press and JSCR Publishing Ltd. All rights reserved. © The Author 2018.

This is an Open Access article distributed under the terms of the Creative Commons Attribution License (<http://creativecommons.org/licenses/by/4.0/>), which permits unrestricted re-use, distribution, and reproduction in any medium, provided the original work is properly cited.

treatment was conducted according to UK standard practice and 34 min later dual arterial and porto-venous perfusion commenced with 4°C UW solution, using the super-rapid technique. The liver was mildly steatotic with an iatrogenic 2.5 cm left lobe laceration and atherosclerotic arteries.

CIT was 9 h 43 min. It was subsequently declined for transplantation and subjected to NMP-L. The donor consented to research and NMP-L was approved by London-Surrey Borders National Research Ethics Service committee (13/LO/1928).

NMP-L

The liver was prepared for modified piggyback transplantation. NMP-L commenced with a packed red cell (PRC) based fluid at 37°C using the Liver Assist device (Organ Assist, The Netherlands) via hepatic artery and portal vein cannulae. Oxygenated pulsatile flow (pressure 50 mmHg) and non-pulsatile flow (pressure 10 mmHg) perfused the liver via hepatic artery and portal vein, respectively, before recirculating via the open circuit reservoir.

During NMP-L, flow parameters, blood gases and bile production were assessed every 30 min. Homogenous perfusion, stable flow parameters, lactate < 2.0 mmol/L and evidence of bile production after 2 h fulfilled criteria for viability.

Splitting

'Classical' left lateral + right trisegmentectomy split was performed with an integrated bipolar/ultrasonic device (Thunderbeat, Olympus, UK) for dissection with simultaneous ligation. Splitting was conducted in the reservoir with concurrent NMP-L throughout (Fig. 1A and B, and video), maintaining inflow and outflow for both 'grafts'.

Flow parameters and perfusate analysis were recorded throughout splitting from left and right hepatic arteries, portal veins and IVC. Post-procedure blood flow was confirmed using Doppler ultrasound (CX50 CompactXtreme, Philips, The Netherlands), in each lobe.

Histology

Specimens taken 3 hourly and on completion of NMP-L from each lobe were examined by H&E and PAS staining. Blinded assessment was performed by a pathologist.

RESULTS

Pre-splitting

The liver weighed 1650 g. Duration of pre-splitting NMP-L was 6 h 28 min. Commencing NMP-L, arterial and portal venous flow rates were 116 and 630 mL/min, respectively, reaching 573 and 1500 mL/min after 3 h (Fig. 2A); physiological pressures were maintained. Vascular resistance remained low. Initial temperature was 26°C, reaching 36°C after 47 min. Prior to NMP-L, lactate concentration was > 20.0 mmol/L and after 2 h lactate was 1.0 mmol/L (Fig. 2B), with 11 g of bile being excreted (Fig. 2C).

Parenchymal transection

Duration of splitting with concurrent NMP-L was 71 min (total duration 8 h 22 min). Haemostasis was maintained, no additional PRC were required, suction devices were not used.

After parenchymal splitting and maintaining differential pressures (median 54 [54–55] mmHg), total hepatic arterial flow remained just below pre-hilar rates (median 429 [424–450] mL/min). Total portal venous flow rate increased to near pre-splitting rates (median 1250 [1230–60] mL/min) whilst maintaining physiological pressures (median 9 [8–10] mmHg).

Post-hilar phase lactates were similar in both hepatic arteries, portal veins and IVC (Table 1). Post-parenchymal phase lactate was unchanged. IVC Lactate increased by 0.3 mmol/L compared to the pre-hilar phase. Bile production continued throughout. Doppler ultrasound demonstrated expected hepatic arterial, portal venous and IVC waveforms in both lobes after splitting (Fig. 3).

Histology

Moderate sinusoidal vasodilatation was noted throughout although milder post-splitting (Fig. 4A, C, E and G). There were no necrotic hepatocytes post-splitting (Fig. 4G). Macrovesicular steatosis was low (< 10%) pre-NMP-L (Fig. 4A) and remained unchanged (Fig. 4G). There was no intrahepatic bile duct injury. The trend was for increasing PAS staining over time (Fig. 4B, D, F and H).

DISCUSSION

This is the first study demonstrating that splitting a liver with concurrent NMP-L throughout is feasible and viability is maintained.

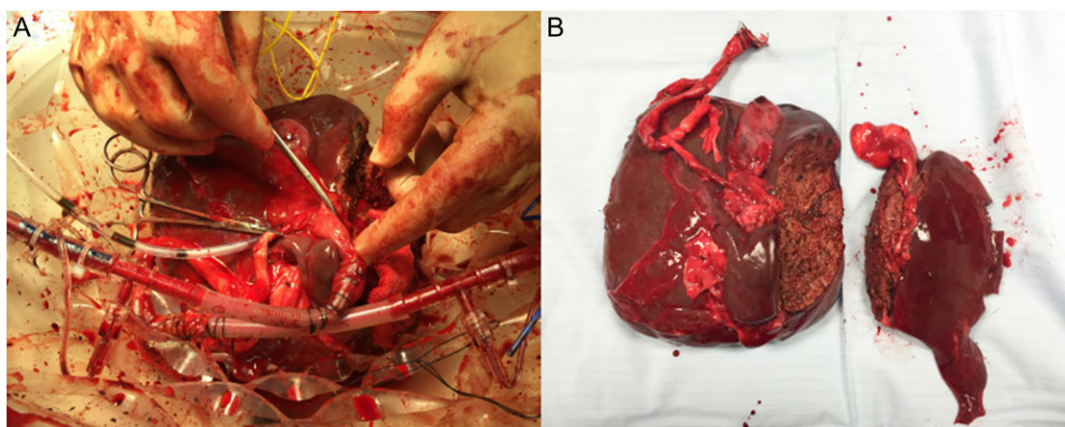

Figure 1: Splitting of DCD liver with concurrent NMP-L. (A) Appearance of the right lobe of liver after parenchymal transection whilst continuing NMP-L. (B) Appearance of liver lobes on completion of splitting and NMP-L.

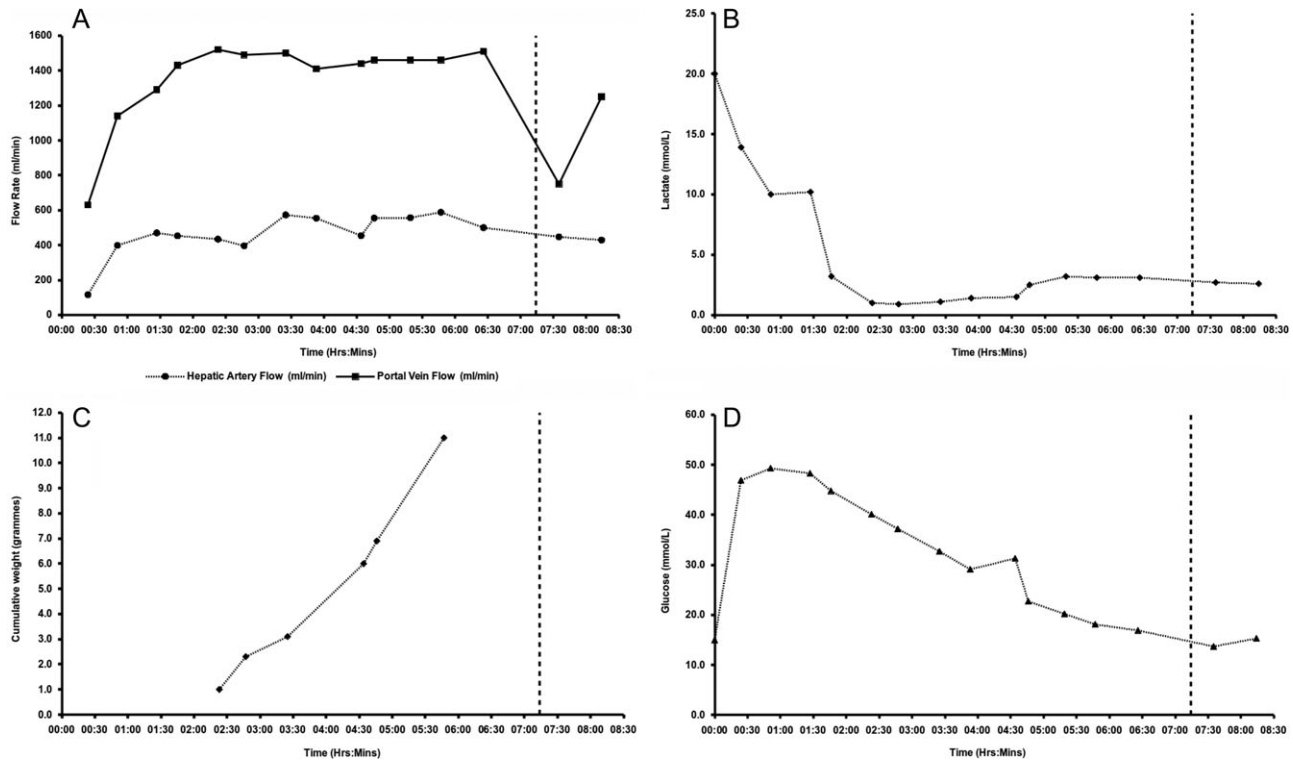

Figure 2: Characteristics of the liver subjected to NMP-L prior to splitting. (A) Hepatic arterial and portal venous flow rates; (B) lactate concentrations; (C) cumulative bile production; and (D) glucose concentrations.

Table 1 Table of flow rates and blood gas results prior to, during and after completion of splitting with concurrent NMP-L.

	Pre-parenchymal, post-hilar dissection					Post-parenchymal Transection				
	Left		Right		IVC	Left		Right		IVC
	HA	PV	HA	PV		HA	PV	HA	PV	
pH	7.439	7.432	7.442	7.448	7.387	7.416	7.405	7.439	7.403	7.369
pCO ₂ (kPa)	4.04	4.22	4.10	4.06	4.83	3.96	4.29	3.74	4.32	4.93
pO ₂ (kPa)	10.07	6.80	9.47	7.02	4.67	7.94	5.83	10.21	6.28	3.48
BE (mmol/L)	-3.6	-3.2	-3.1	-2.9	-3.3	-5.2	-4.5	-4.9	-4.4	-4.0
HCO ₃ ⁻ (mmol/L)	20.0	20.6	20.5	20.6	21.3	18.7	19.7	18.6	19.8	20.9
tHb (g/L)	76.5	78.2	76.7	77.5	81.0	78.1	78.4	79.5	79.0	76.1
Hct (%)	17.2	17.6	17.6	17.4	18.3	16.6	17.0	16.8	17.0	16.8
Glucose (mmol/L)	13.7	14.0	14.1	13.8	14.4	15.3	15.8	16.6	15.8	15.6
Lactate (mmol/L)	2.7	2.7	2.8	2.6	2.6	2.6	2.7	2.8	2.7	2.9

Furthermore, this has been achieved in a liver unsuitable for transplantation. No studies to date have investigated liver splitting with concurrent NMP-L throughout splitting using either normothermic, subnormothermic or hypothermic strategies.

This technique presents advantages over existing methods. There is no increasing temperature and rewarming under ischaemic conditions seen with cold *ex situ* splitting. Whilst possible during *in situ* splitting, concurrent NMP-L provides *ex situ* direct visualization of perfused segments. Throughout splitting the cut surface can be inspected and vessels ligated to ensure haemostasis. Continuation of NMP-L permits continuous viability assessment. This may contribute to recipient selection, aid informed decision-making and facilitate logistics of transplanting two grafts by preventing long CIT. We have shown that *ex situ* splitting is feasible in ECD livers performed

in combination with NMP-L, and results in pre-transplant biochemical, histological and Doppler findings that are compatible with transplantation.

Liver splitting during NMP-L has been described using the OrganOx[®] metra[™] device. Due to the closed circuit, a hanging procedure was implemented to facilitate dissection whilst minimizing fluid loss from the cut surface. Here perfusion was paused for 6 min to separate the grafts and yielded only an extended right segment still perfused [5]. Specific advantages of an open circuit include: superior manipulation; reduced risk of compromised flow; potential to perform and assess integrity of vascular reconstruction: the ability to perform the complete splitting procedure with concurrent NMP-L.

Ex situ splitting with NMP-L allows exploration of splitting ECD livers and may increase the donor pool enabling two recipients to

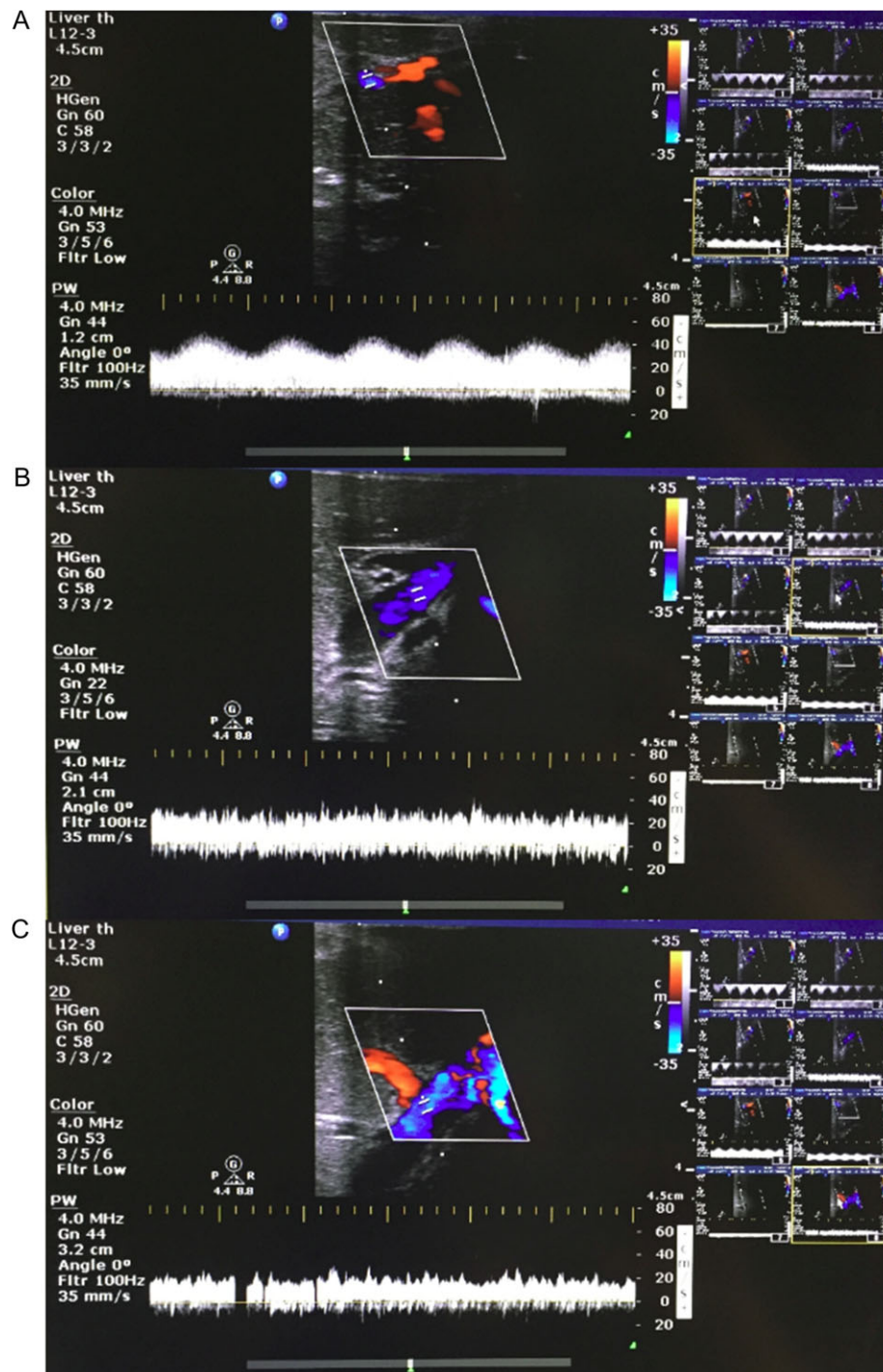

Figure 3: Representative Doppler ultrasound images of parenchyma from liver split with concurrent NMP-L. (A) Hepatic arteriolar waveform; (B) portal venous waveform; and (C) hepatic venous waveform.

be transplanted from a single donor, it could also facilitate training in liver splitting and provide controls for research.

Classical left lateral + right trisegmentectomy liver splitting with concurrent NMP-L is feasible, maintaining viability of both lobes, combining 'normal' physiological conditions and reduced CIT with the ease of *ex situ* splitting, without impacting on organ retrieval. Future work will allow improved monitoring and facilitate logistics.

ACKNOWLEDGEMENTS

We gratefully acknowledge the expertise and support of the liver transplant and retrieval surgeons (Professor Paolo Muiesan, Mr John Isaac, Mr Robert Sutcliffe, Mr Ravi Marudanayangam, Mr Keith Roberts), theatre and clinical laboratory teams, microbiologists at the Queen Elizabeth Hospital Birmingham and Bridget Gunson (NIHR Birmingham Liver Biomedical Research Unit and Centre for Liver Research), without whose support this project

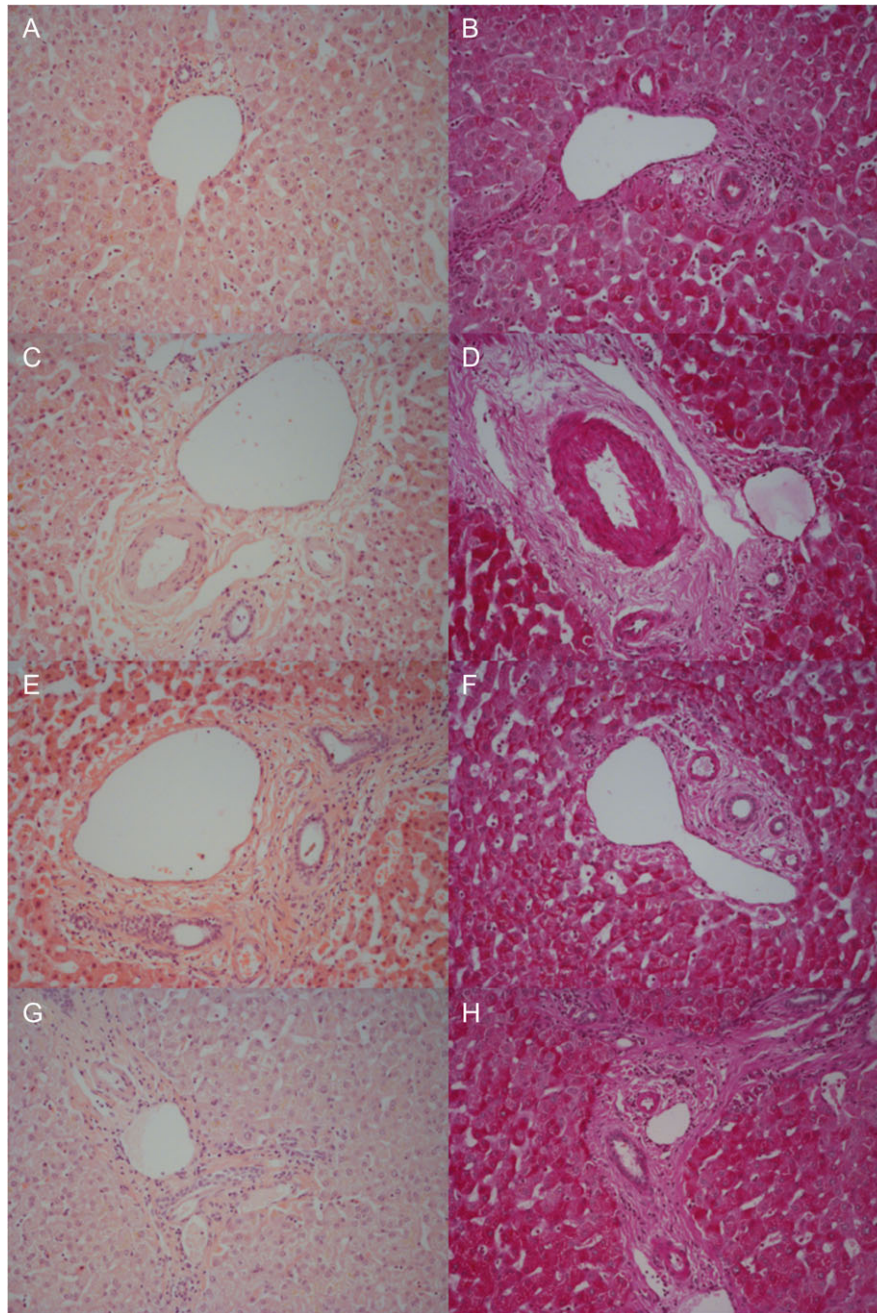

Figure 4: Representative histological samples to assess architectural integrity and necrosis by H&E staining (A, C, E, G) as well as glycogen content using Periodic acid-Schiff staining (B, D, F, H). Samples taken prior to commencement of NMP-L (A, B), after 3 h of NMP-L (C, D), after 6 h of NMP-L (E, F) and after parenchymal splitting with concurrent NMP-L (G, H).

would not have been possible. Finally, we would like to thank our organ donors, their families and the NHSBT network for allowing us to perform this work.

CONFLICT OF INTEREST STATEMENT

There are no conflicts of interest declared.

GRANTS AND FINANCIAL SUPPORT

Barney Stephenson and the consumable perfusion kit was funded by the Medical Research Council. Other consumables

were funded by the NIHR Birmingham Liver BRU, the Queen Elizabeth Hospital Birmingham Charities and The Liver Foundation. The normothermic liver perfusion machine was on loan from Organ Assist b.v., The Netherlands.

REFERENCES

1. NHSBT—ODT Clinical Site—Annual Activity Report. <http://www.odt.nhs.uk/uk-transplant-registry/annual-activity-report/>. (accessed April 2017).
2. Zambelli M, Andorno E, De Carlis L, Rossi G, Cillo U, De Feo T, et al. Full-right-full-left split liver transplantation: the

- retrospective analysis of an early multicenter experience including graft sharing: full-right-full-left SLT. *Am J Transplant* 2012;12:2198–210. Aug.
3. Perera T, Mergental H, Stephenson B, Roll GR, Cilliers H, Liang R, et al. First human liver transplantation using a marginal allograft resuscitated by normothermic machine perfusion. *Liver Transpl* 2016;22:120–4. Jan.
 4. Mergental H, Perera MTPR, Laing RW, Muiesan P, Isaac JR, Smith A, et al. Transplantation of declined liver allografts following normothermic ex-situ evaluation. *Am J Transplant* 2016;16:3235–45. Nov.
 5. Brockmann JG, Vogel T, Coussios C, Friend PJ. Liver splitting during normothermic organ preservation. *Liver Transpl* 2017; 23:701–6. May.