

# Endoscopic findings of checkpoint inhibitor-induced ileitis with use of the latest advanced endoscopic optical diagnosis

Smith, Samuel; Zardo , Davide ; Cannatelli, Rosanna; Stevens , Neil; Iacucci, Marietta

DOI:

[10.1016/j.vgie.2018.11.005](https://doi.org/10.1016/j.vgie.2018.11.005)

License:

Creative Commons: Attribution-NonCommercial-NoDerivs (CC BY-NC-ND)

*Document Version*

Publisher's PDF, also known as Version of record

*Citation for published version (Harvard):*

Smith, S, Zardo , D, Cannatelli, R, Stevens , N & Iacucci, M 2019, 'Endoscopic findings of checkpoint inhibitor-induced ileitis with use of the latest advanced endoscopic optical diagnosis: near-focus narrow-band imaging', *Video Journal and Encyclopedia of GI Endoscopy*, vol. 4, no. 3, pp. 133-135.  
<https://doi.org/10.1016/j.vgie.2018.11.005>

[Link to publication on Research at Birmingham portal](#)

## **Publisher Rights Statement:**

Checked for eligibility: 15/10/2019

## **General rights**

Unless a licence is specified above, all rights (including copyright and moral rights) in this document are retained by the authors and/or the copyright holders. The express permission of the copyright holder must be obtained for any use of this material other than for purposes permitted by law.

- Users may freely distribute the URL that is used to identify this publication.
- Users may download and/or print one copy of the publication from the University of Birmingham research portal for the purpose of private study or non-commercial research.
- User may use extracts from the document in line with the concept of 'fair dealing' under the Copyright, Designs and Patents Act 1988 (?)
- Users may not further distribute the material nor use it for the purposes of commercial gain.

Where a licence is displayed above, please note the terms and conditions of the licence govern your use of this document.

When citing, please reference the published version.

## **Take down policy**

While the University of Birmingham exercises care and attention in making items available there are rare occasions when an item has been uploaded in error or has been deemed to be commercially or otherwise sensitive.

If you believe that this is the case for this document, please contact [UBIRA@lists.bham.ac.uk](mailto:UBIRA@lists.bham.ac.uk) providing details and we will remove access to the work immediately and investigate.

## Endoscopic findings of checkpoint inhibitor–induced ileitis with use of the latest advanced endoscopic optical diagnosis: near-focus narrow-band imaging

Samuel C. L. Smith, MBChB,<sup>1</sup> Davide Zardo, MD,<sup>2</sup> Rosanna Cannatelli, MD,<sup>1</sup> Neil Stevens, PhD,<sup>2</sup> Marietta Iacucci, MD, PhD<sup>1,3</sup>

Cancer immunotherapy with the use of checkpoint inhibitors, ipilimumab (anti-cytotoxic T lymphocyte antigen) or nivolumab, pembrolizumab, and atezolizumab (anti-programmed death-1) may induce colitis, an increasingly

recognized immune-mediated adverse event (IrAE). The spectrum of endoscopic findings at colonoscopy has not been defined comprehensively; Crohn's-like and ulcerative colitis-like changes have been described.<sup>1,2</sup> Colitis is most



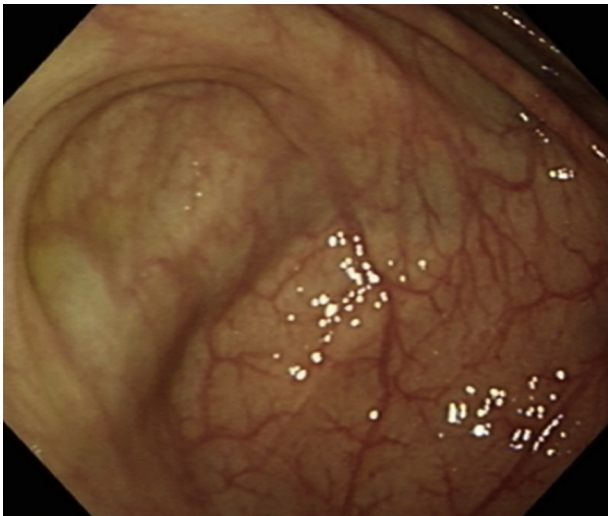

**Figure 1.** Normal appearance of the cecum under high-definition white-light endoscopy.



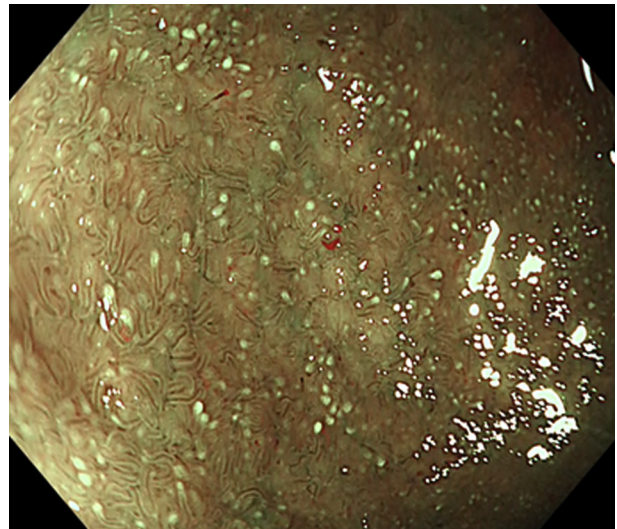

**Figure 3.** Narrow-band image easily showing microerosions and hypertrophy of the villi.



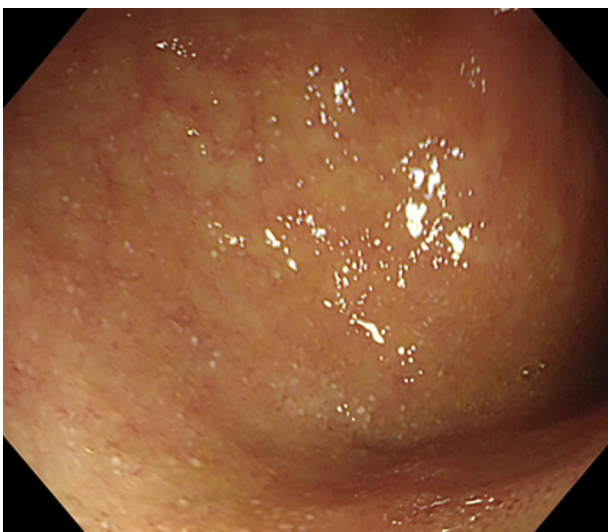

**Figure 2.** High-definition white-light colonoscopic view showing granular and nonspecific appearances of the ileal mucosa.



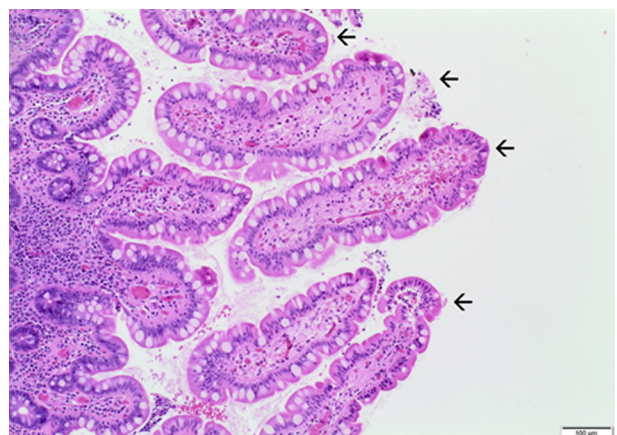

**Figure 4.** Biopsy specimens from the ileum showing congested and edematous villi with otherwise preserved architecture (H&E, orig. mag. ×100).



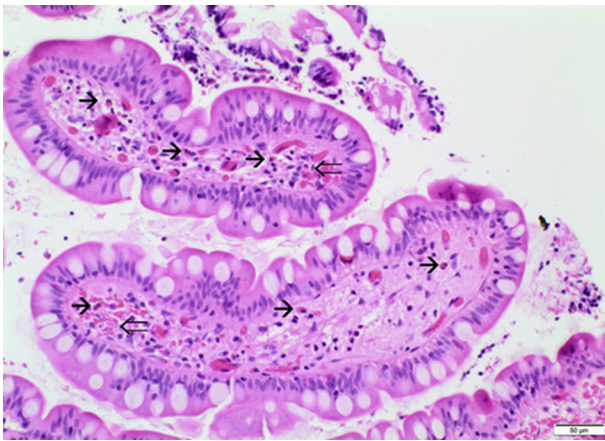

**Figure 5.** Biopsy specimens from the ileum showing edematous villi with extravasated red blood cells ( $\Rightarrow$ ) and scattered eosinophils ( $\rightarrow$ ) (H&E, orig. mag.  $\times 200$ ).

commonly described, although ileoscopy is not always conducted. IrAEs are more common with ipilimumab than with anti-PD1 monoclonal antibodies, although increasingly, patients are being exposed to a combination or sequential use of both classes of immunotherapy.

We report a patient presenting with diarrhea after treatment with ipilimumab and nivolumab with subtle ileal changes visible only by electronic virtual chromoendoscopy after white-light endoscopy did not detect abnormalities (Video 1, available online at [www.VideoGIE.org](http://www.VideoGIE.org)).

A 44-year-old woman with metastatic melanoma, treated with intravenous nivolumab 1 mg/kg and intravenous ipilimumab 3 mg/kg weekly, developed diarrhea. Flexible sigmoidoscopy showed macroscopically normal tissues, but biopsy specimens demonstrated apoptotic nuclear debris in the superficial lamina propria. She was treated for immune-related colitis with oral prednisolone (1 mg/kg), but when she was weaned from the prednisolone, her diarrhea worsened, with watery stools (up to 7 per day) requiring hospital admission. A repeated colonoscopy showed a normal colon with no perceptible changes under high-definition white-light endoscopy and narrow-band imaging (Olympus Evis Lucera Elite CB290 series; Tokyo, Japan) (Fig. 1). Further examination of the terminal ileum with narrow-band imaging (with and without near focus) revealed mild to moderate ileitis with microerosions and hypertrophy of villi for at least 30 cm (Figs. 2 and 3).

Biopsy specimens from the ileum and colon showed mild edema, congestion of villi with patchy borderline increase in eosinophils within the lamina propria, and prominent Peyer's patches in the terminal ileum (Figs. 4 and 5). A mild increase in eosinophils in cecal biopsies may represent checkpoint inhibitor microscopic colitis (Fig. 6). These abnormalities were distinct and different from a Crohn's disease-like appearance of the distal ileum.

Nivolumab is an anti-PD1 antibody and is a checkpoint inhibitor. A case series of 20 patients with immune-mediated



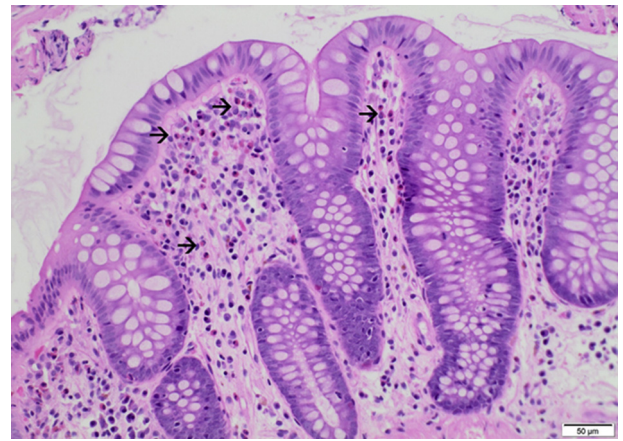

**Figure 6.** Biopsy specimens from the cecum showing a mild increase in eosinophils ( $\rightarrow$ ) (H&E, orig. mag.  $\times 200$ ).

gastroenterocolitis associated with PD-1 inhibitors summarizes the endoscopic findings that can be encountered.<sup>3</sup> Endoscopic features may include normal mucosa, mild erythema, focal erosions, congested/granular mucosa, and ulceration. These features can be patchy, with apparent distal sparing of the disease. Two patients from the case series had ileitis without colonic involvement.<sup>3</sup> It has been suggested that checkpoint-inhibitor colitis may represent a distinct type of inflammatory bowel disease; Bertha et al<sup>4</sup> described a case of ipilimumab-induced colitis transforming into a Crohn's colitis-like phenotype with severe deep ulceration and skip lesions. Although the endoscopic and clinical features may be similar to those of inflammatory bowel disease, there are key differences histologically, with an acute inflammatory histologic profile associated more with checkpoint-inhibitor-associated colitis.<sup>3</sup> As in our case, although the ileum was involved, the histologic appearance was not consistent with Crohn's disease. The endoscopic appearance of the ileum did not have aphthous ulcers, linear ulcers, cobblestoning, or vascular pattern changes.

Diarrhea and colitis can be delayed after checkpoint inhibitor treatment; therefore, a low index of suspicion should be maintained.<sup>2</sup> Endoscopic assessment can help predict response to treatment because the presence of ulcerations predicts a poor response to steroids.<sup>5</sup> Although limited examinations with rectosigmoidoscopy may allow endoscopic assessment and biopsies with less-intensive bowel preparation, clinicians need to be mindful of not missing cases of ileitis without colonic involvement. This case illustrates the importance of using advanced endoscopic imaging with electronic chromoendoscopy and thorough colonoscopic examination of patients with suspected GI side effects as an IrAE, including ileal intubation to enhance mucosal abnormalities allowing targeted biopsies. We have shown that the endoscopic changes may be subtle and appear different from those of Crohn's disease.



## DISCLOSURE

*Dr Iacucci is the recipient of research grants from Pentax, Olympus, and Fujifilm. All other authors disclosed no financial relationships relevant to this publication.*

*Abbreviation: IrAE, immune-mediated adverse event.*

## REFERENCES

1. Johnston RL, Lutzky J, Chodhry A, et al. Cytotoxic T-lymphocyte-associated antigen 4 antibody-induced colitis and its management with infliximab. *Dig Dis Sci* 2008;54:2538.
2. Prioux-Klotz C, Dior M, Damotte D, et al. Immune checkpoint inhibitor-induced colitis: diagnosis and management. *Target Oncol* 2017;12:301-8.

3. Gonzalez RS, Salaria SN, Bohannon CD, et al. PD-1 inhibitor gastroenterocolitis: case series and appraisal of 'immunomodulatory gastroenterocolitis'. *Histopathology* 2017;70:558-67.
4. Bertha M, Bellaguara E, Kuzel T, et al. Checkpoint inhibitor-induced colitis: a new type of inflammatory bowel disease? *ACG Case Rep J* 2017;4:e112.
5. Jain A, Lipson EJ, Sharfman WH, et al. Colonic ulcerations may predict steroid-refractory course in patients with ipilimumab-mediated enterocolitis. *World J Gastroenterol* 2017;23:2023-8.

Institute of Translational Medicine, University of Birmingham (1), University Hospitals Birmingham NHS Foundation Trust (2), NIHR Birmingham Biomedical Research Centre, University of Birmingham (3), Birmingham, UK.

Copyright © 2018 American Society for Gastrointestinal Endoscopy. Published by Elsevier Inc. This is an open access article under the CC BY-NC-ND license (<http://creativecommons.org/licenses/by-nc-nd/4.0/>).

<https://doi.org/10.1016/j.vgie.2018.11.005>

**Read Articles in Press Online Today!**  
**Visit [www.videogie.org](http://www.videogie.org)**

*VideoGIE* posts in-press articles online in advance of their appearance in a monthly edition of the journal. These articles are available on the *VideoGIE* website by clicking on the "Articles in Press" tab. Articles in Press represent the final edited text of articles that are accepted for publication but not yet scheduled to appear in a specific issue. They are considered officially published as of the date of Web publication, which means readers can access the information and authors can cite the research months prior to its availability in an issue. To cite Articles in Press, include the journal title, year, and the article's Digital Object Identifier (DOI), located in the article footnote. Visit the website today to stay current on the latest research in the field of gastrointestinal endoscopy.