

# High-resolution contrast-enhanced micro-computed tomography to identify the cardiac conduction system in congenitally malformed hearts

Stephenson, Robert S; Jones, Caroline B; Guerrero, Rafael; Zhao, Jichao; Anderson, Robert H; Jarvis, Jonathan C

DOI:

[10.1016/j.jcmg.2018.05.016](https://doi.org/10.1016/j.jcmg.2018.05.016)

License:

Creative Commons: Attribution-NonCommercial-NoDerivs (CC BY-NC-ND)

*Document Version*

Publisher's PDF, also known as Version of record

*Citation for published version (Harvard):*

Stephenson, RS, Jones, CB, Guerrero, R, Zhao, J, Anderson, RH & Jarvis, JC 2018, 'High-resolution contrast-enhanced micro-computed tomography to identify the cardiac conduction system in congenitally malformed hearts: valuable insight from a hospital archive', *JACC: Cardiovascular Imaging*, vol. 11, no. 11, pp. 1706-1712. <https://doi.org/10.1016/j.jcmg.2018.05.016>

[Link to publication on Research at Birmingham portal](#)

## General rights

Unless a licence is specified above, all rights (including copyright and moral rights) in this document are retained by the authors and/or the copyright holders. The express permission of the copyright holder must be obtained for any use of this material other than for purposes permitted by law.

- Users may freely distribute the URL that is used to identify this publication.
- Users may download and/or print one copy of the publication from the University of Birmingham research portal for the purpose of private study or non-commercial research.
- User may use extracts from the document in line with the concept of 'fair dealing' under the Copyright, Designs and Patents Act 1988 (?)
- Users may not further distribute the material nor use it for the purposes of commercial gain.

Where a licence is displayed above, please note the terms and conditions of the licence govern your use of this document.

When citing, please reference the published version.

## Take down policy

While the University of Birmingham exercises care and attention in making items available there are rare occasions when an item has been uploaded in error or has been deemed to be commercially or otherwise sensitive.

If you believe that this is the case for this document, please contact [UBIRA@lists.bham.ac.uk](mailto:UBIRA@lists.bham.ac.uk) providing details and we will remove access to the work immediately and investigate.



## IMAGING VIGNETTE

# High-Resolution Contrast-Enhanced Micro-Computed Tomography to Identify the Cardiac Conduction System in Congenitally Malformed Hearts



## Valuable Insight From a Hospital Archive

Robert S. Stephenson, PhD,<sup>a,b</sup> Caroline B. Jones, MBBS,<sup>c</sup> Rafael Guerrero, MD,<sup>c</sup> Jichao Zhao, PhD,<sup>d</sup> Robert H. Anderson, PhD,<sup>e</sup> Jonathan C. Jarvis, PhD<sup>b</sup>

**WE OBTAINED NATIONAL HEALTH SERVICE ETHICAL APPROVAL TO IMAGE CONGENITALLY MALFORMED** hearts from the Alder Hey archive, Liverpool, United Kingdom. Consented samples that were archived in the 1970s were scanned by Iodine-enhanced micro-computed tomography (CT) (1), producing 3-dimensional (3D) datasets with isometric voxels of 27 to 38  $\mu\text{m}$ .

The morphology of these important samples is preserved permanently. Digital micro-CT images do not degrade. They can be viewed in any sectional plane or 3D orientation and contain information that allows us to segment and visualize the cardiac conduction system (Figures 1 to 3 and 6) (Online Videos 1, 2, 3, 4, and 5) and display the alignment of cardiomyocytes (Figure 4). This represents a stepwise change for investigation of archived samples. Data can be distributed as digital files or 3D prints (Figure 5) and can be viewed with commonly available software. Thus, anatomists, surgeons, cardiologists, and educators benefit from this new information.

The samples were free of residing blood, and were probably perfused before preservation. They were immersed in 3.75% iodine/potassium iodide in phosphate buffered formal saline for 2 weeks, refreshing solutions at 1 week (1).

**ACKNOWLEDGMENTS** The authors thank the curators of the Alder Hey archive. The 3D prints were produced in collaboration with 3D LifePrints.

---

From the <sup>a</sup>Comparative Medicine Lab, Aarhus University, Aarhus, Denmark; <sup>b</sup>School of Sport and Exercise Science, Liverpool John Moores University, Liverpool, United Kingdom; <sup>c</sup>Alder Hey Children's Hospital, Liverpool, United Kingdom; <sup>d</sup>Auckland Bioengineering Institute, The University of Auckland, Auckland, New Zealand; and the <sup>e</sup>Newcastle University, Newcastle Upon Tyne, United Kingdom. This project has received funding from the European Union's Horizon 2020 research and innovation programme under the Marie Skłodowska-Curie grant agreement No 707663. Dr. Stephenson is a Marie Skłodowska-Curie Fellow of the European Union. All other authors have reported that they have no relationships relevant to the contents of this paper to disclose.

Manuscript received March 6, 2018; revised manuscript received April 19, 2018, accepted May 24, 2018.

**FIGURE 1** Sample From a 5-Day-Old Neonate Scanned in Nikon XTEK Custom Bay Micro-CT System

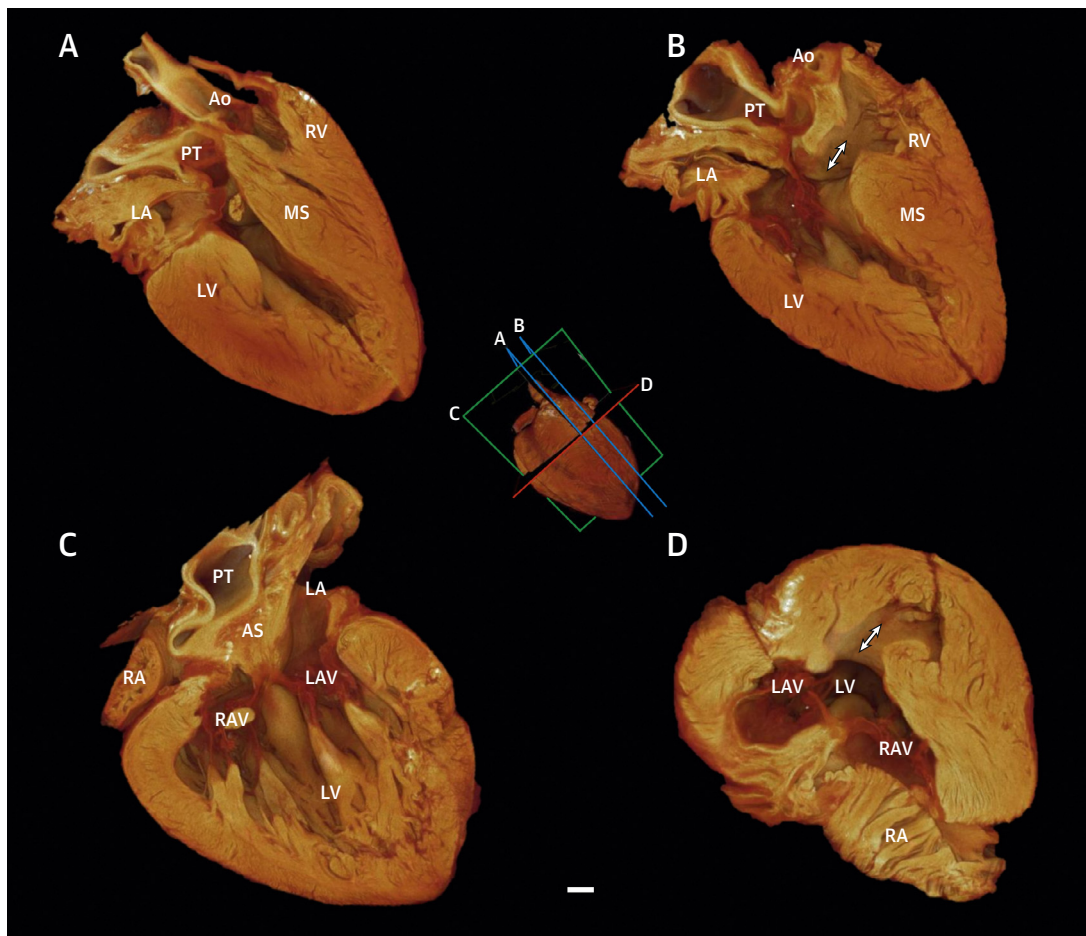

Sample scanned in Nikon XTEK Custom Bay micro-CT system, MXIF (University of Manchester). Scan conditions were previously described (1). Differential iodine absorption discriminates fat, working myocardium, and conducting and fibrous tissues with decreasing levels of attenuation. Before scanning, the sample was saline rinsed, contained in plastic wrap, then after scanning was returned to formaldehyde to remove iodine. Datasets examined using Amira 5.3.3 (Thermo Fisher, Waltham, Massachusetts), and objective segmentation (1). The sample shows usual atrial arrangement, double inlet atrioventricular connection to a dominant left ventricle (LV), and discordant ventriculoarterial connections. The anteriorly-positioned hypoplastic right ventricle directly supplies the aorta. **(A to D)** Cross-sectional volume renderings with cutting planes shown in the **center panel**. **(A)** Aorta (Ao) from right ventricle (RV); **(B)** pulmonary trunk (PT) from LV and VSD (**double arrow**); **(C)** dual inlets to LV; **(D)** short-axis view of VSD (**double arrow**) and common atrioventricular communication. ~27  $\mu\text{m}$  isometric spatial resolution. Scale bar 3 mm. LA = left atrium; LAV = left atrial valve; MS = muscular septum; RA = right atrium; RAV = right atrial valve; VSD = ventricular septal defect.

**FIGURE 2** Virtual Histology From Micro-CT of Heart With Double Inlet Left Ventricle

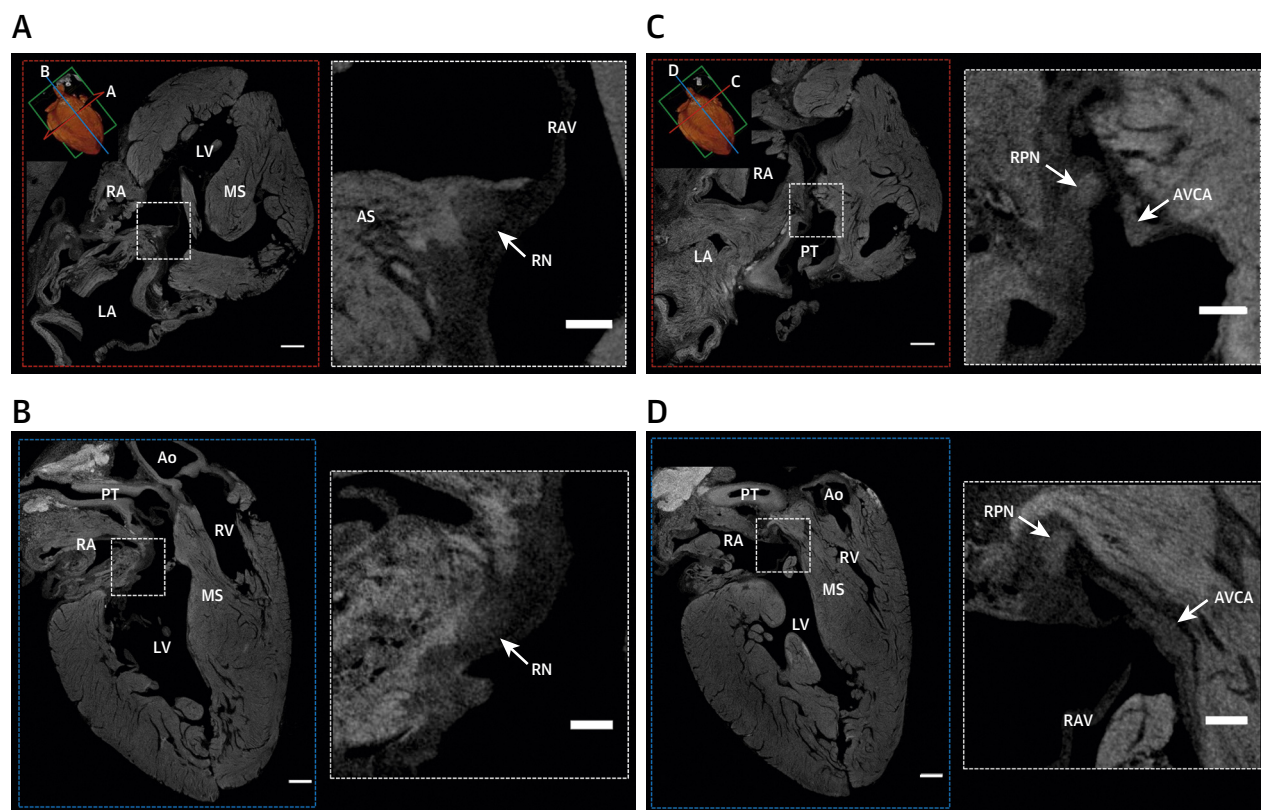

Virtual histology from micro-CT of heart with double inlet left ventricle as in [Figure 1](#). Short-axis (**A and C**) and 4-chamber (**B and D**) views showing specialized tissue of the regular atrioventricular node (RN) (**A and B**), and the retropulmonary node (RPN) and atrioventricular conduction axis (AVCA) (**C and D**). We previously validated the use of micro-CT to identify the CCS with subsequent histological confirmation (Stephenson *et al.* [\[1\]](#) and papers therein). The micro-CT technique has many advantages, especially when destructive sectioning is not possible. Analogous samples from this archive were used in 1974 ([2](#)) to study the AVCA in double-inlet LV. Two blocks from each heart, one containing the interatrial septum and another the ventricular septum and ventricular septal defect, were required for histological analysis taking many days. By contrast, we identified the CCS in relation to the intact cardiac anatomy in minutes following approximately 50-min scan. Scale bars 3 and 1 mm. Abbreviations as in [Figure 1](#).

**FIGURE 3** Volume Renderings Showing the 3D Disposition of the CCS in Double-Inlet LV With Discordant Ventricular Arterial Connections



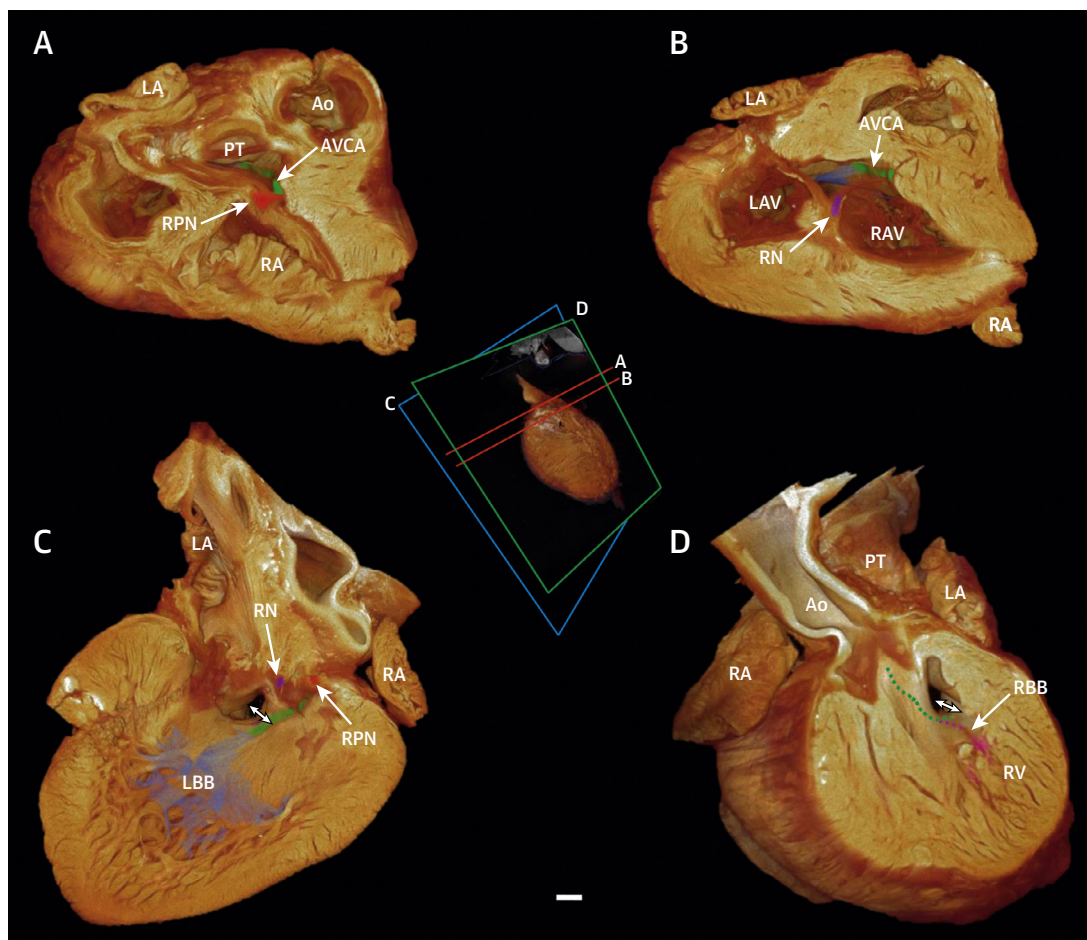

We made virtual sections and “marked” regions of interest in 2-dimensional micro-CT slices and tracked their 3-dimensional course using segmentation techniques as previously described (1). (A) Short axis, retropulmonary node (red), AVCA (green); (B) short axis, regular node (purple); (C) LV long-axis view, left bundle branch (LBB) (blue); (D) RV long-axis view, right bundle branch (RBB) (pink). Dotted line shows position of AVCA behind incomplete septum. Cutting planes shown in center panel. Scale bar 3 mm. See [Online Videos 1, 2, 3, 4, and 5](#). Abbreviations as in [Figures 1 and 2](#).



**FIGURE 4** Volume-Rendered Cross Sections at Basal and Equatorial Levels With Corresponding Myocyte Orientation Maps

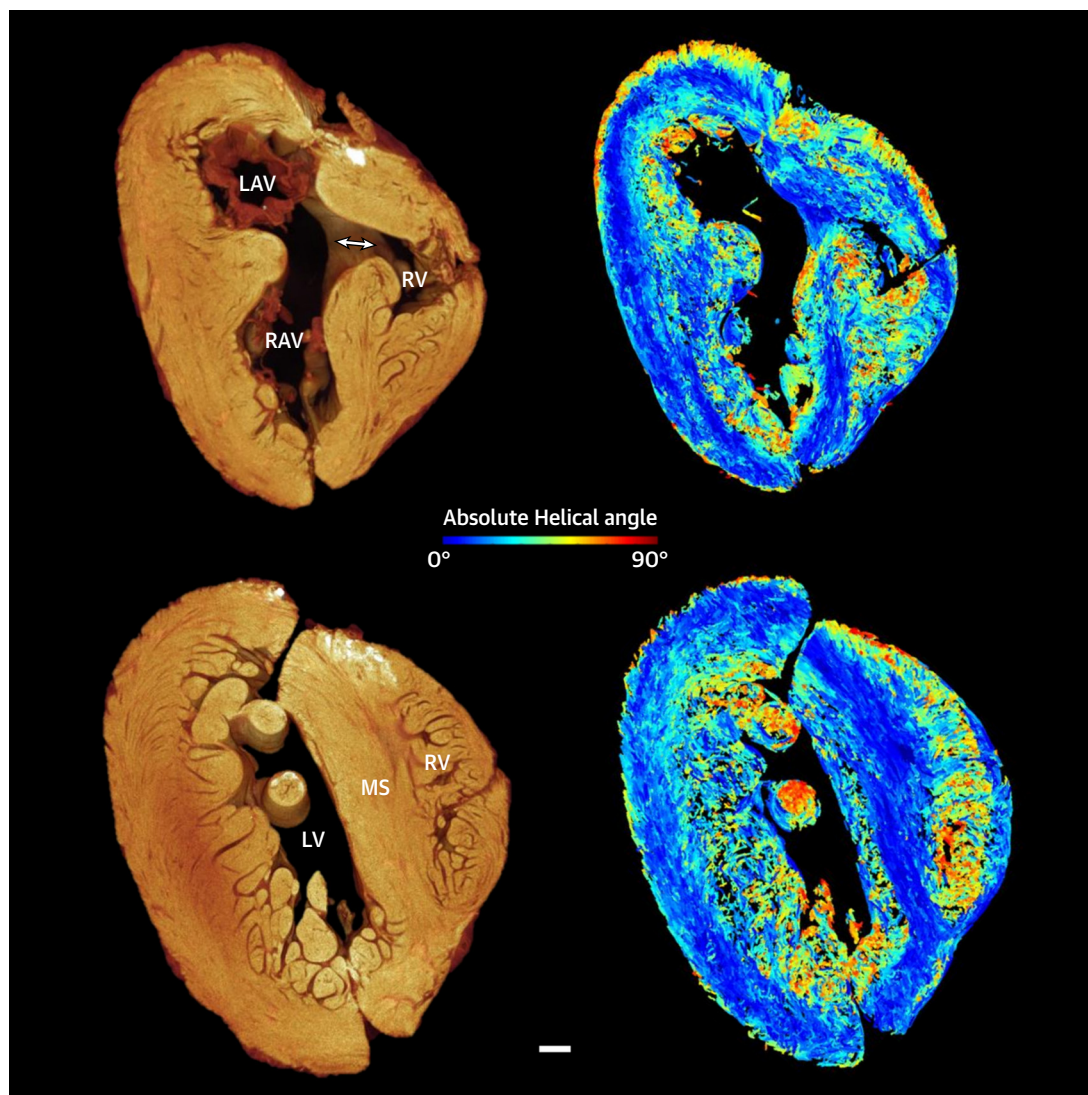

Volume rendered cross sections at basal (**top**) and equatorial (**bottom**) levels with corresponding myocyte orientation maps color coded according to the absolute helical angle. Zero degrees (**blue**) represents myocyte chains running in the plane of section (circumferential orientation) and 90° (**red**) represents myocytes running approximately in the long axis of the ventricles. **Double arrow** indicates ventricular septal defect. As seen in the normal adult human heart ([1](#)), the color maps confirm the "helical" organization within the walls of the LV, septum, and also the hypoplastic and incomplete RV. Scale bar 3 mm. Abbreviations as in [Figure 1](#).

**FIGURE 5** High-Resolution 3D Prints Derived From Micro-CT Data



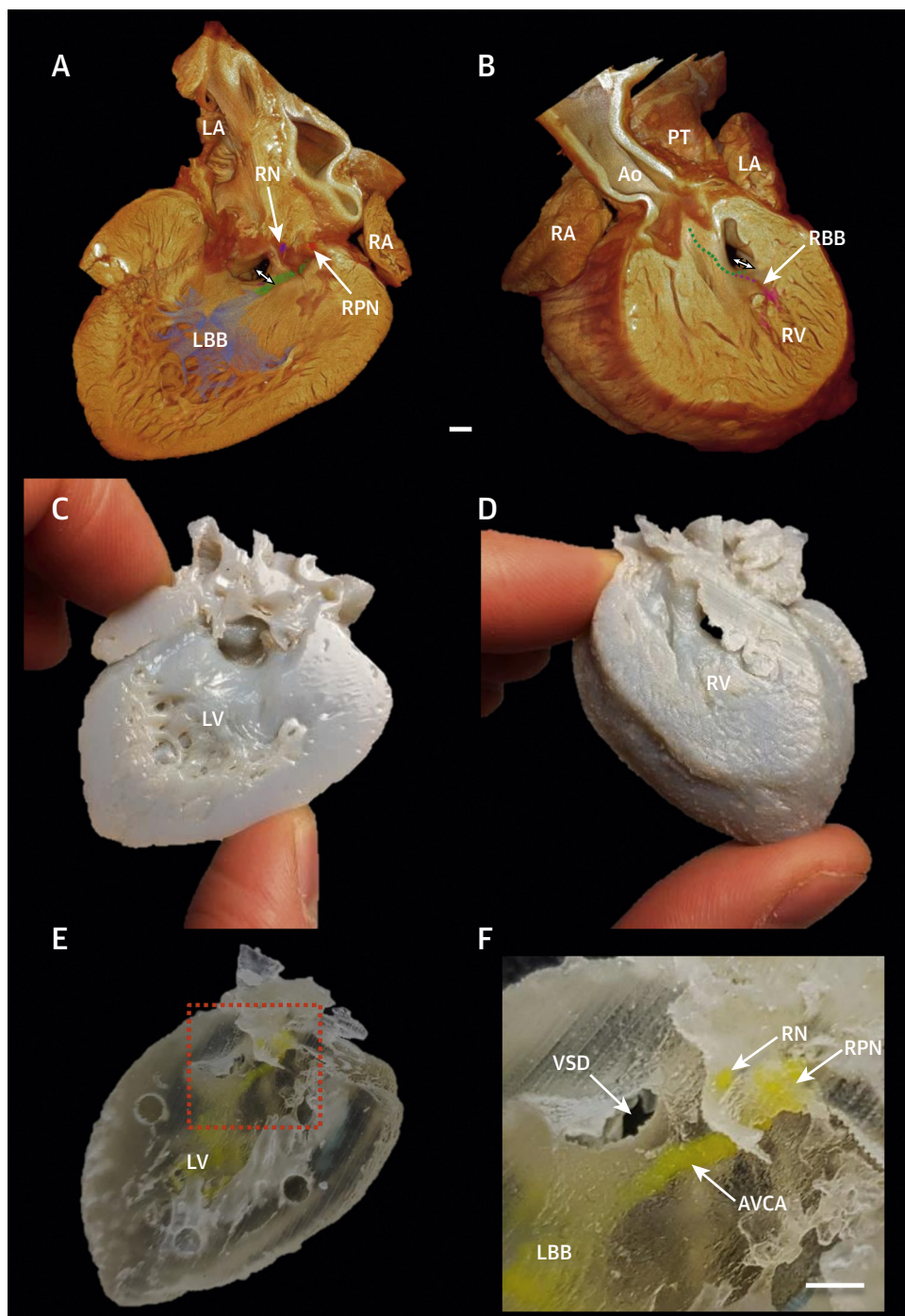

Sectioned volume renderings of double-inlet LV as presented in [Figure 3](#); LV (**A**) and RV (**B**) long-axis views showing the 3-dimensional (3D) disposition of the cardiac conduction system. (**C and D**) Corresponding life-sized semiflexible single-color 3D print. (**E and F**) A corresponding 3D print with transparent and flexible working myocardium and solid colored (**yellow**) material incorporated into the print to depict the CCS according to the segmentation of the micro-CT data. (**F**) Illustrates the resolution and fidelity of such a printing process to locate in 3-dimensions the components of the conduction system. The print presented in (**E**) can be cut and sutured. Such printed models can facilitate surgical planning and training, patient consultations, and medical education. Scale bar 3 mm. Abbreviations as in [Figures 1 and 3](#).

**FIGURE 6** Sample From a Second Case, a 5-Month-Old Male Patient With Atrioventricular Septal Defect

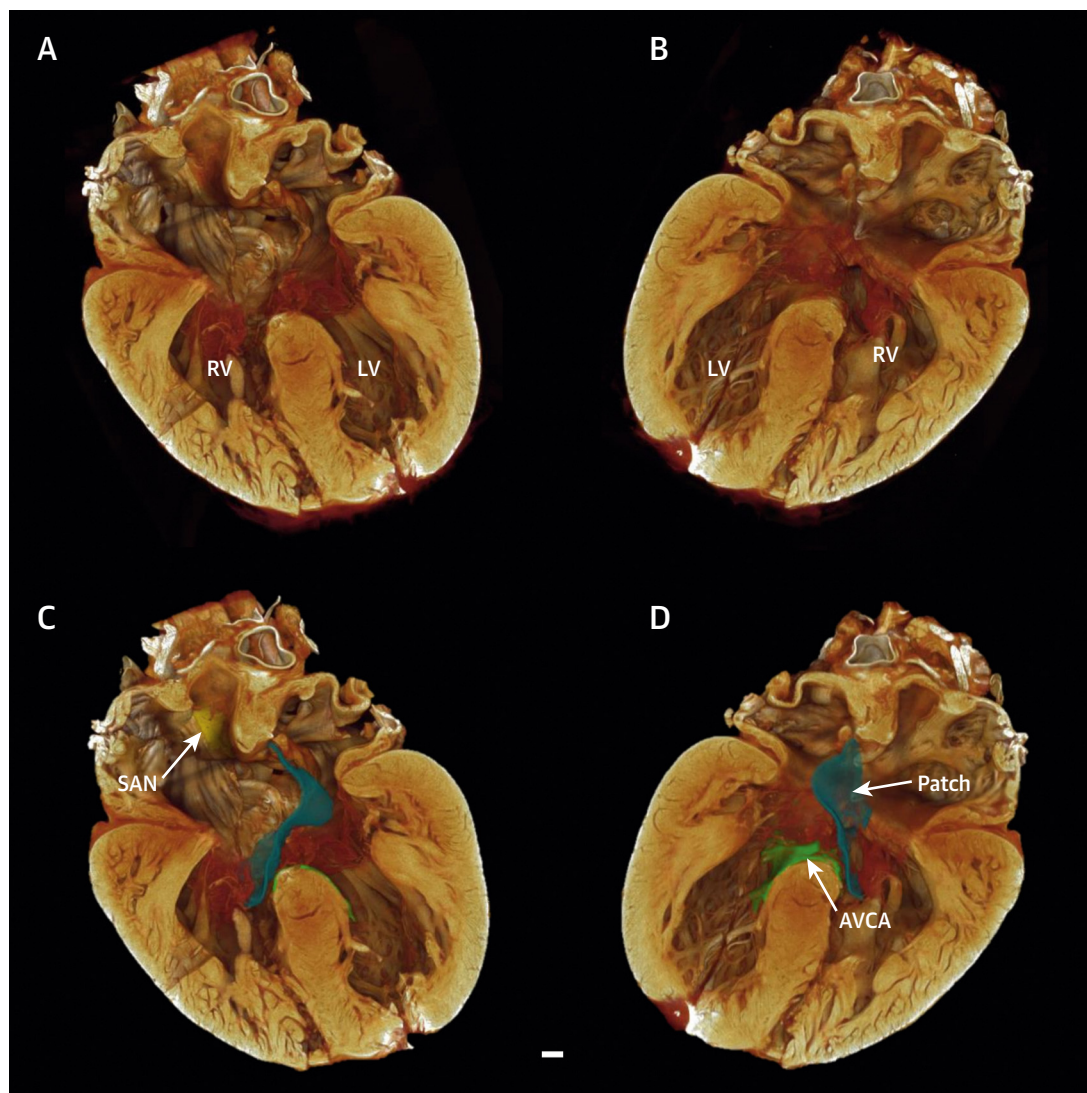

Sample processed and scanned as in [Figure 1](#) and as described in detail previously ([1](#)). Sectioned volume renderings in 4-chamber view, viewed from anterior (**A**) and posterior (**B**) aspects. (**C and D**) Corresponding volume renderings showing the sinus node in **yellow** (**C**), and the atrioventricular conduction axis in **green** (**C and D**). In this case, some remaining surgical repair material was in place. An unfinished septal patch was segmented and is highlighted in **blue**. Imaged at a whole heart isometric spatial resolution of  $\sim 38 \mu\text{m}$ . Local tomography was performed on all samples giving isometric spatial resolutions of  $\sim 15$  to  $24 \mu\text{m}$ ; these data are not presented here, but imply that imaging of smaller fields of view may be imaged nondestructively at near-cellular resolution. Scale bar 3 mm.

**ADDRESS FOR CORRESPONDENCE:** Prof. Jonathan C. Jarvis, School of Sport and Exercise Science, Liverpool John Moores University, Liverpool L33AF, United Kingdom. E-mail: [J.C.Jarvis@ljmu.ac.uk](mailto:J.C.Jarvis@ljmu.ac.uk).

## REFERENCES

- Stephenson RS, Atkinson A, Kottas P, et al. High resolution 3-dimensional imaging of the human cardiac conduction system from microanatomy to mathematical modeling. *Sci Rep* 2017;7:7188.
- Anderson RH, Arnold R, Thapar MK, Jones RS, Hamilton DI. Cardiac specialized tissue in hearts with an apparently single ventricular chamber (double inlet left ventricle). *Am J Cardiol* 1974;33:95–106.

**APPENDIX** For supplemental videos, please see the online version of this paper.